Human Anatomy Word Search

Puzzle 10

ANTERIOR
ENDOCRANIAL
FINGER
MOUTH
ORGAN
PERICARDIAL
RIGHT
UMBILICAL

CERVICAL
FEMORAL
LABIAL
ORBIT
PELVIC
PLANTAR
TRANSVERSE
VISCERAL

Human Anatomy Word Search

Puzzle-Solution 10



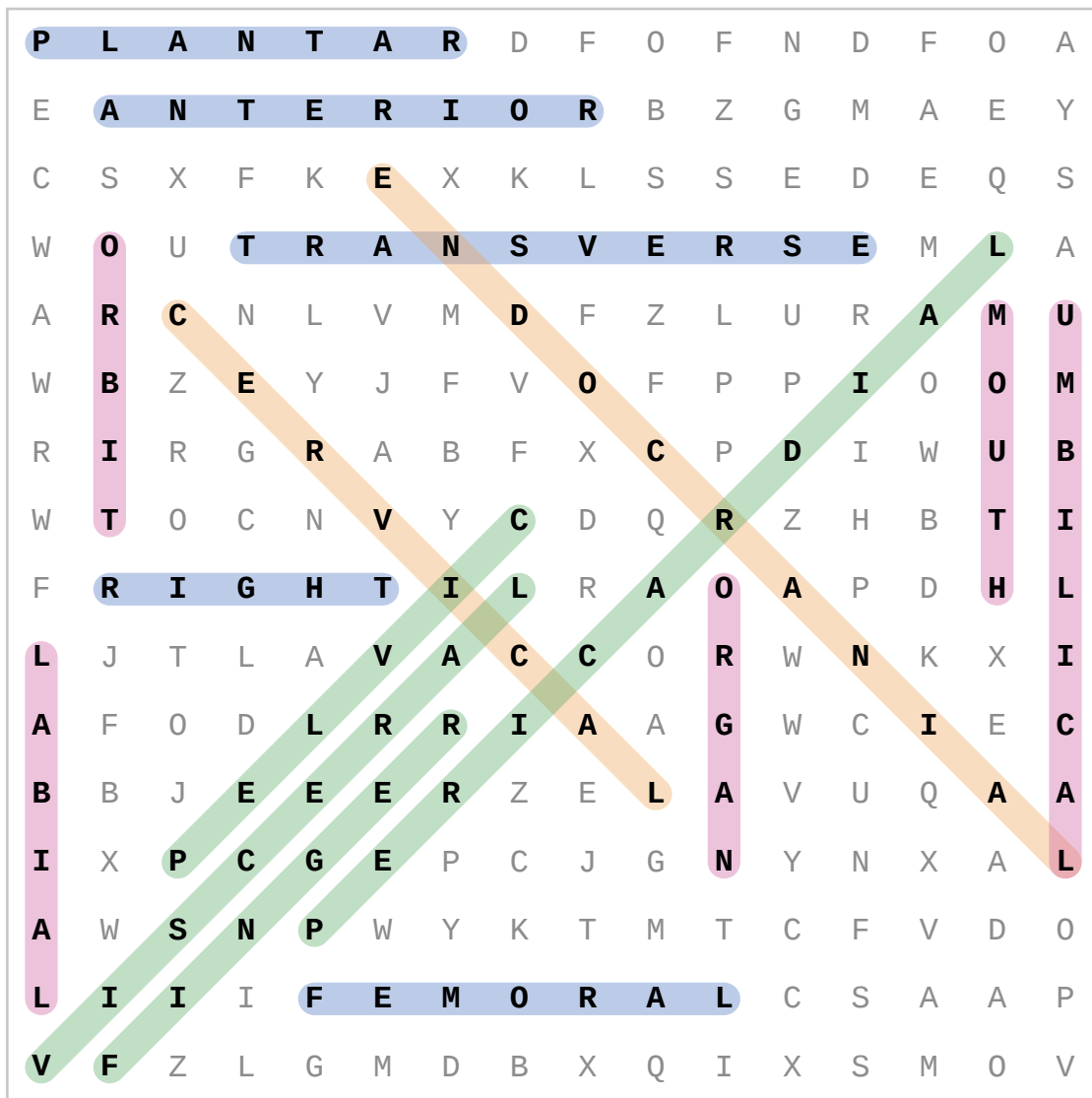

ANTERIOR
ENDOCRANIAL
FINGER
MOUTH
ORGAN
PERICARDIAL
RIGHT
UMBILICAL

CERVICAL
FEMORAL
LABIAL
ORBIT
PELVIC
PLANTAR
TRANSVERSE
VISCERAL