Human Anatomy Word Search

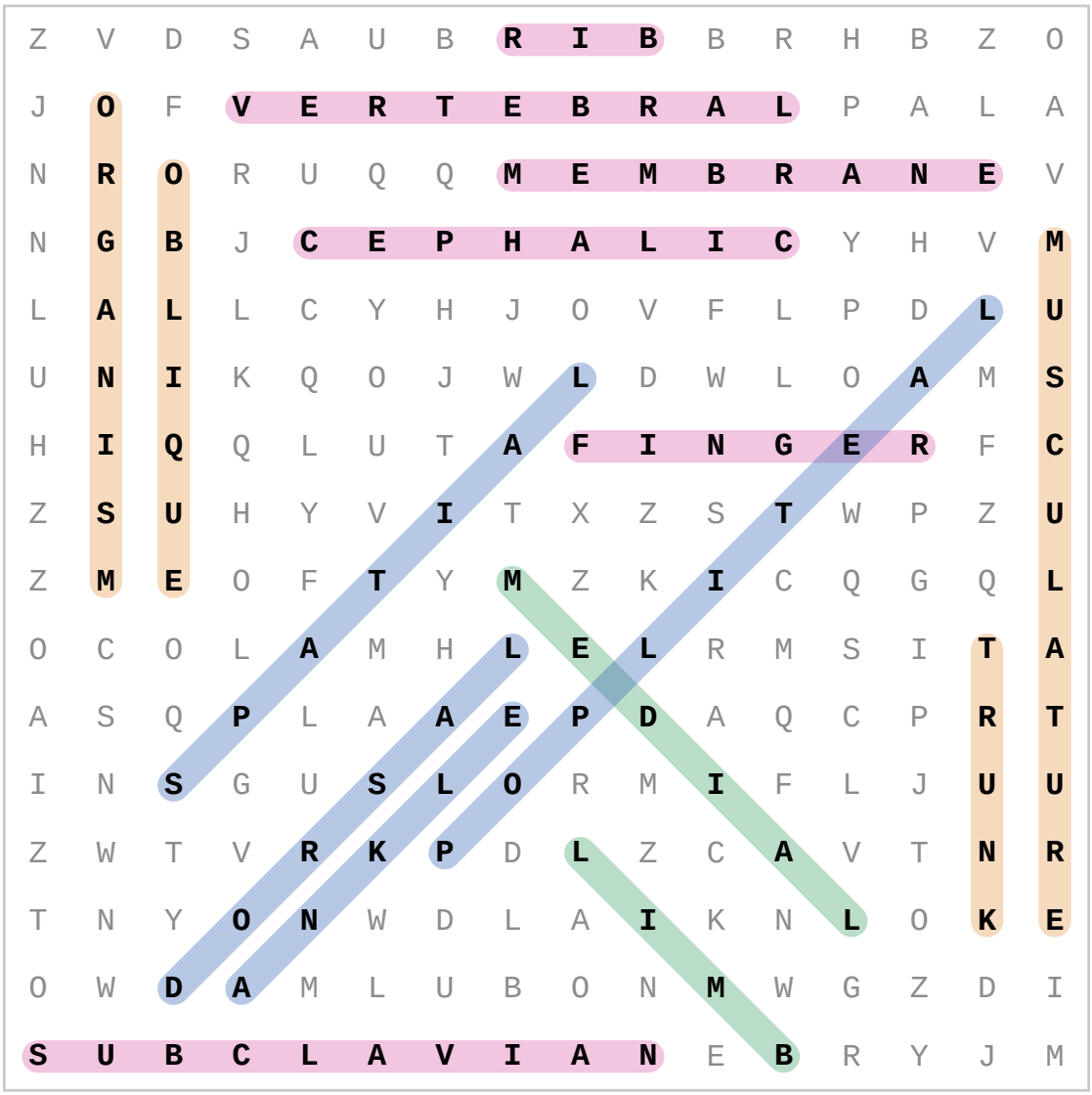
Puzzle 103

Z V D S A U B R I B B R H B Z O
J O F V E R T E B R A L P A L A
N R O R U Q Q M E M B R A N E V
N G B J C E P H A L I C Y H V M
L A L L C Y H J O V F L P D L U
U N I K Q O J W L D W L O A M S
H I Q Q L U T A F I N G E R F C
Z S U H Y V I T X Z S T W P Z U
Z M E O F T Y M Z K I C Q G Q L
O C O L A M H L E L R M S I T A
A S Q P L A A E P D A Q C P R T
I N S G U S L O R M I F L J U U
Z W T V R K P D L Z C A V T N R
T N Y O N W D L A I K N L O K E
O W D A M L U B O N M W G Z D I
S U B C L A V I A N E B R Y J M

ANKLE
CEPHALIC
DORSAL
FINGER
LIMB
MEDIAL
MEMBRANE
MUSCULATURE
OBLIQUE
ORGANISM
POPLITEAL
RIB
SPATIAL
SUBCLAVIAN
TRUNK
VERTEBRAL

Human Anatomy Word Search

Puzzle-Solution 103



ANKLE
CEPHALIC
DORSAL
FINGER
LIMB
MEDIAL
MEMBRANE
MUSCULATURE
OBLIQUE
ORGANISM
POPLITEAL
RIB
SPATIAL
SUBCLAVIAN
TRUNK
VERTEBRAL