Human Anatomy Word Search

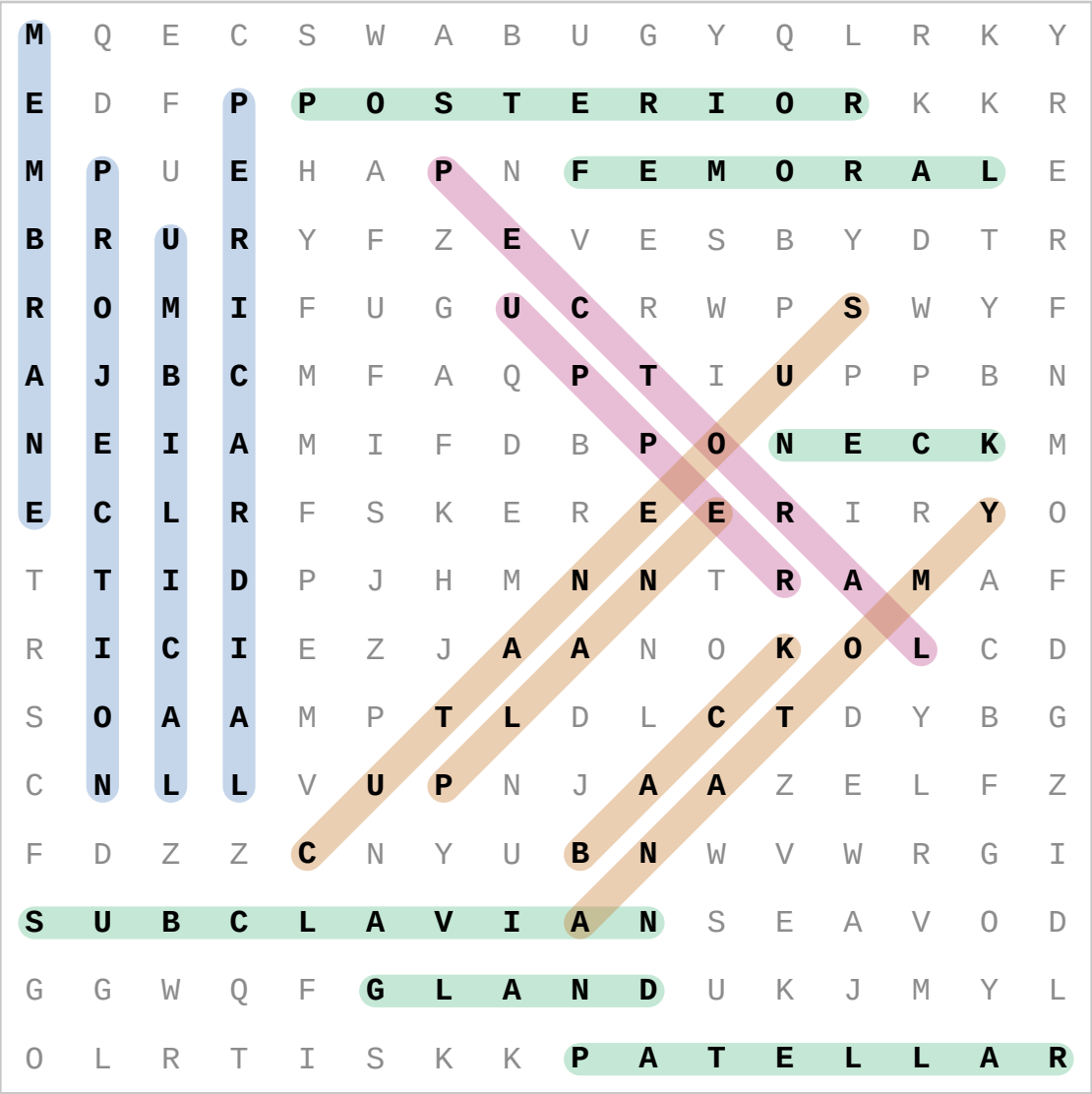
Puzzle 105

M Q E C S W A B U G Y Q L R K Y
E D F P P O S T E R I O R K K R
M P U E H A P N F E M O R A L E
B R U R Y F Z E V E S B Y D T R
R O M I F U G U C R W P S W Y F
A J B C M F A Q P T I U P P B N
N E I A M I F D B P O N E C K M
E C L R F S K E R E E R I R Y O
T T I D P J H M N N T R A M A F
R I C I E Z J A A N O K O L C D
S O A A M P T L D L C T D Y B G
C N L L V U P N J A A Z E L F Z
F D Z Z C N Y U B N W V W R G I
S U B C L A V I A N S E A V O D
G G W Q F G L A N D U K J M Y L
O L R T I S K K P A T E L L A R

ANATOMY
BACK
CUTANEOUS
FEMORAL
GLAND
MEMBRANE
NECK
PATELLAR
PECTORAL
PERICARDIAL
PLANE
POSTERIOR
PROJECTION
SUBCLAVIAN
UMBILICAL
UPPER

Human Anatomy Word Search

Puzzle-Solution 105



ANATOMY
BACK
CUTANEOUS
FEMORAL
GLAND
MEMBRANE
NECK
PATELLAR
PECTORAL
PERICARDIAL
PLANE
POSTERIOR
PROJECTION
SUBCLAVIAN
UMBILICAL
UPPER