Human Anatomy Word Search

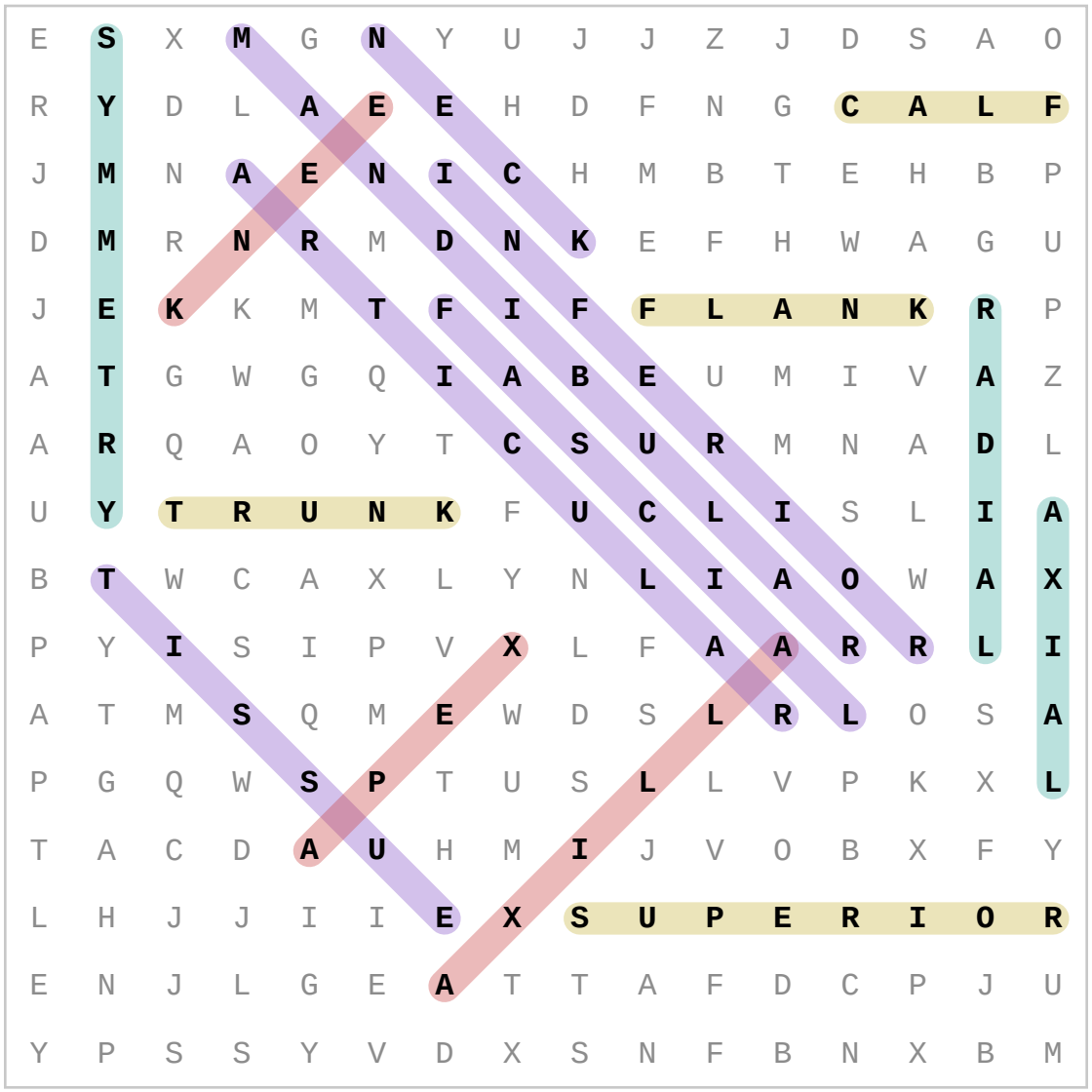
Puzzle 108

E S X M G N Y U J J Z J D S A O
R Y D L A E E H D F N G C A L F
J M N A E N I C H M B T E H B P
D M R N R M D N K E F H W A G U
J E K K M T F I F F L A N K R P
A T G W G Q I A B E U M I V A Z
A R Q A O Y T C S U R M N A D L
U Y T R U N K F U C L I S L I A
B T W C A X L Y N L I A O W A X
P Y I S I P V X L F A A R R L I
A T M S Q M E W D S L R L O S A
P G Q W S P T U S L L V P K X L
T A C D A U H M I J V O B X F Y
L H J J I I E X S U P E R I O R
E N J L G E A T T A F D C P J U
Y P S S Y V D X S N F B N X B M

APEX
AXIAL
CALF
FLANK
KNEE
NECK
SUPERIOR
TISSUE
ARTICULAR
AXILLA
FASCIAL
INFERIOR
MANDIBULAR
RADIAL
SYMMETRY
TRUNK

Human Anatomy Word Search

Puzzle-Solution 108



APEX
AXIAL
CALF
FLANK
KNEE
NECK
SUPERIOR
TISSUE
ARTICULAR
AXILLA
FASCIAL
INFERIOR
MANDIBULAR
RADIAL
SYMMETRY
TRUNK