Human Anatomy Word Search

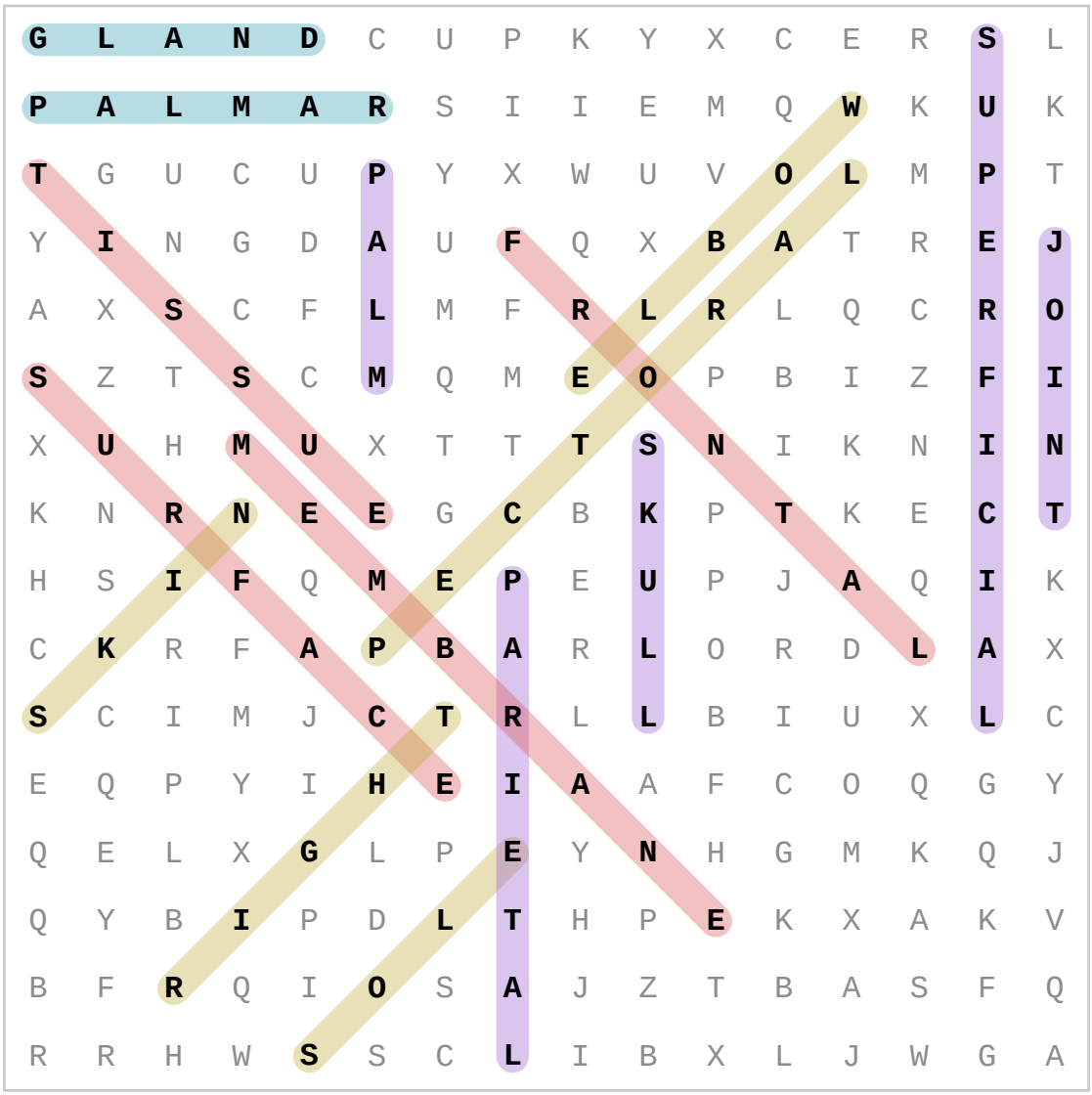
Puzzle 109

G L A N D C U P K Y X C E R S L
P A L M A R S I I E M Q W K U K
T G U C U P Y X W U V O L M P T
Y I N G D A U F Q X B A T R E J
A X S C F L M F R L R L Q C R O
S Z T S C M Q M E O P B I Z F I
X U H M U X T T T S N I K N I N
K N R N E E G C B K P T K E C T
H S I F Q M E P E U P J A Q I K
C K R F A P B A R L O R D L A X
S C I M J C T R L L B I U X L C
E Q P Y I H E I A A F C O Q G Y
Q E L X G L P E Y N H G M K Q J
Q Y B I P D L T H P E K X A K V
B F R Q I O S A J Z T B A S F Q
R R H W S S C L I B X L J W G A

ELBOW
FRONTAL
GLAND
JOINT
MEMBRANE
PALM
PALMAR
PARIETAL
PECTORAL
RIGHT
SKIN
SKULL
SOLE
SUPERFICIAL
SURFACE
TISSUE

Human Anatomy Word Search

Puzzle-Solution 109



ELBOW
GLAND
MEMBRANE
PALMAR
PECTORAL
SKIN
SOLE
SURFACE
FRONTAL
JOINT
PALM
PARIETAL
RIGHT
SKULL
SUPERFICIAL
TISSUE