Human Anatomy Word Search

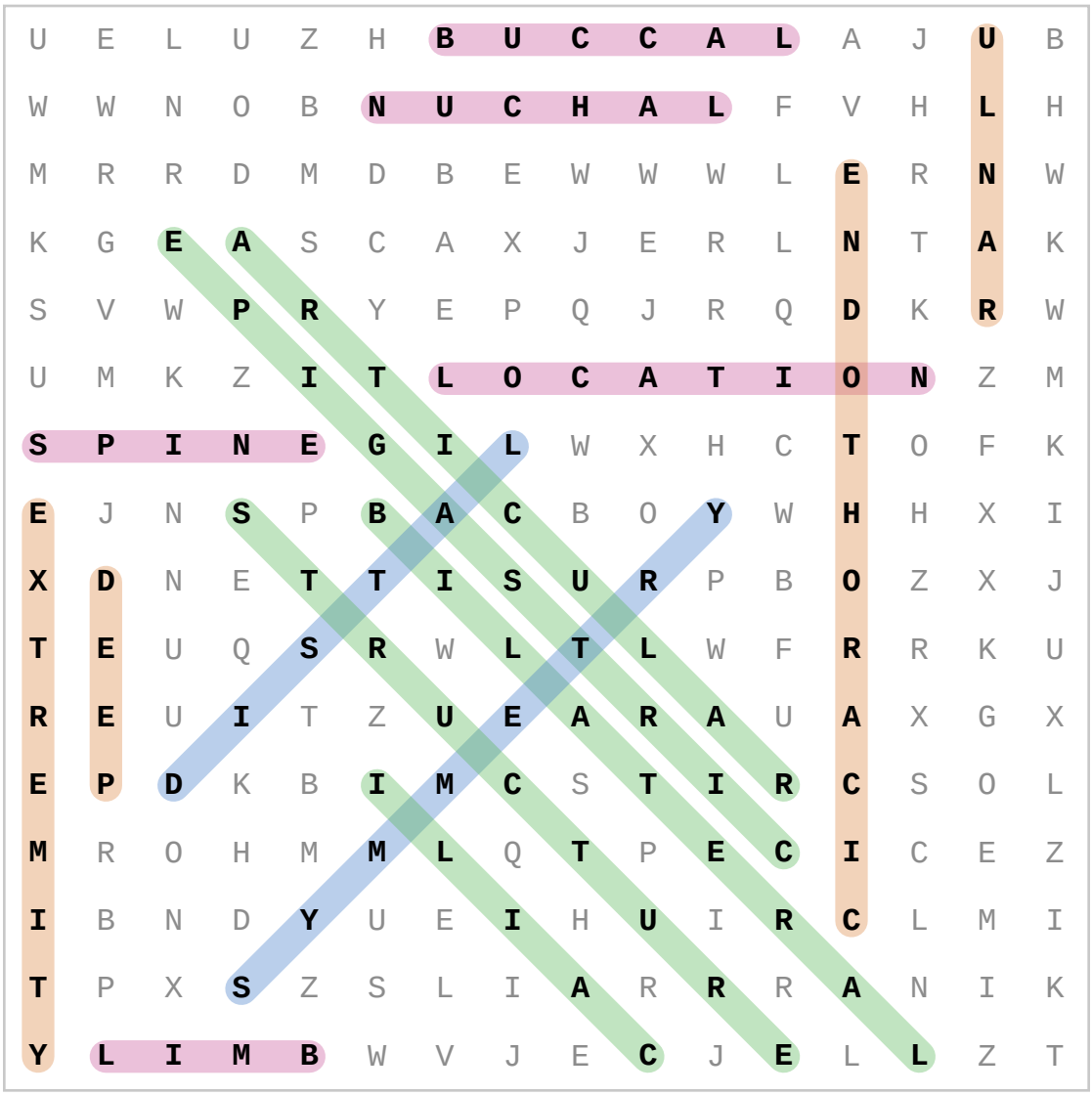
Puzzle 114

U E L U Z H B U C C A L A J U B
W W N O B N U C H A L F V H L H
M R R D M D B E W W W L E R N W
K G E A S C A X J E R L N T A K
S V W P R Y E P Q J R Q D K R W
U M K Z I T L O C A T I O N Z M
S P I N E G I L W X H C T O F K
E J N S P B A C B O Y W H H X I
X D N E T T I S U R P B O Z X J
T E U Q S R W L T L W F R R K U
R E U I T Z U E A R A U A X G X
E P D K B I M C S T I R C S O L
M R O H M M L Q T P E C I C E Z
I B N D Y U E I H U I R C L M I
T P X S Z S L I A R R R A N I K
Y L I M B W V J E C J E L L Z T

ARTICULAR
BILATERAL
BUCCAL
DEEP
DISTAL
ENDOTHORACIC
EPIGASTRIC
EXTREMITY
ILIAC
LIMB
LOCATION
NUCHAL
SPINE
STRUCTURE
SYMMETRY
ULNAR

Human Anatomy Word Search

Puzzle-Solution 114



ARTICULAR
BILATERAL
BUCCAL
DEEP
DISTAL
ENDOTHORACIC
EPIGASTRIC
EXTREMITY
ILIAC
LIMB
LOCATION
NUCHAL
SPINE
STRUCTURE
SYMMETRY
ULNAR