Human Anatomy Word Search

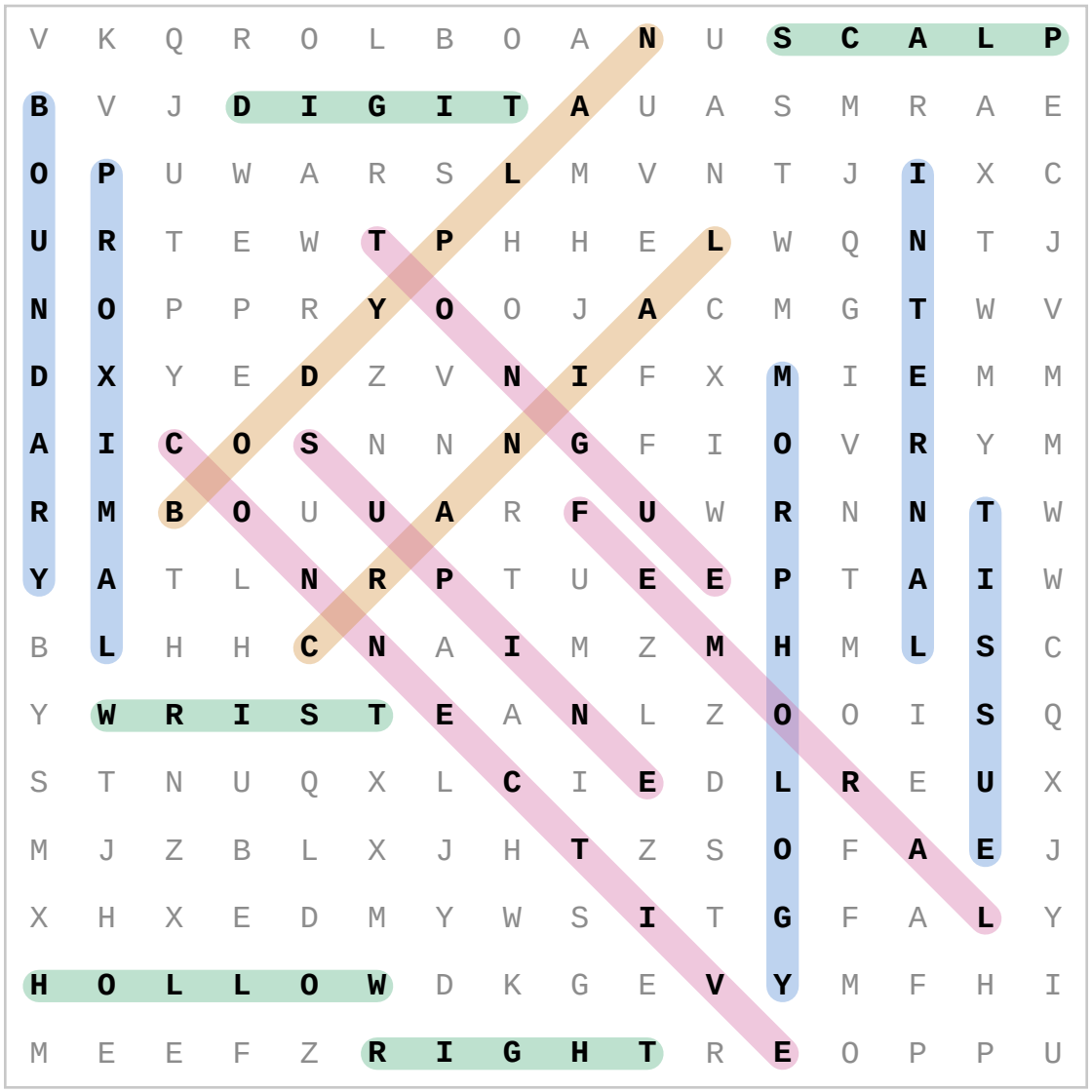
Puzzle 116

V K Q R O L B O A N U S C A L P
B V J D I G I T A U A S M R A E
O P U W A R S L M V N T J I X C
U R T E W T P H H E L W Q N T J
N O P P R Y O O J A C M G T W V
D X Y E D Z V N I F X M I E M M
A I C O S N N N G F I O V R Y M
R M B O U U A R F U W R N N T W
Y A T L N R P T U E E P T A I W
B L H H C N A I M Z M H M L S C
Y W R I S T E A N L Z O O I S Q
S T N U Q X L C I E D L R E U X
M J Z B L X J H T Z S O F A E J
X H X E D M Y W S I T G F A L Y
H O L L O W D K G E V Y M F H I
M E E F Z R I G H T R E O P P U

BODYPLAN
BOUNDARY
CONNECTIVE
CRANIAL
DIGIT
FEMORAL
HOLLOW
INTERNAL
MORPHOLOGY
PROXIMAL
RIGHT
SCALP
SUPINE
TISSUE
TONGUE
WRIST

Human Anatomy Word Search

Puzzle-Solution 116



BODYPLAN
BOUNDARY
CONNECTIVE
CRANIAL
DIGIT
FEMORAL
HOLLOW
INTERNAL
MORPHOLOGY
PROXIMAL
RIGHT
SCALP
SUPINE
TISSUE
TONGUE
WRIST