# Human Anatomy Word Search

## Puzzle 12

ALIGNMENT  
AXILLARY  
ELBOW  
FOREARM  
MEDIAL  
OBLIQUE  
SHIN  
SPATIAL

ANATOMICAL  
BODYCAVITY  
FOOT  
LEG  
MEMBRANE  
SCAPULAR  
SKIN  
TRANSVERSE

# Human Anatomy Word Search

## Puzzle-Solution 12



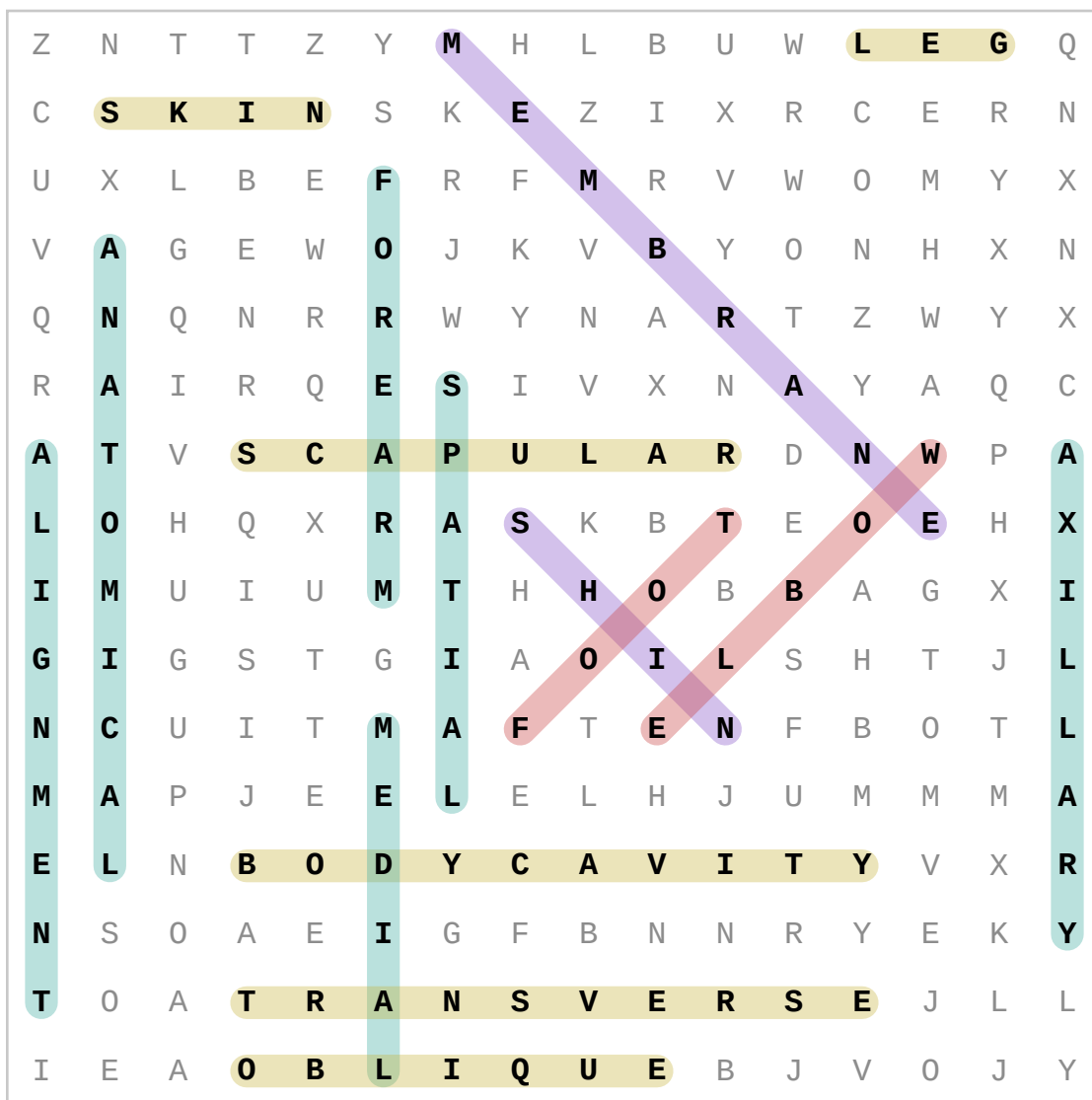

ALIGNMENT  
AXILLARY  
ELBOW  
FOREARM  
MEDIAL  
OBLIQUE  
SHIN  
SPATIAL

ANATOMICAL  
BODYCAVITY  
FOOT  
LEG  
MEMBRANE  
SCAPULAR  
SKIN  
TRANSVERSE