Human Anatomy Word Search

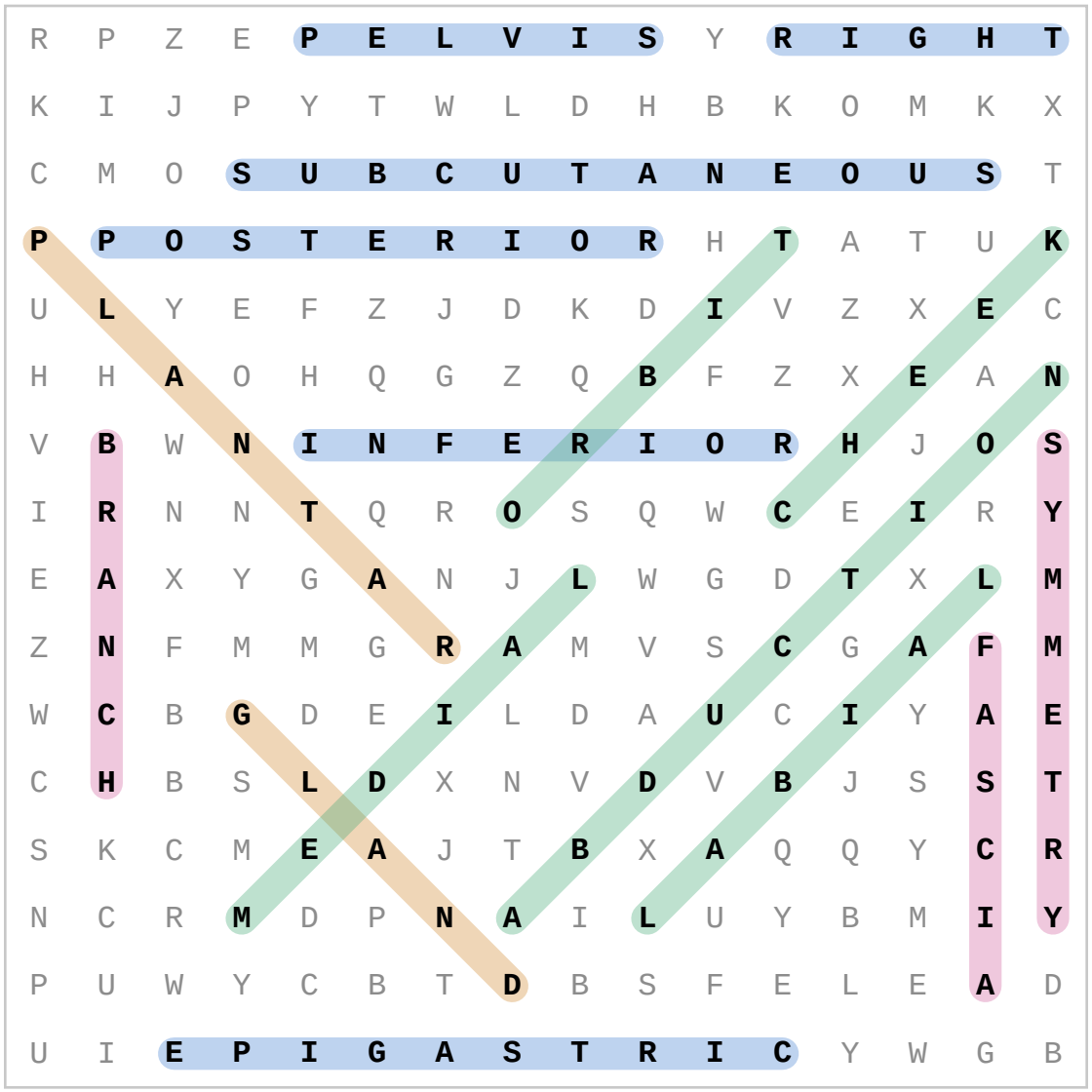
Puzzle 128

R P Z E P E L V I S Y R I G H T
K I J P Y T W L D H B K O M K X
C M O S U B C U T A N E O U S T
P P O S T E R I O R H T A T U K
U L Y E F Z J D K D I V Z X E C
H H A O H Q G Z Q B F Z X E A N
V B W N I N F E R I O R H J O S
I R N N T Q R O S Q W C E I R Y
E A X Y G A N J L W G D T X L M
Z N F M M G R A M V S C G A F M
W C B G D E I L D A U C I Y A E
C H B S L D X N V D V B J S S T
S K C M E A J T B X A Q Q Y C R
N C R M D P N A I L U Y B M I Y
P U W Y C B T D B S F E L E A D
U I E P I G A S T R I C Y W G B

ABDUCTION
BRANCH
CHEEK
EPIGASTRIC
FASCIA
GLAND
INFERIOR
LABIAL
MEDIAL
ORBIT
PELVIS
PLANTAR
POSTERIOR
RIGHT
SUBCUTANEOUS
SYMMETRY

Human Anatomy Word Search

Puzzle-Solution 128



ABDUCTION
BRANCH
CHEEK
EPIGASTRIC
FASCIA
GLAND
INFERIOR
LABIAL
MEDIAL
ORBIT
PELVIS
PLANTAR
POSTERIOR
RIGHT
SUBCUTANEOUS
SYMMETRY