Human Anatomy Word Search

Puzzle 13



ABDOMINOPELVIC

CLAVICULAR

EXTERNAL

FOREARM

ILIAC

MANDIBULAR

ORGAN

SACRAL

APEX

DISTAL

FLANK

HEEL

LIMB

MORPHOLOGY

POSITION

STRUCTURE

Human Anatomy Word Search

Puzzle-Solution 13



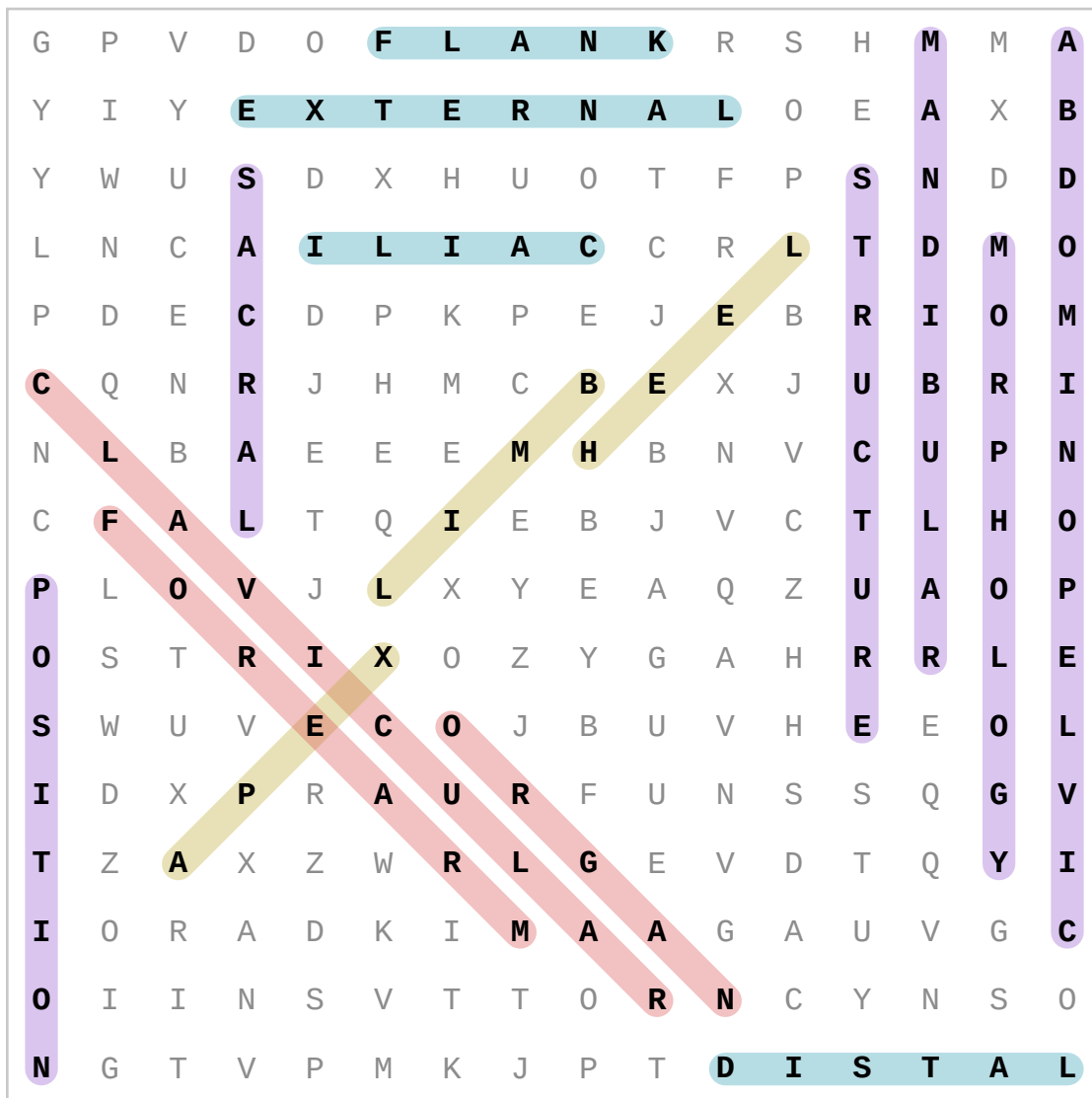

ABDOMINOPELVIC

CLAVICULAR

EXTERNAL

FOREARM

ILIAC

MANDIBULAR

ORGAN

SACRAL

APEX

DISTAL

FLANK

HEEL

LIMB

MORPHOLOGY

POSITION

STRUCTURE