Human Anatomy Word Search

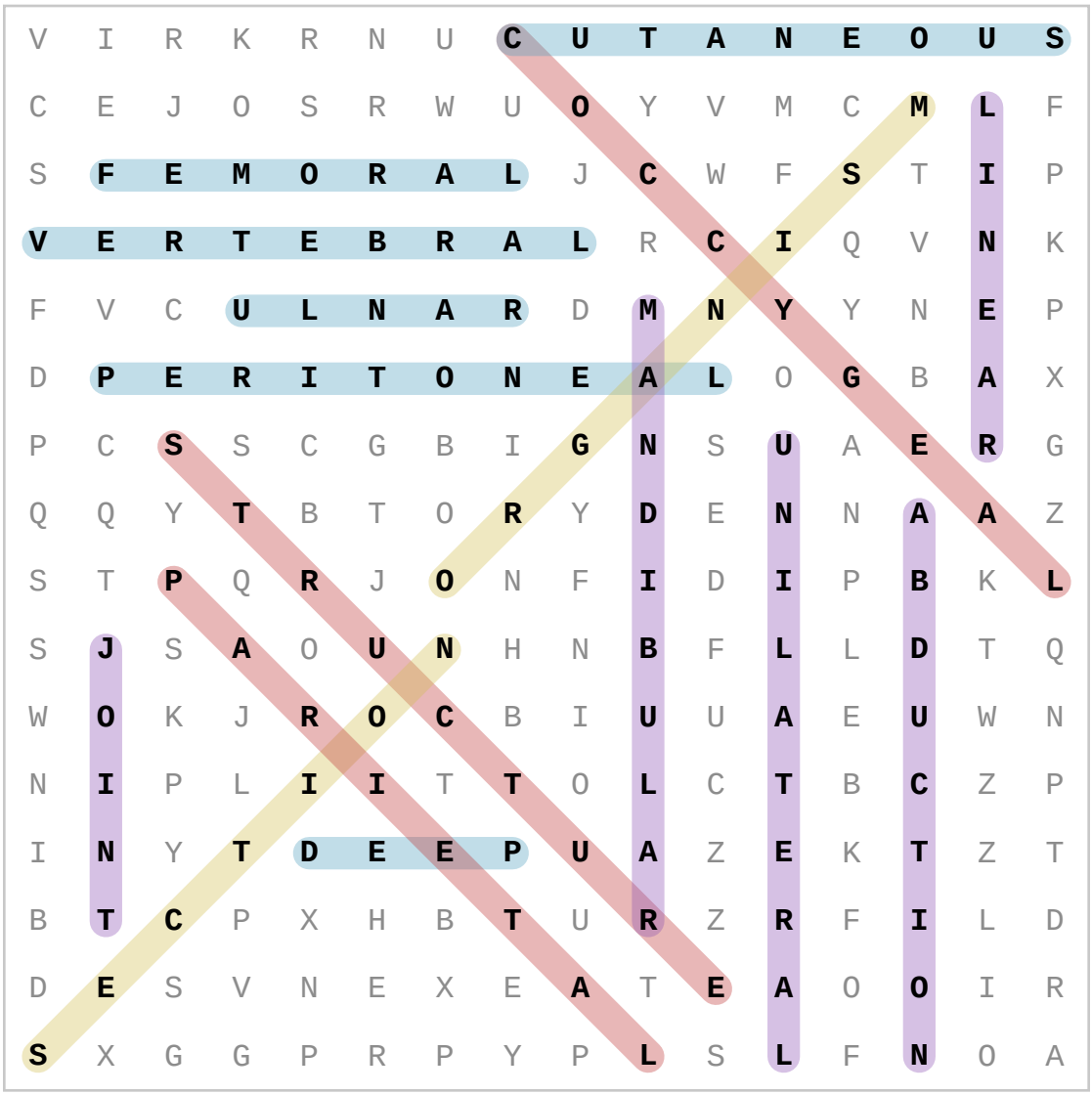
Puzzle 135

V I R K R N U C U T A N E O U S
C E J O S R W U O Y V M C M L F
S F E M O R A L J C W F S T I P
V E R T E B R A L R C I Q V N K
F V C U L N A R D M N Y Y N E P
D P E R I T O N E A L O G B A X
P C S S C G B I G N S U A E R G
Q Q Y T B T O R Y D E N N A A Z
S T P Q R J O N F I D I P B K L
S J S A O U N H N B F L L D T Q
W O K J R O C B I U U A E U W N
N I P L I I T T O L C T B C Z P
I N Y T D E E P U A Z E K T Z T
B T C P X H B T U R Z R F I L D
D E S V N E X E A T E A O O I R
S X G G P R P Y P L S L F N O A

ABDUCTION
CUTANEOUS
FEMORAL
LINEAR
ORGANISM
PERITONEAL
STRUCTURE
UNILATERAL
COCCYGEAL
DEEP
JOINT
MANDIBULAR
PARIETAL
SECTION
ULNAR
VERTEBRAL

Human Anatomy Word Search

Puzzle-Solution 135



ABDUCTION
CUTANEOUS
FEMORAL
LINEAR
ORGANISM
PERITONEAL
STRUCTURE
UNILATERAL

COCCYGEAL
DEEP
JOINT
MANDIBULAR
PARIETAL
SECTION
ULNAR
VERTEBRAL