Human Anatomy Word Search

Puzzle 136



ABDOMINOPELVIC

BACK

DIGIT

ENDOTHORACIC

INFERIOR

MESENTERY

PROXIMAL

SOLE

ANTERIOR

CUBITAL

ENDOCRANIAL

HEEL

INTERNAL

MUSCULATURE

SCALP

UMBILICAL

Human Anatomy Word Search

Puzzle-Solution 136



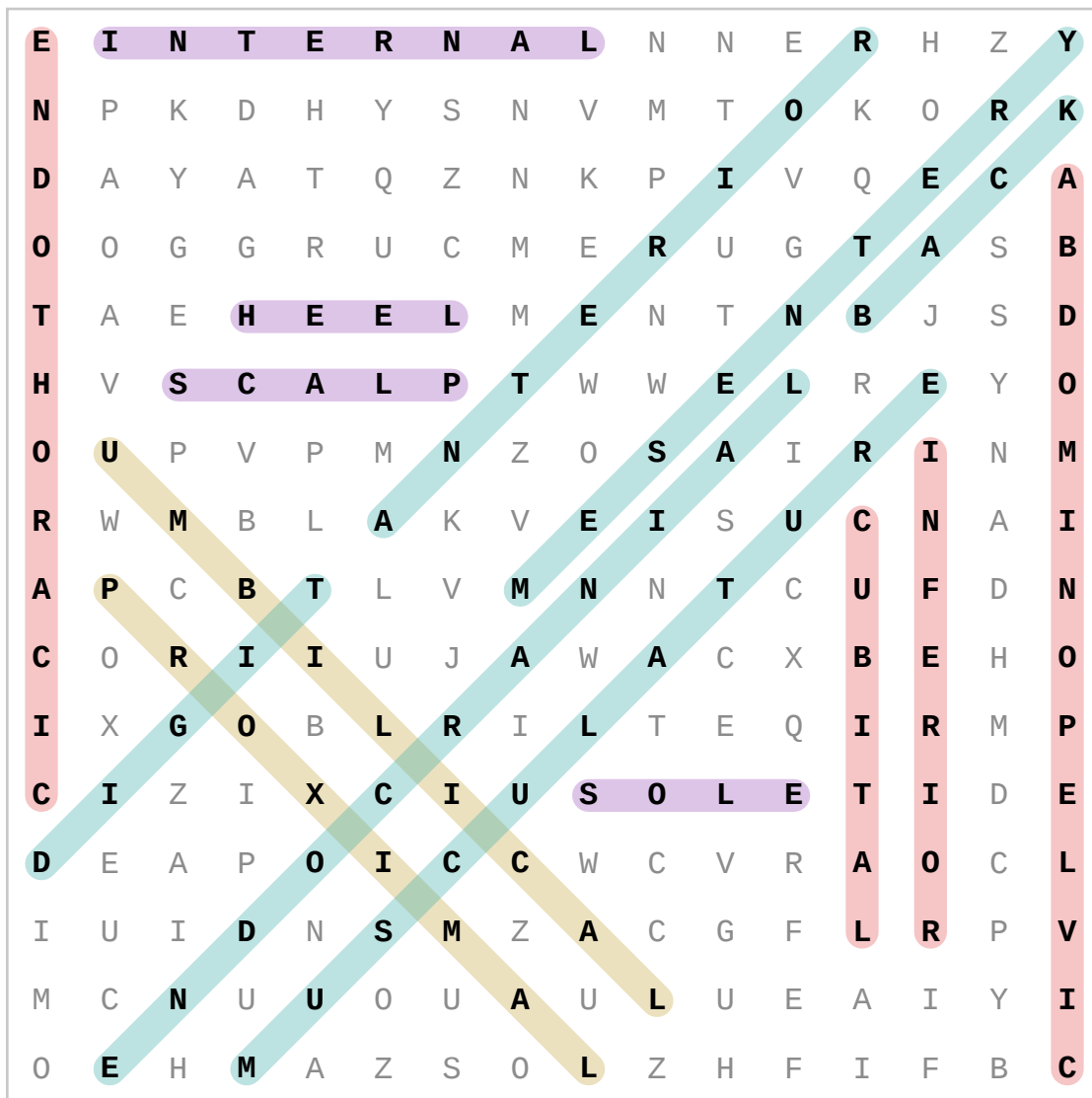

ABDOMINOPELVIC

BACK

DIGIT

ENDOTHORACIC

INFERIOR

MESENTERY

PROXIMAL

SOLE

ANTERIOR

CUBITAL

ENDOCRANIAL

HEEL

INTERNAL

MUSCULATURE

SCALP

UMBILICAL