Human Anatomy Word Search

Puzzle 141



ABDOMINOPELVIC

DISTAL

FASCIA

FORM

MANDIBULAR

PALM

RIGHT

SUPERFICIAL

BODYCAVITY

EPIGASTRIC

FIBROUS

FRONTAL

OBLIQUE

PHALANGEAL

SPINE

TEMPORAL

Human Anatomy Word Search

Puzzle-Solution 141



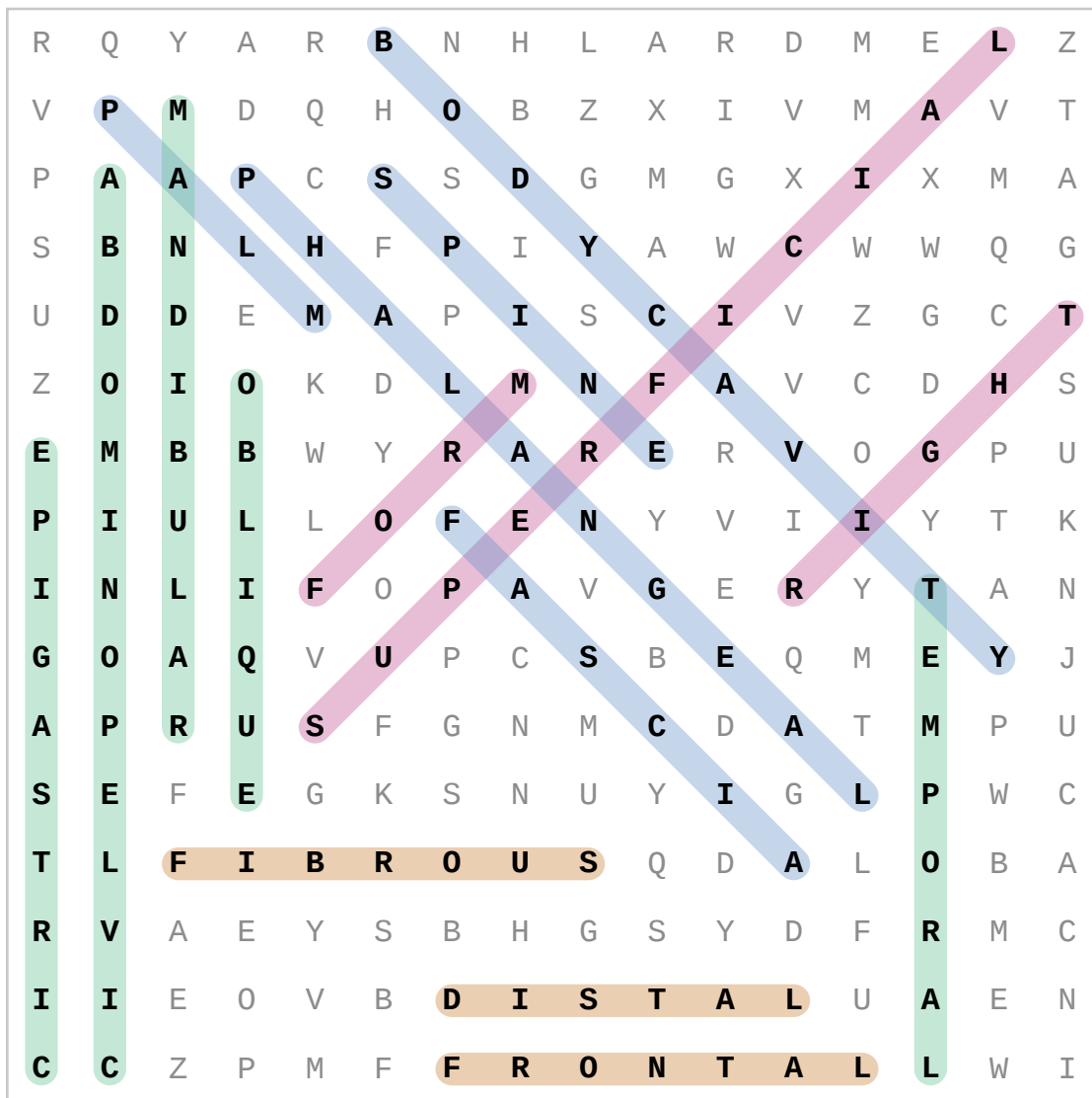

ABDOMINOPELVIC

DISTAL

FASCIA

FORM

MANDIBULAR

PALM

RIGHT

SUPERFICIAL

BODYCAVITY

EPIGASTRIC

FIBROUS

FRONTAL

OBLIQUE

PHALANGEAL

SPINE

TEMPORAL