Human Anatomy Word Search

Puzzle 142

ABDOMEN
BRANCH
DIGIT
EPIGASTRIC
ILIOTIBIAL
PERICARDIAL
SUBSCAPULAR
TRUNK

ACCESSORY
CUTANEOUS
DISTAL
FASCIAL
LEG
PUBIC
SYMMETRY
VERTEBRAL

Human Anatomy Word Search

Puzzle-Solution 142



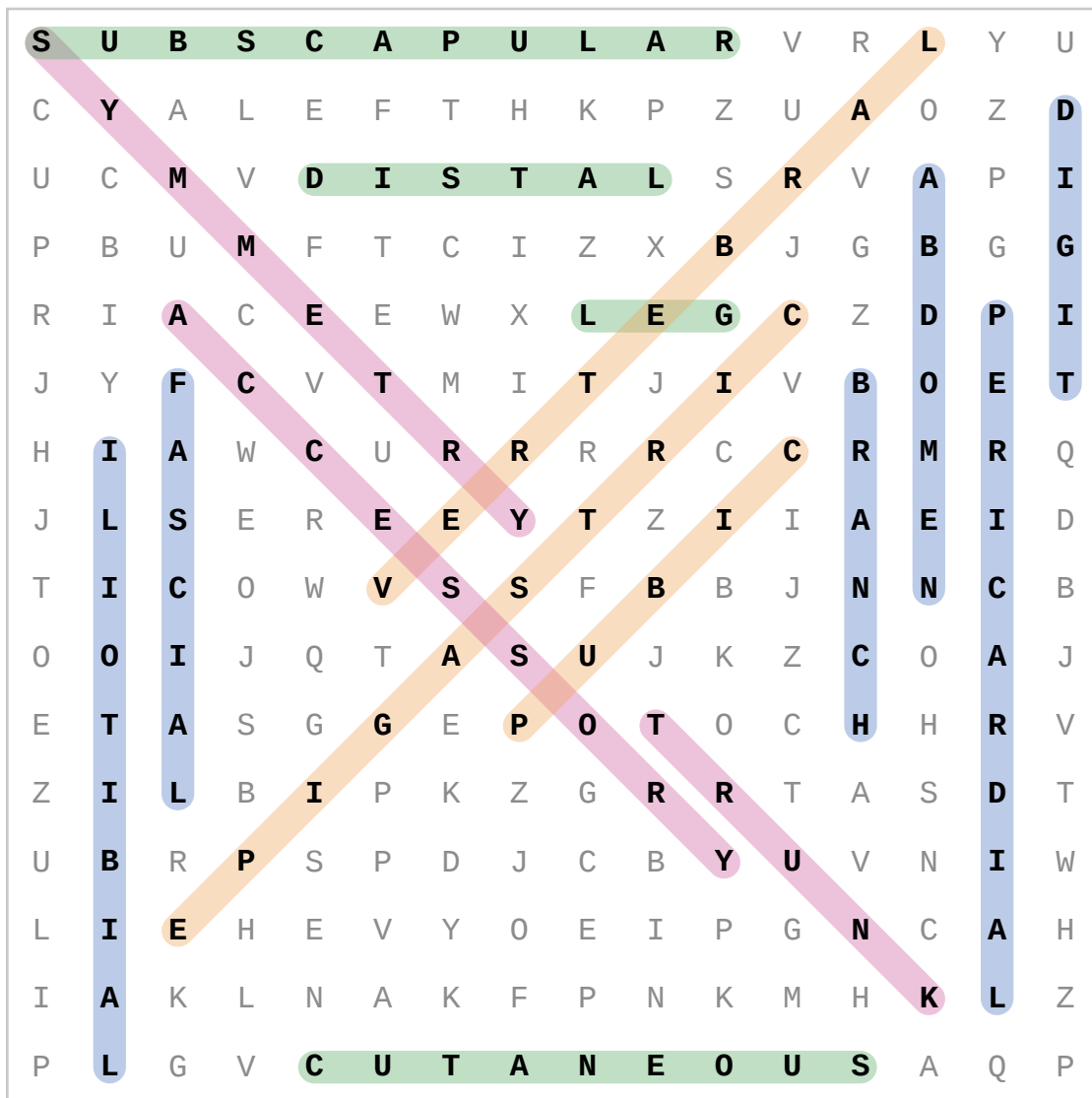

ABDOMEN
BRANCH
DIGIT
EPIGASTRIC
ILIOTIBIAL
PERICARDIAL
SUBSCAPULAR
TRUNK

ACCESSORY
CUTANEOUS
DISTAL
FASCIAL
LEG
PUBIC
SYMMETRY
VERTEBRAL