Human Anatomy Word Search

Puzzle 143

ACCESSORY
BRANCH
DEEP
LIMB
OBLIQUE
PERITONEAL
RETROPERITONEAL
SYMMETRY

ANATOMY
CONNECTIVE
HUMAN
MUSCULATURE
PEDAL
PLANE
SUBCUTANEOUS
THORAX

Human Anatomy Word Search

Puzzle-Solution 143



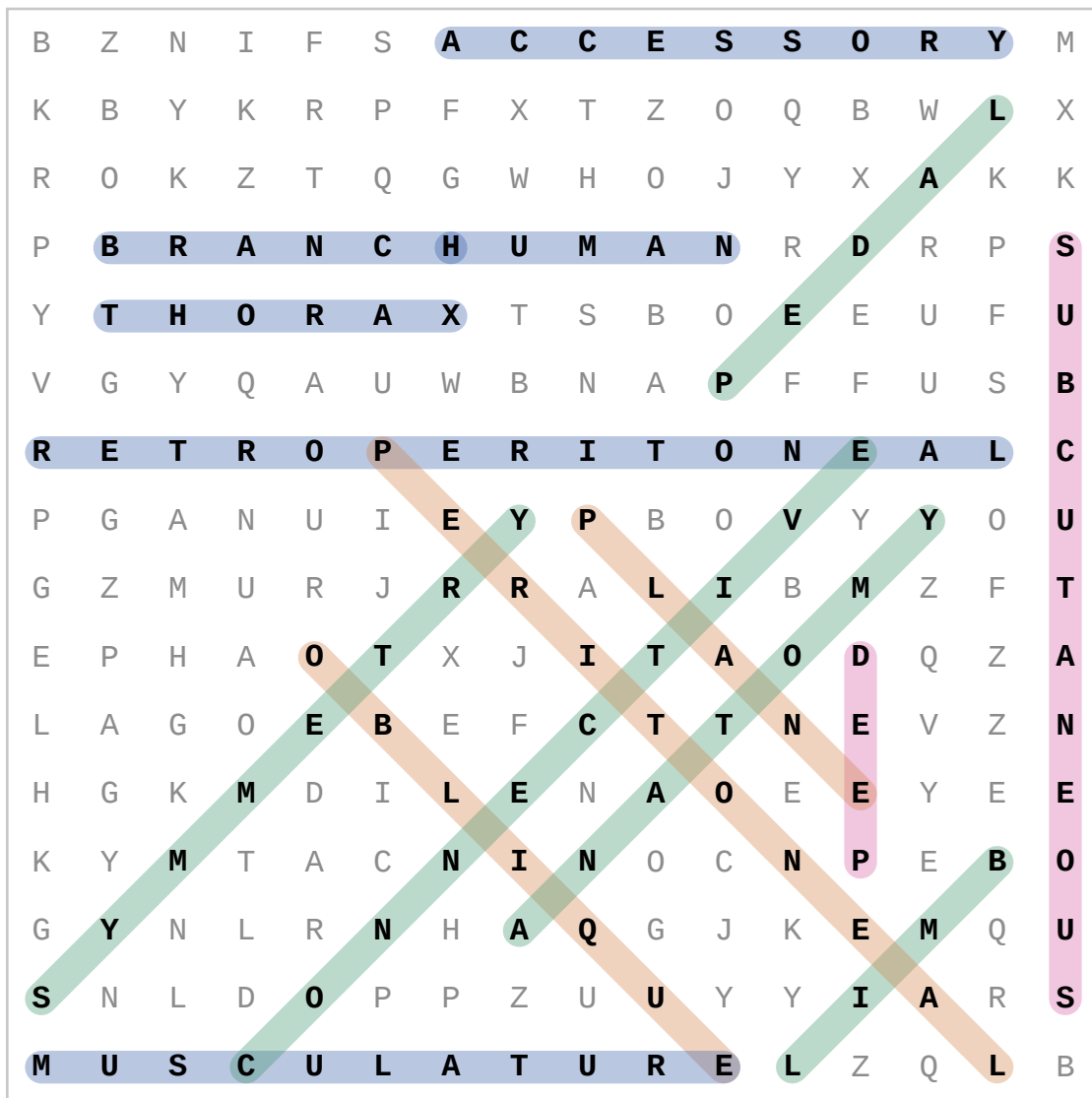

ACCESSORY
BRANCH
DEEP
LIMB
OBLIQUE
PERITONEAL
RETROPERITONEAL
SYMMETRY

ANATOMY
CONNECTIVE
HUMAN
MUSCULATURE
PEDAL
PLANE
SUBCUTANEOUS
THORAX