Human Anatomy Word Search

Puzzle 146

ACROMIAL
CARPAL
CUTANEOUS
FOREHEAD
JOINT
NERVE
PLANE
SURFACE

AXILLARY
CAVITY
DORSAL
ILIAC
LUMBAR
PATELLAR
SHIN
WRIST

Human Anatomy Word Search

Puzzle-Solution 146



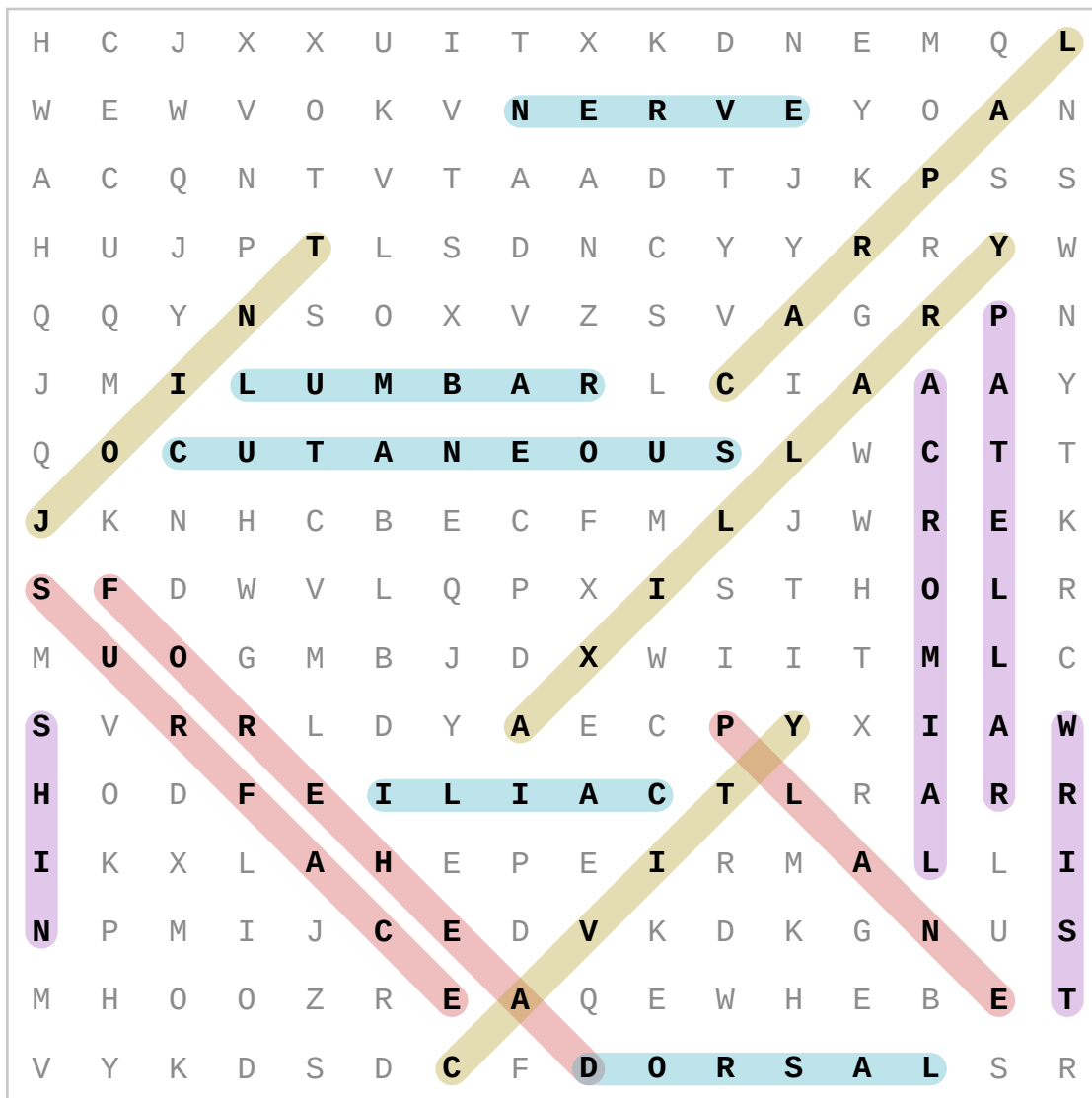

ACROMIAL
CARPAL
CUTANEOUS
FOREHEAD
JOINT
NERVE
PLANE
SURFACE

AXILLARY
CAVITY
DORSAL
ILIAC
LUMBAR
PATELLAR
SHIN
WRIST