Human Anatomy Word Search

Puzzle 147

ANTERIOR
BODYCAVITY
CONNECTIVE
FOOT
LINEAR
ORGANISM
RETROPERITONEAL
SURGICAL

AXILLARY
CHIN
ENDOCRANIAL
JOINT
NUCHAL
POSITION
SUPERFICIAL
THORACIC

Human Anatomy Word Search

Puzzle-Solution 147



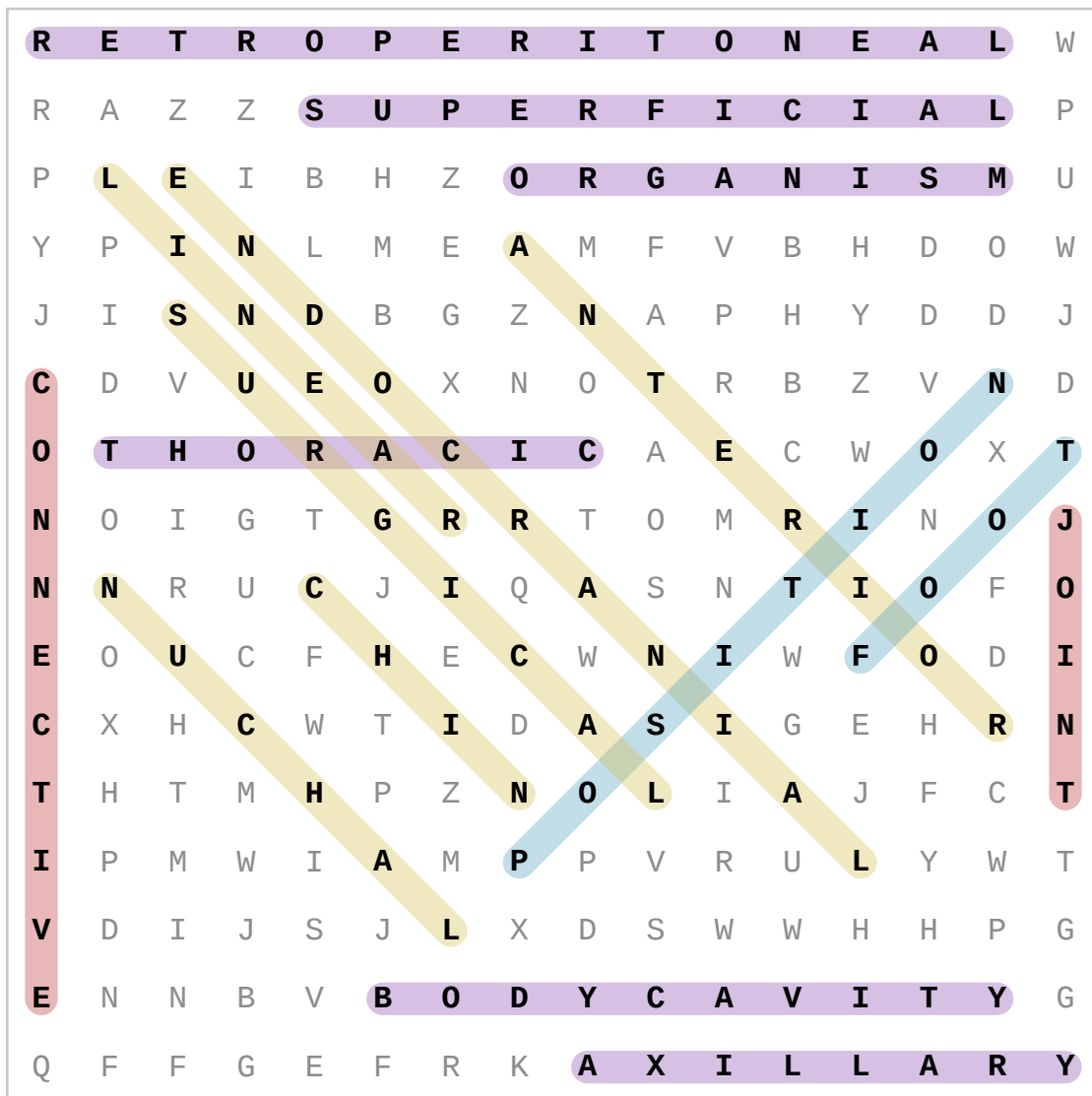

ANTERIOR
BODYCAVITY
CONNECTIVE
FOOT
LINEAR
ORGANISM
RETROPERITONEAL
SURGICAL

AXILLARY
CHIN
ENDOCRANIAL
JOINT
NUCHAL
POSITION
SUPERFICIAL
THORACIC