Human Anatomy Word Search

Puzzle 148

AXILLA
CAVITY
DORSAL
INTERNAL
NASAL
ORGANISM
PUBIC
SUPERFICIAL

BACK
COCCYGEAL
FINGER
LOCATION
ORAL
PLANTAR
STRUCTURE
UNILATERAL

Human Anatomy Word Search

Puzzle-Solution 148



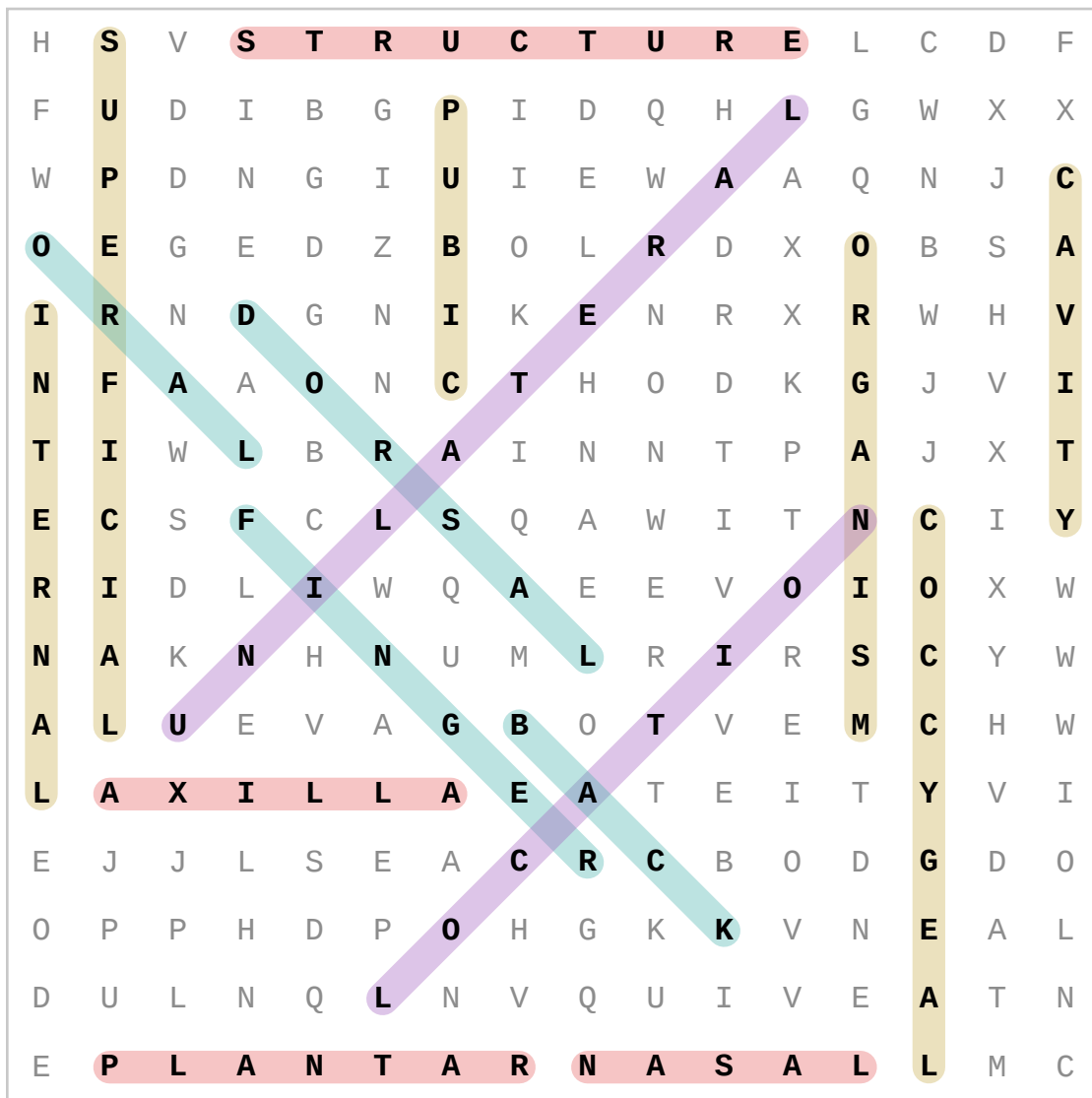

AXILLA
CAVITY
DORSAL
INTERNAL
NASAL
ORGANISM
PUBIC
SUPERFICIAL

BACK
COCCYGEAL
FINGER
LOCATION
ORAL
PLANTAR
STRUCTURE
UNILATERAL