Human Anatomy Word Search

Puzzle 149

CLINICAL
ELBOW
HOLLOW
PALM
POPLITEAL
SCAPULAR
SKULL
SPINE

CUBITAL
GROIN
OBLIQUE
PLANE
SCALP
SIDE
SPATIAL
TORSO

Human Anatomy Word Search

Puzzle-Solution 149



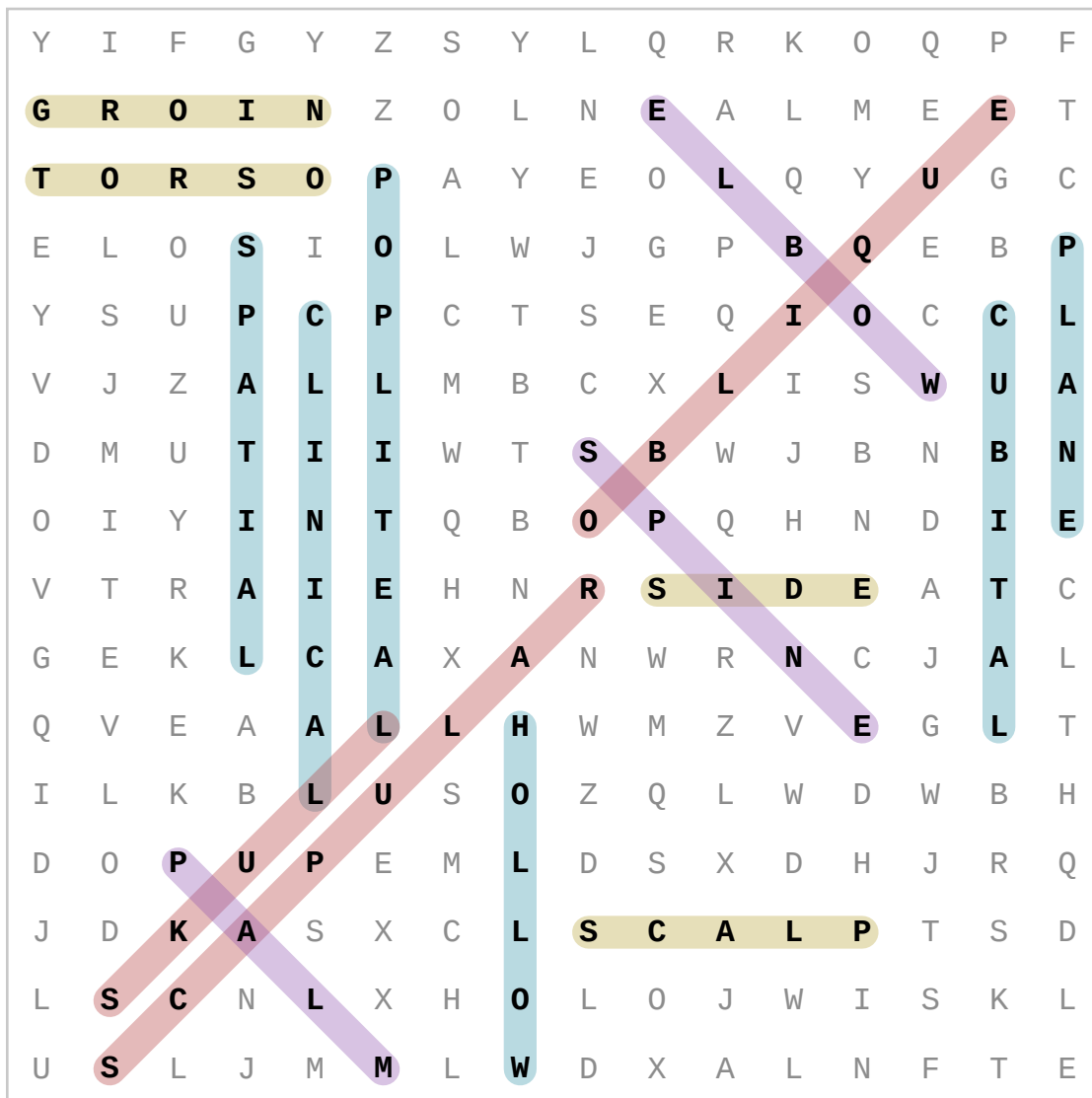

CLINICAL
ELBOW
HOLLOW
PALM
POPLITEAL
SCAPULAR
SKULL
SPINE

CUBITAL
GROIN
OBLIQUE
PLANE
SCALP
SIDE
SPATIAL
TORSO