Human Anatomy Word Search

Puzzle 150

CARPAL
FASCIAL
HIP
LABIAL
OCCIPITAL
PECTORAL
SIDE
SYMMETRY

CAVITY
FIBROUS
HOLLOW
NECK
ORAL
POSITION
STERNAL
THIGH

Human Anatomy Word Search

Puzzle-Solution 150



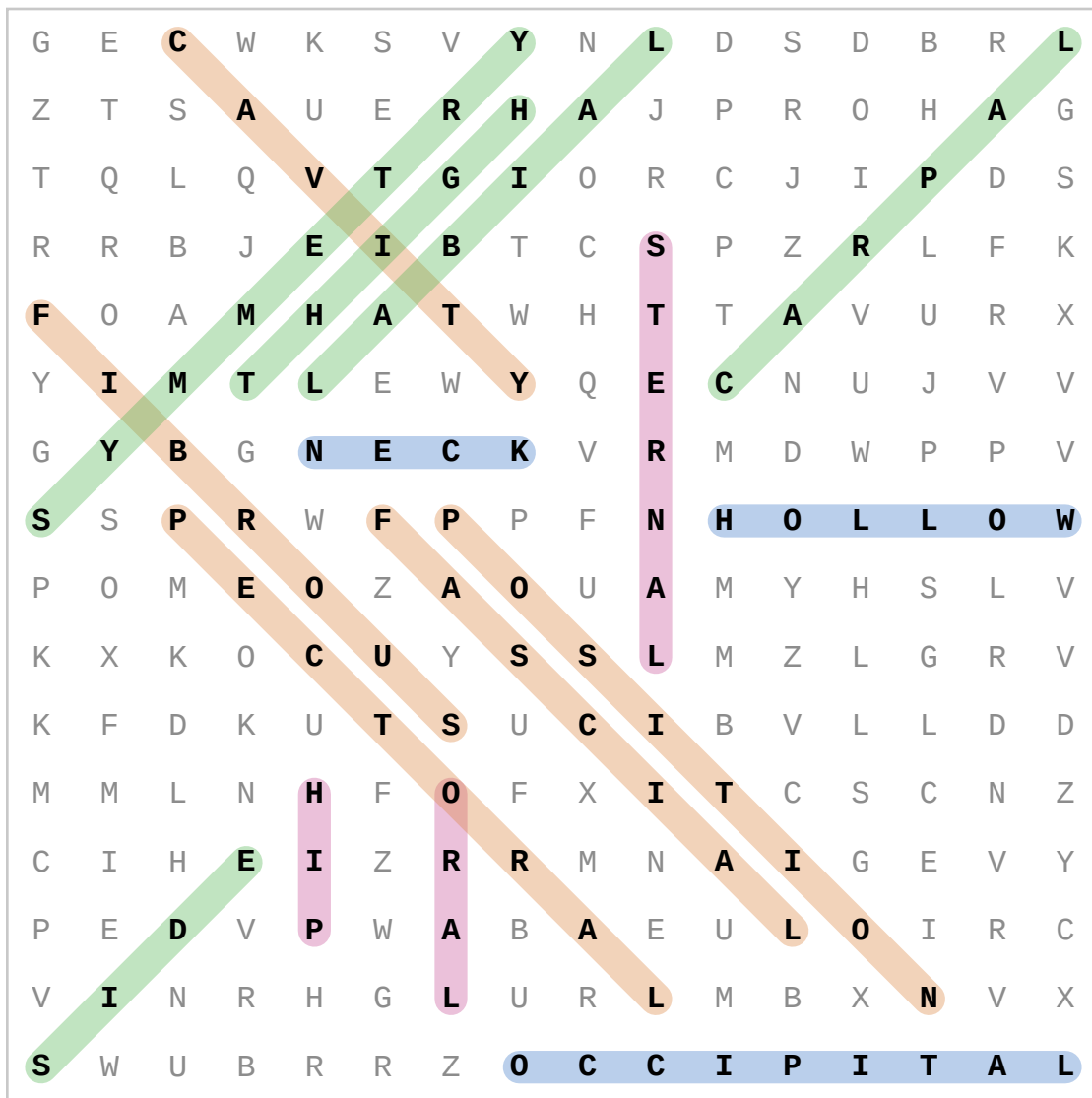

**CARPAL
FASCIAL
HIP
LABIAL
OCCIPITAL
PECTORAL
SIDE
SYMMETRY**

**CAVITY
FIBROUS
HOLLOW
NECK
ORAL
POSITION
STERNAL
THIGH**