Human Anatomy Word Search

Puzzle 151

ACROMIAL
BILATERAL
FINGER
LEG
NECK
ORBIT
PROJECTION
THORACIC

AXILLARY
CUBITAL
INTERNAL
LOCATION
NUCHAL
PALM
RELATION
VENTRAL

Human Anatomy Word Search

Puzzle-Solution 151



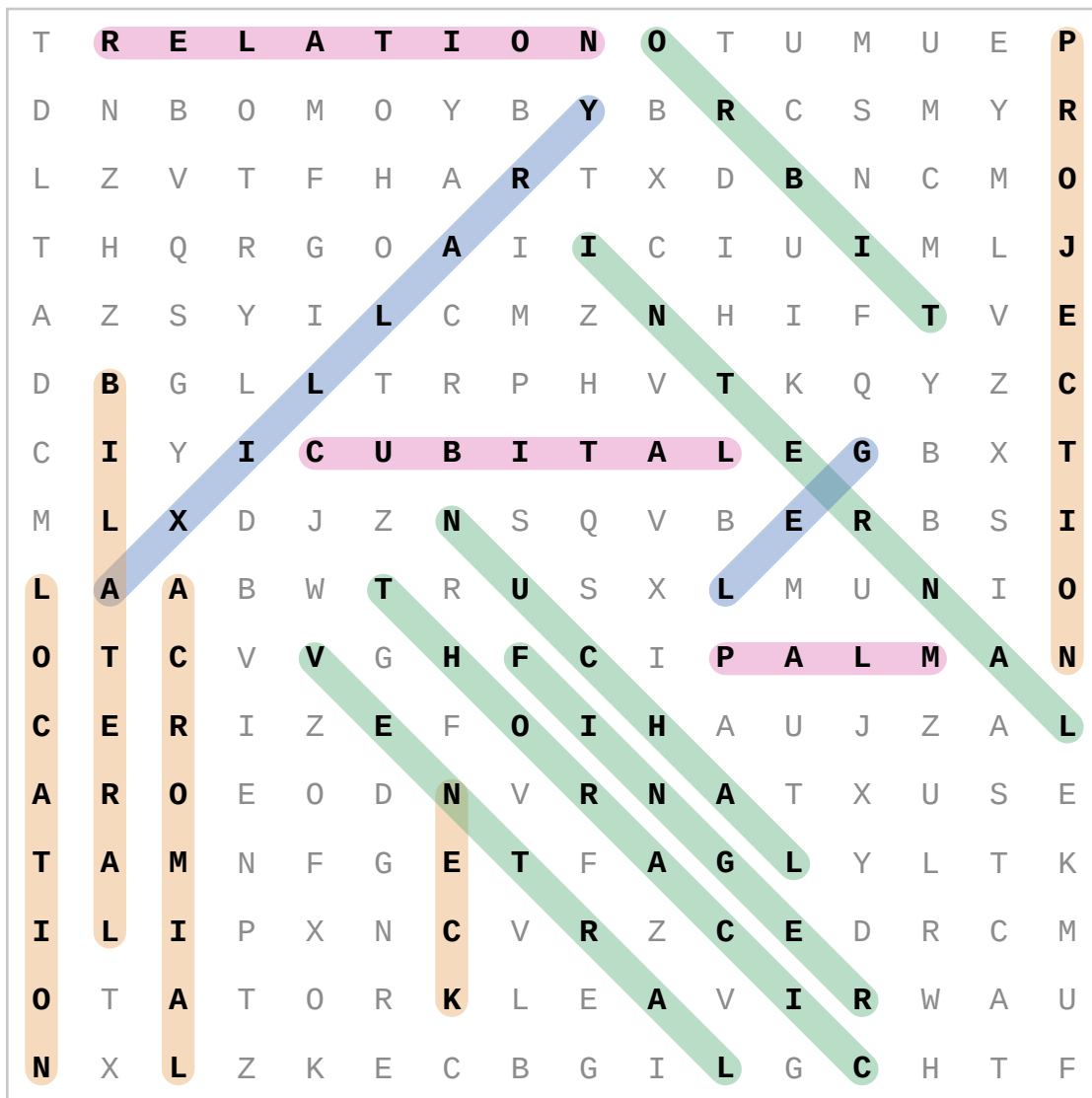

ACROMIAL
BILATERAL
FINGER
LEG
NECK
ORBIT
PROJECTION
THORACIC

AXILLARY
CUBITAL
INTERNAL
LOCATION
NUCHAL
PALM
RELATION
VENTRAL