Human Anatomy Word Search

Puzzle 152

ABDUCTION
BILATERAL
ENDOCRANIAL
FLANK
MAXILLARY
ORGAN
PLANTAR
TRANSVERSE

BACK
CARPAL
FACIAL
LATERAL
MIDLINE
PERITONEAL
SYMMETRY
ULNAR

Human Anatomy Word Search

Puzzle-Solution 152



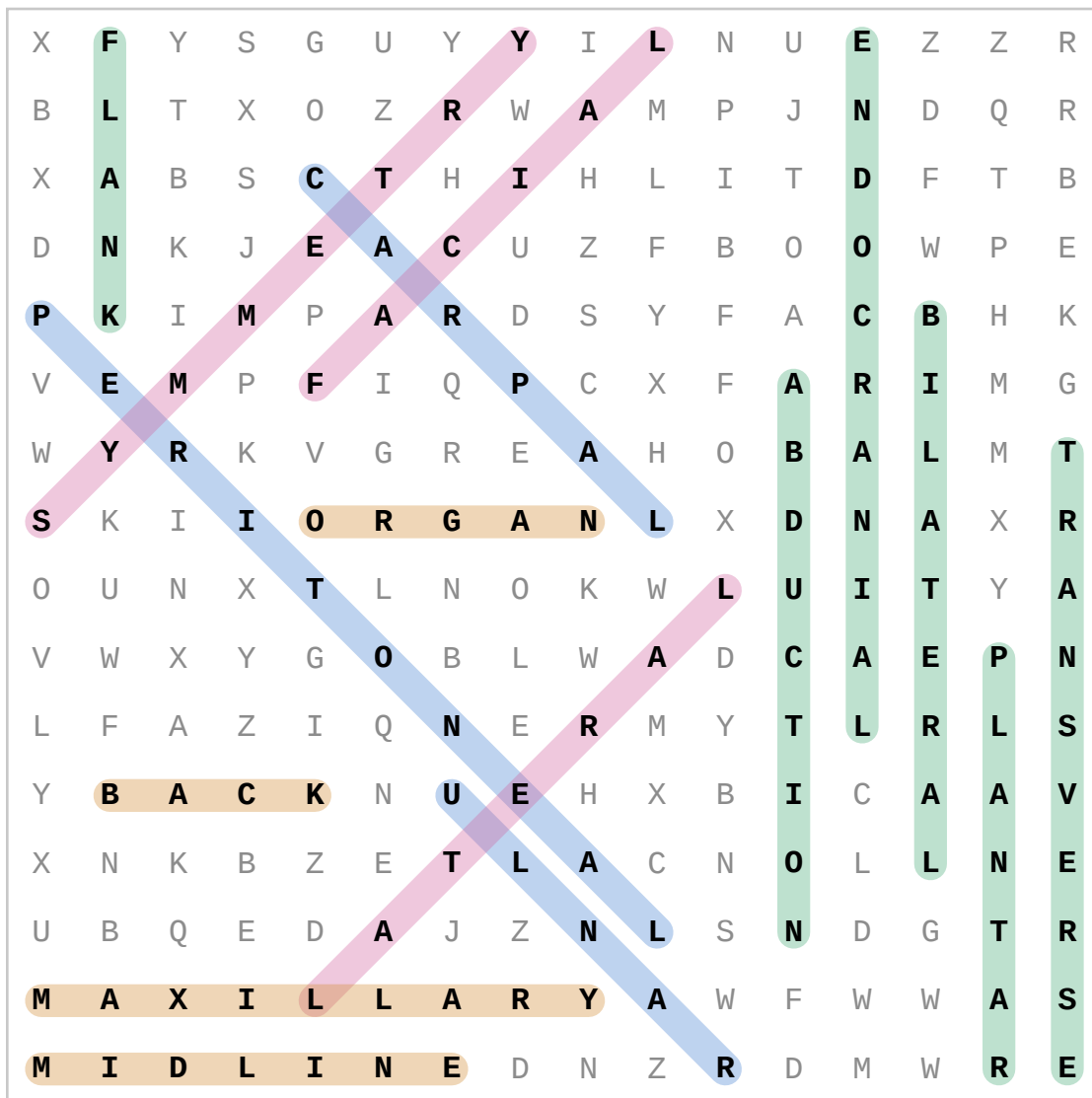

ABDUCTION
BILATERAL
ENDOCRANIAL
FLANK
MAXILLARY
ORGAN
PLANTAR
TRANSVERSE

BACK
CARPAL
FACIAL
LATERAL
MIDLINE
PERITONEAL
SYMMETRY
ULNAR