Human Anatomy Word Search

Puzzle 154

CERVICAL
CLINICAL
FACE
INFERIOR
MIDLINE
POPLITEAL
SPINE
TRANSVERSE

CHEST
DORSAL
FOREHEAD
JOINT
OBLIQUE
RIB
THIGH
UMBILICAL

Human Anatomy Word Search

Puzzle-Solution 154



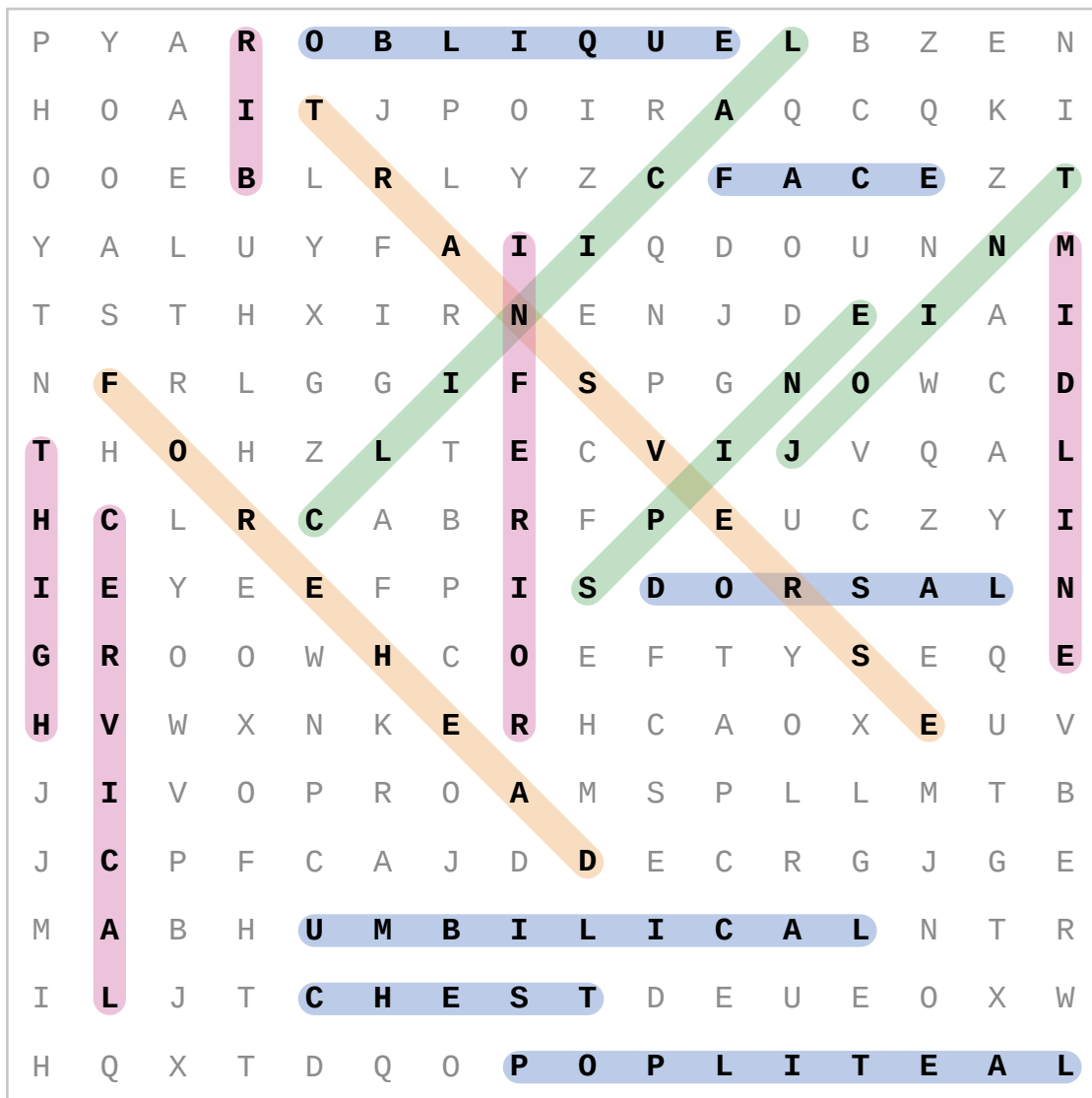

CERVICAL
CLINICAL
FACE
INFERIOR
MIDLINE
POPLITEAL
SPINE
TRANSVERSE

CHEST
DORSAL
FOREHEAD
JOINT
OBLIQUE
RIB
THIGH
UMBILICAL