Human Anatomy Word Search

Puzzle 155

ANTERIOR
BUCCAL
CROSSSECTION
EPIGASTRIC
HIP
KNEE
MAXILLARY
SUPERIOR

AXIAL
CLAVICULAR
ELBOW
GROIN
INFERIOR
LEG
PEDAL
TONGUE

Human Anatomy Word Search

Puzzle-Solution 155



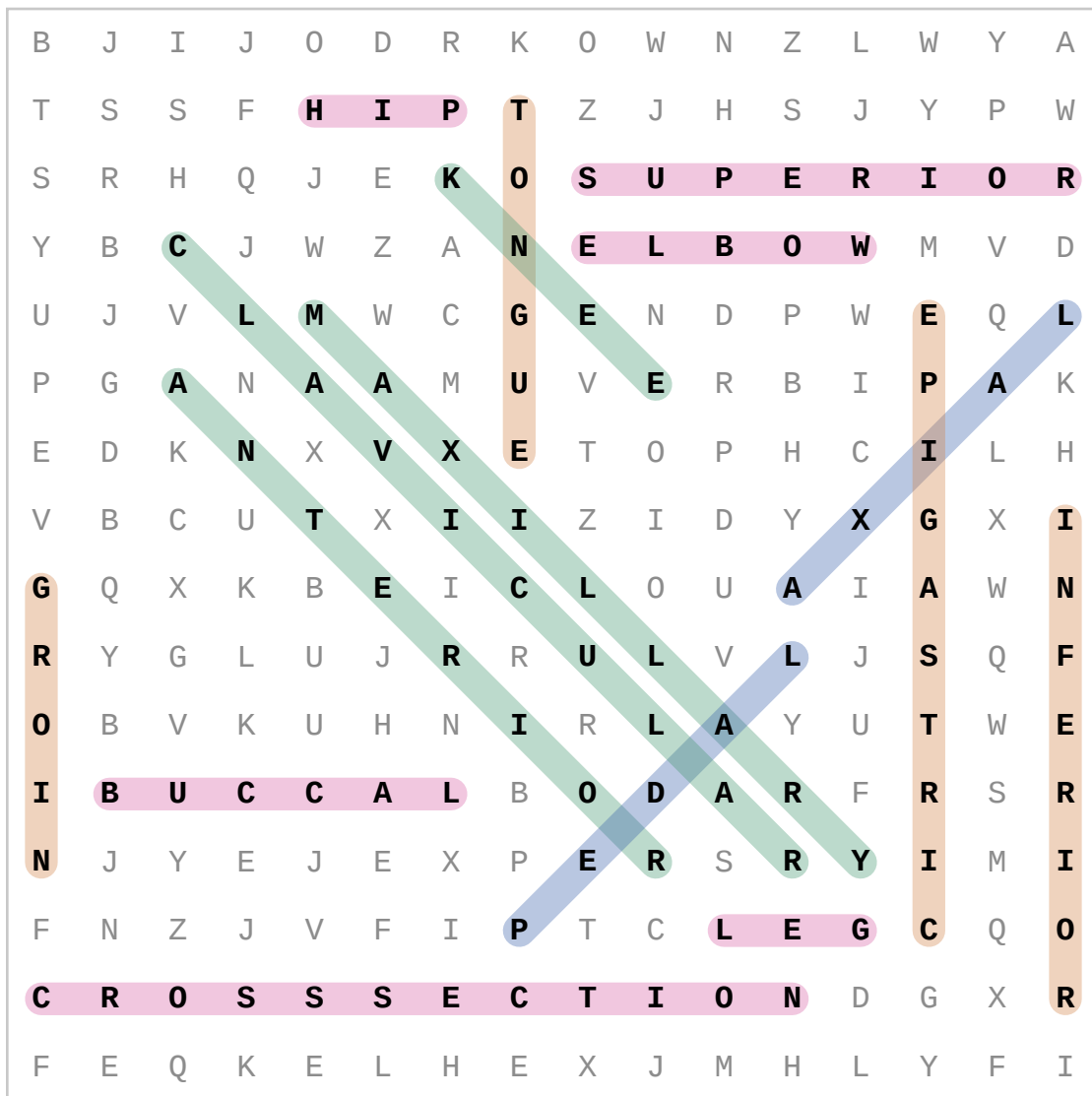

ANTERIOR
BUCCAL
CROSSSECTION
EPIGASTRIC
HIP
KNEE
MAXILLARY
SUPERIOR

AXIAL
CLAVICULAR
ELBOW
GROIN
INFERIOR
LEG
PEDAL
TONGUE