Human Anatomy Word Search

Puzzle 156

ALIGNMENT
BRANCH
CONNECTIVE
JOINT
MEDIAL
PATELLAR
PHALANGEAL
THORAX

APEX
CAVITY
ENDOTHORACIC
KNEE
OCCIPITAL
PERINEAL
SUPERFICIAL
ULNAR

Human Anatomy Word Search

Puzzle-Solution 156



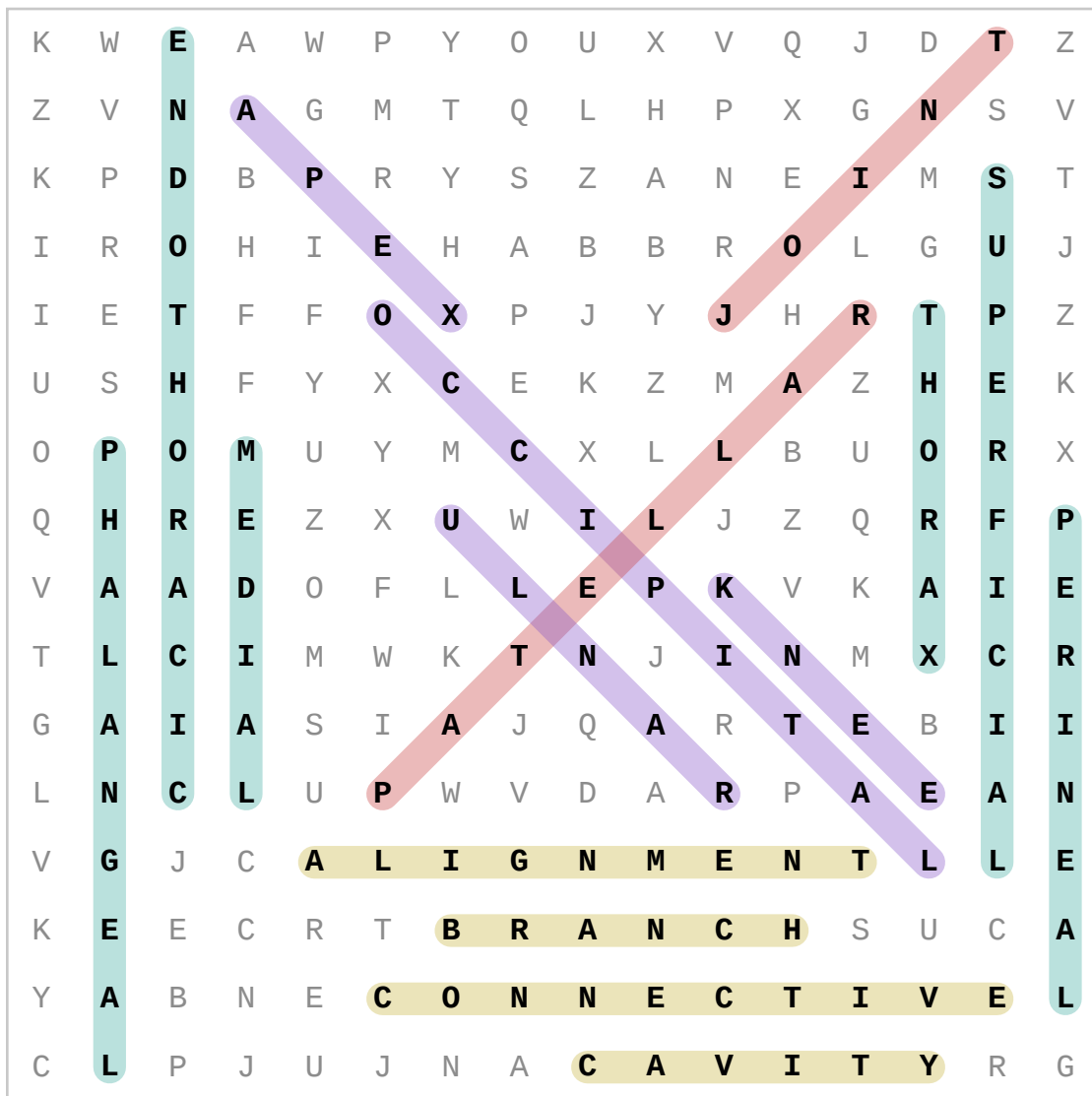

ALIGNMENT
BRANCH
CONNECTIVE
JOINT
MEDIAL
PATELLAR
PHALANGEAL
THORAX

APEX
CAVITY
ENDOTHORACIC
KNEE
OCCIPITAL
PERINEAL
SUPERFICIAL
ULNAR