Human Anatomy Word Search

Puzzle 161

ACROMIAL
CHIN
GROIN
MOUTH
NECK
SACRAL
STRUCTURE
TISSUE

APPENDAGE
ENDOTHORACIC
KNEE
NASAL
RIGHT
SKULL
THORAX
WAIST

Human Anatomy Word Search

Puzzle-Solution 161



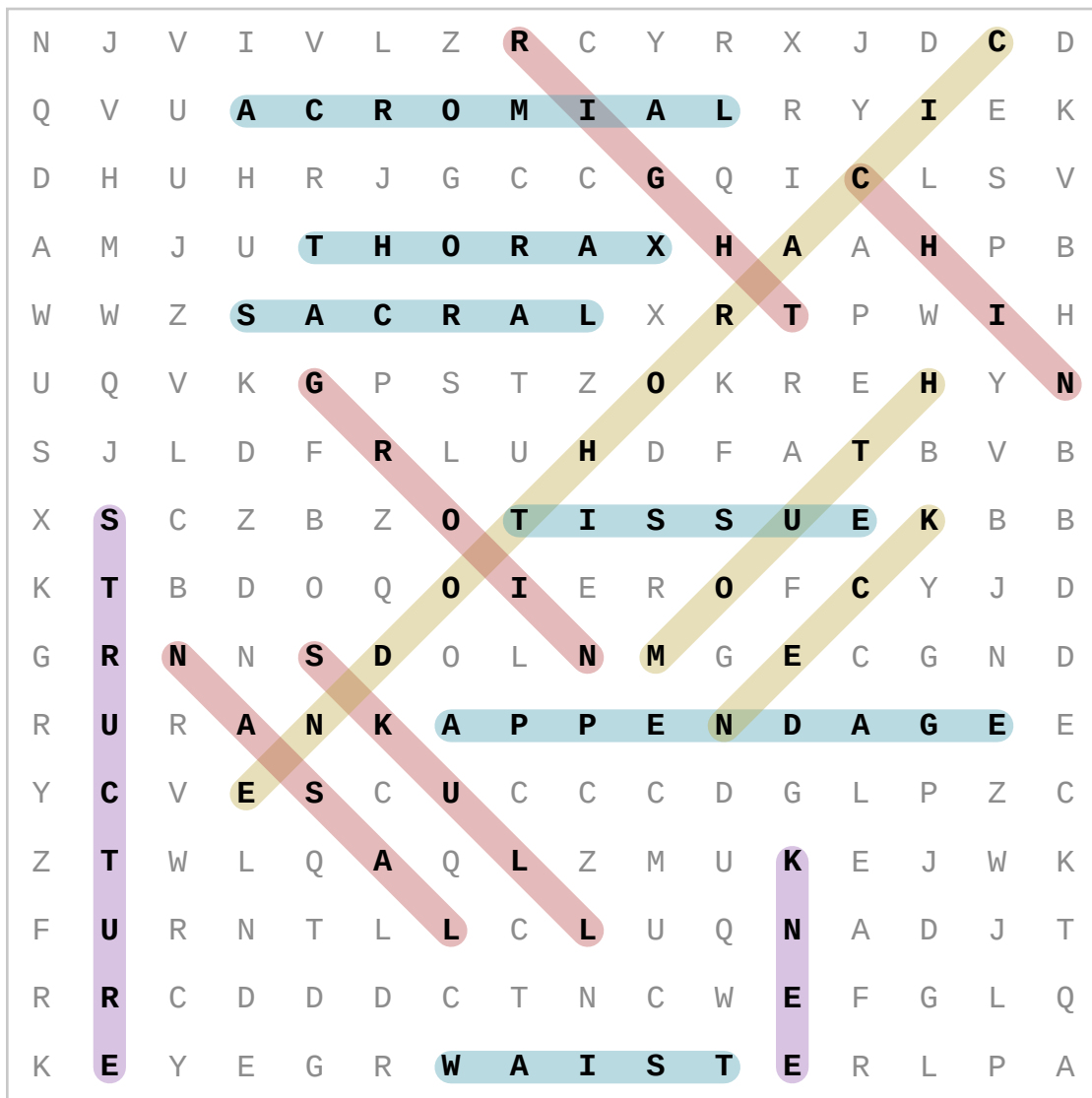

ACROMIAL
CHIN
GROIN
MOUTH
NECK
SACRAL
STRUCTURE
TISSUE

APPENDAGE
ENDOTHORACIC
KNEE
NASAL
RIGHT
SKULL
THORAX
WAIST