Human Anatomy Word Search

Puzzle 162

APEX
CRANIAL
DEEP
FASCIA
HUMAN
PERITONEAL
PROXIMAL
SUPERIOR

BACK
CUBITAL
FACE
FOREHEAD
ILIOTIBIAL
PLEURAL
SUPERFICIAL
VENTRAL

Human Anatomy Word Search

Puzzle-Solution 162



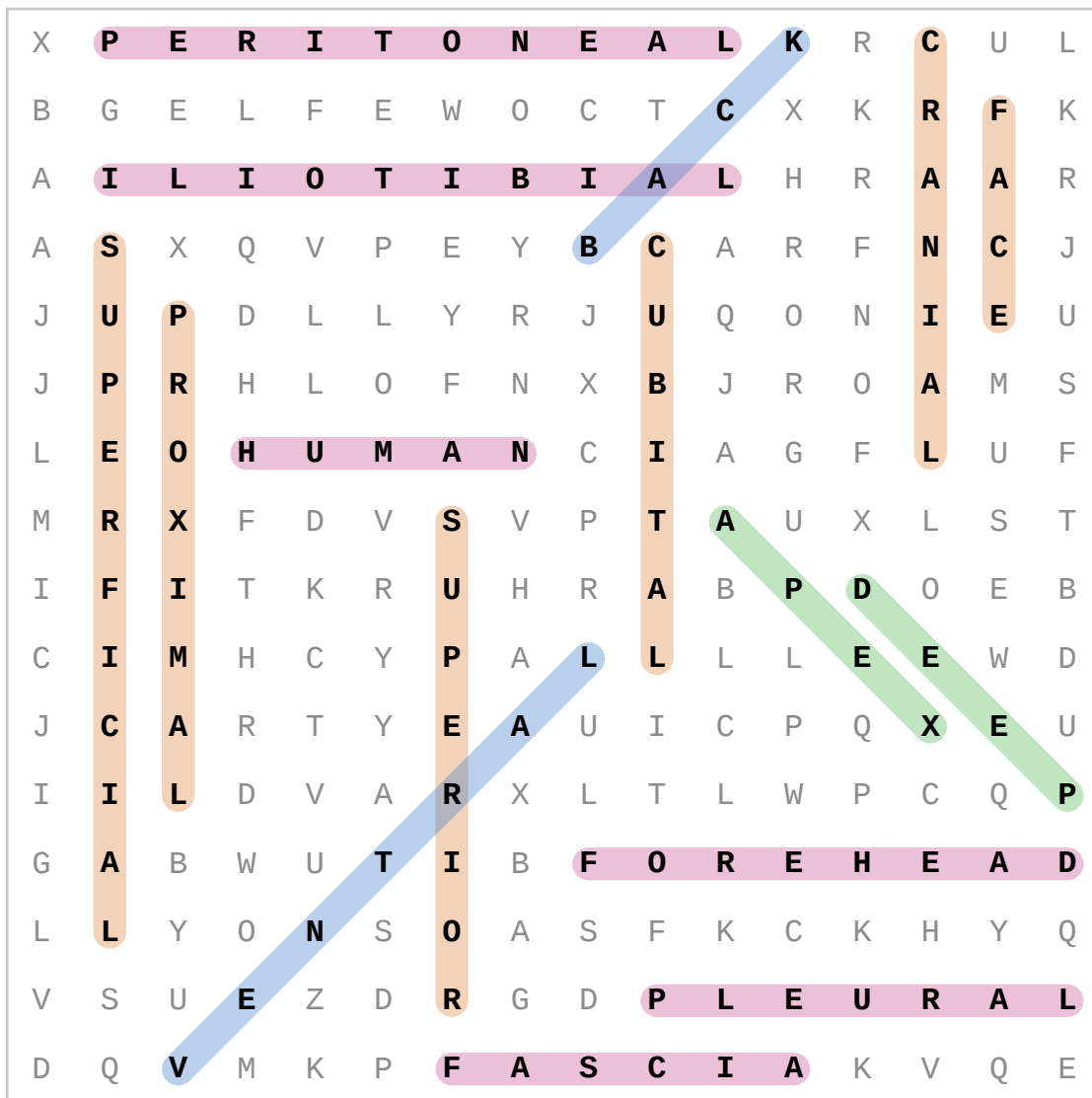

APEX
CRANIAL
DEEP
FASCIA
HUMAN
PERITONEAL
PROXIMAL
SUPERIOR

BACK
CUBITAL
FACE
FOREHEAD
ILIOTIBIAL
PLEURAL
SUPERFICIAL
VENTRAL