Human Anatomy Word Search

Puzzle 163

BILATERAL
EXTERNAL
GLAND
LOCATION
ORBITAL
PLEURAL
STRUCTURE
TEMPORAL

CUBITAL
FASCIA
GROIN
MORPHOLOGY
PERINEAL
SACRAL
SYMMETRY
THIGH

Human Anatomy Word Search

Puzzle-Solution 163



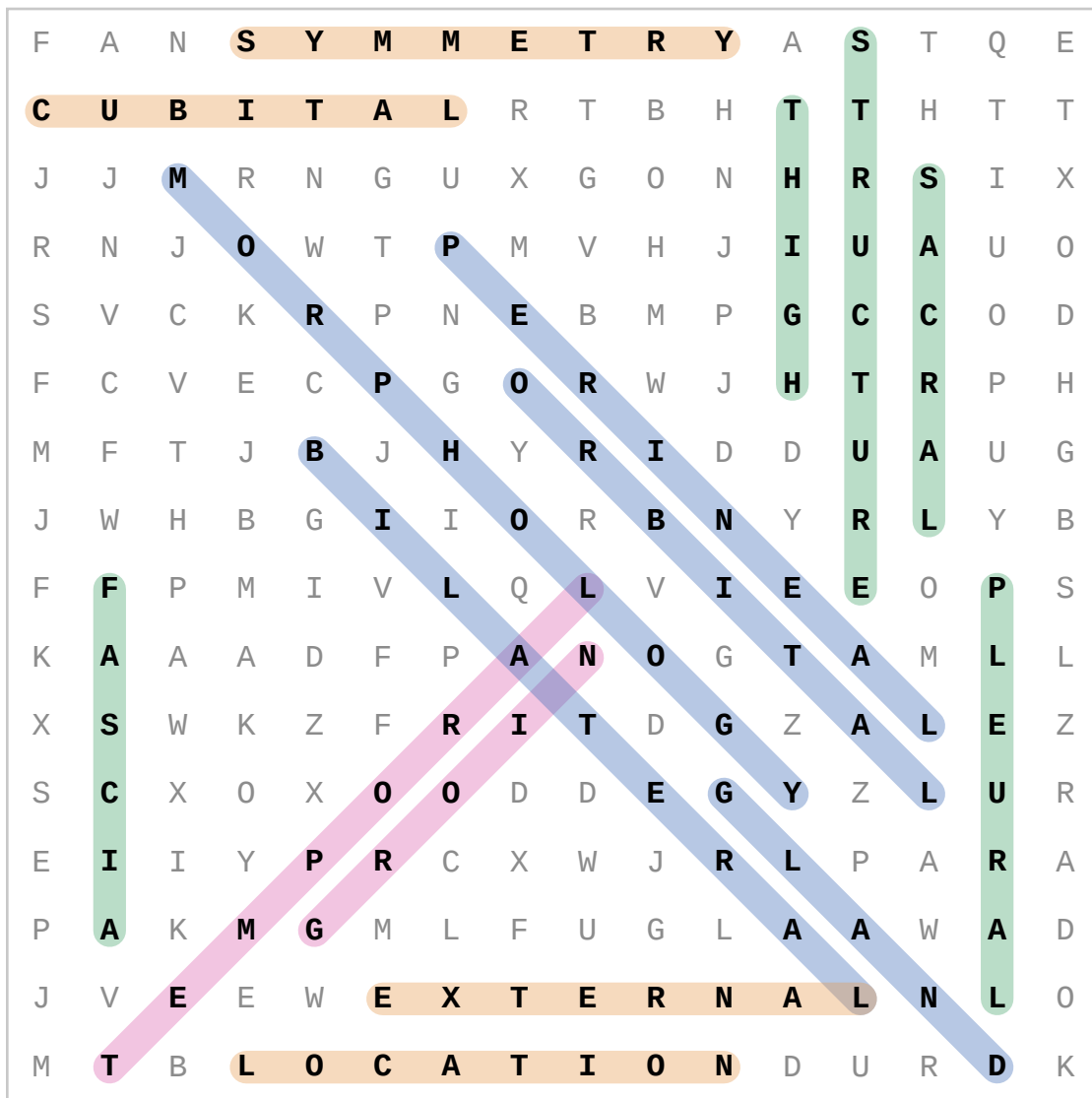

BILATERAL
EXTERNAL
GLAND
LOCATION
ORBITAL
PLEURAL
STRUCTURE
TEMPORAL

CUBITAL
FASCIA
GROIN
MORPHOLOGY
PERINEAL
SACRAL
SYMMETRY
THIGH