Human Anatomy Word Search

Puzzle 167

CAVITY
LEG
OCCIPITAL
PERINEAL
SAGITTAL
SECTION
SUBSCAPULAR
UNILATERAL

FACIAL
LINEAR
ORBITAL
RIB
SCALP
SKIN
TISSUE
WAIST

Human Anatomy Word Search

Puzzle-Solution 167



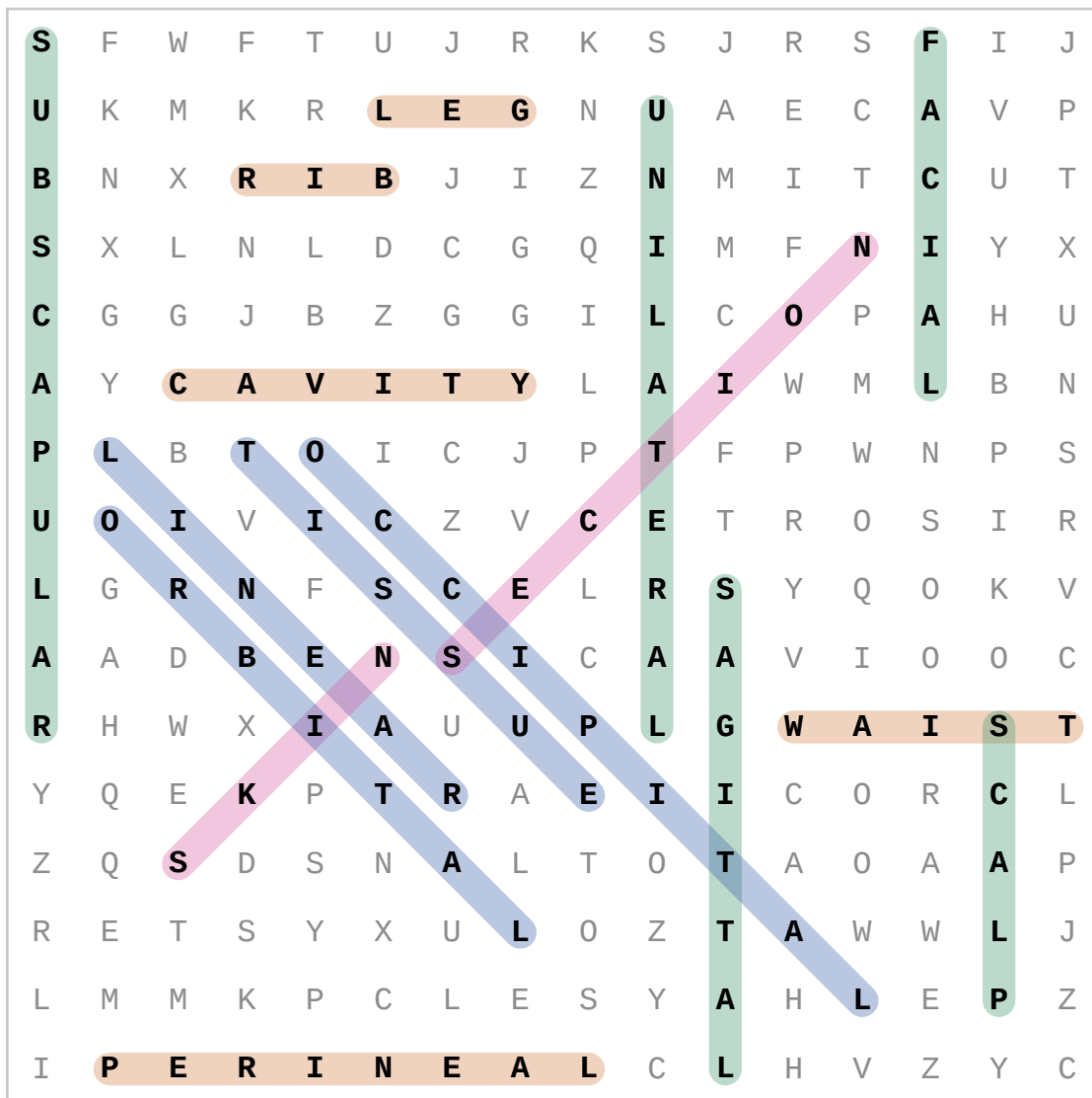

CAVITY
LEG
OCCIPITAL
PERINEAL
SAGITTAL
SECTION
SUBSCAPULAR
UNILATERAL

FACIAL
LINEAR
ORBITAL
RIB
SCALP
SKIN
TISSUE
WAIST