# Human Anatomy Word Search

## Puzzle 169

ABDUCTION  
CERVICAL  
DORSAL  
ENDOTHORACIC  
FLANK  
HUMAN  
MEMBRANE  
RIB

AXILLARY  
CORONAL  
ELBOW  
EPITHELIAL  
FOREHEAD  
ILIOTIBIAL  
PLANE  
STERNAL

# Human Anatomy Word Search

## Puzzle-Solution 169



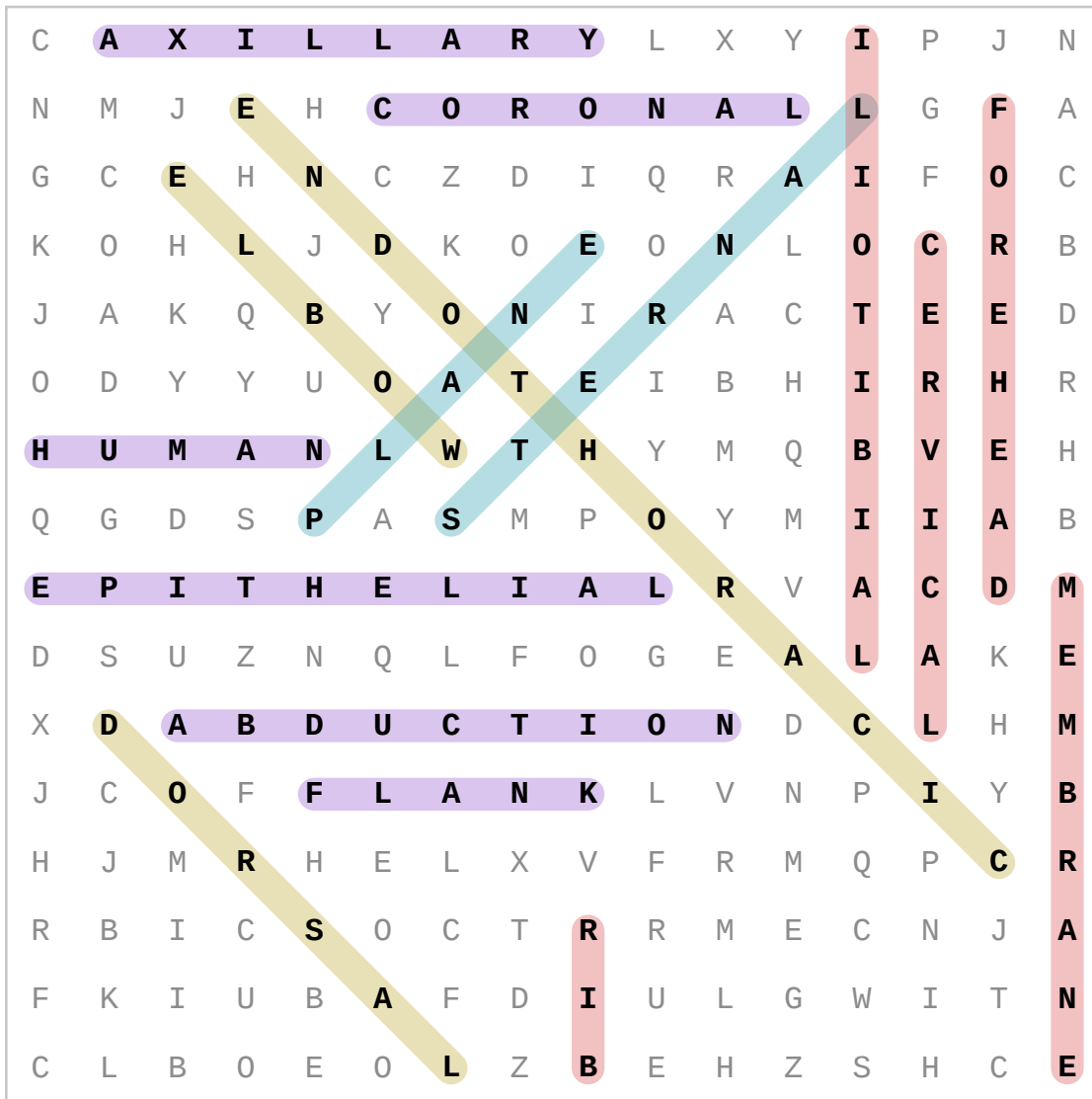

**ABDUCTION**  
**CERVICAL**  
**DORSAL**  
**ENDOTHORACIC**  
**FLANK**  
**HUMAN**  
**MEMBRANE**  
**RIB**

**AXILLARY**  
**CORONAL**  
**ELBOW**  
**EPITHELIAL**  
**FOREHEAD**  
**ILIOTIBIAL**  
**PLANE**  
**STERNAL**