Human Anatomy Word Search

Puzzle 170

ABDOMEN
ARTICULATION
FEMORAL
FRONTAL
INTERNAL
POPLITEAL
SCALP
SPATIAL

ABDOMINOPELVIC
EXTERNAL
FOOT
ILIAC
MEMBRANE
REGION
SIDE
TISSUE

Human Anatomy Word Search

Puzzle-Solution 170



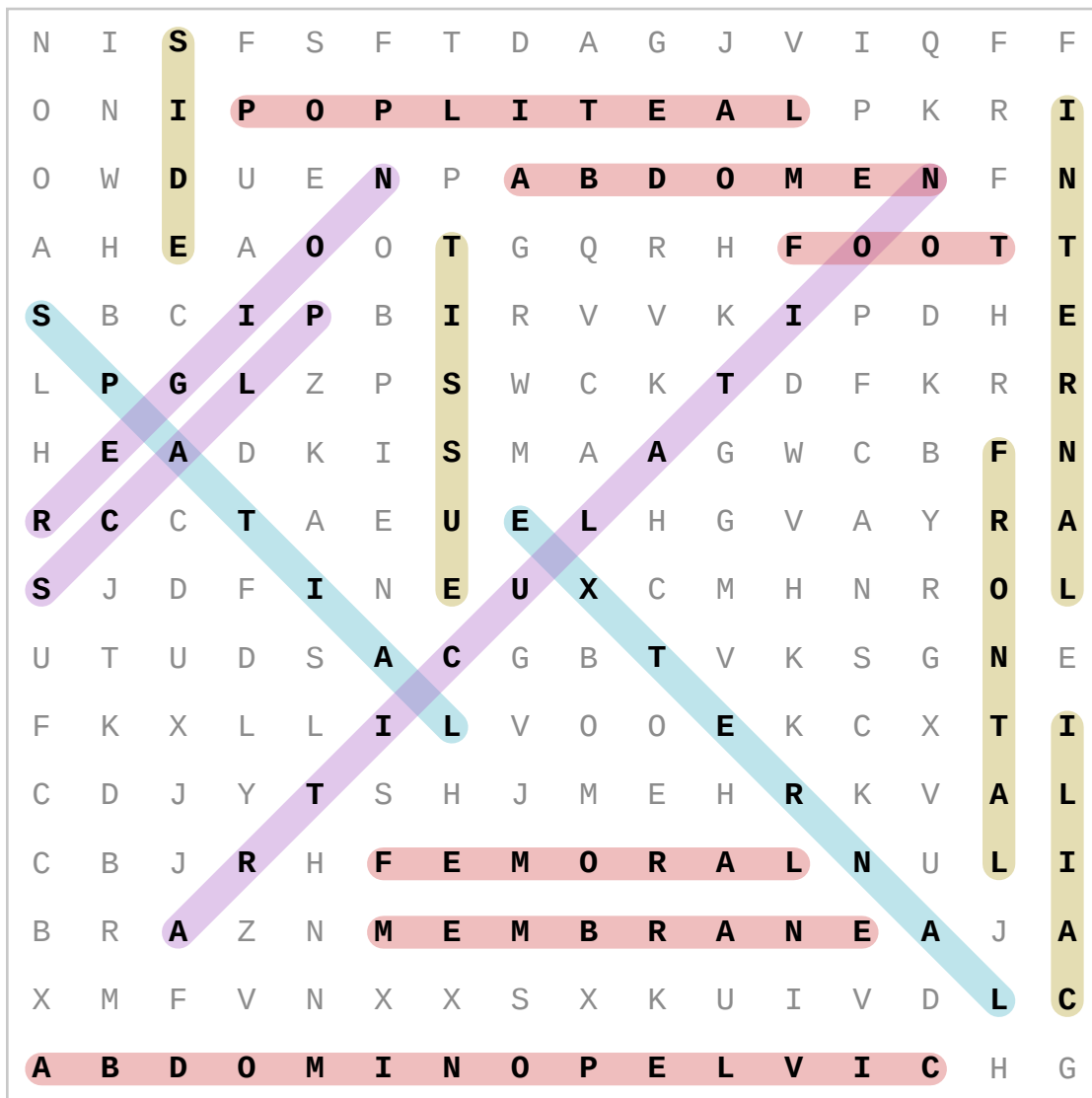

ABDOMEN
ARTICULATION
FEMORAL
FRONTAL
INTERNAL
POPLITEAL
SCALP
SPATIAL

ABDOMINOPELVIC
EXTERNAL
FOOT
ILIAC
MEMBRANE
REGION
SIDE
TISSUE