Human Anatomy Word Search

Puzzle 18

ANTERIOR
BODY
DIGIT
MEMBRANE
PELVIS
PLANE
SKIN
SURFACE

ARTICULATION
BRANCH
JOINT
OCCIPITAL
PERICARDIAL
POSTERIOR
SUBLINGUAL
TRANSVERSE

Human Anatomy Word Search

Puzzle-Solution 18



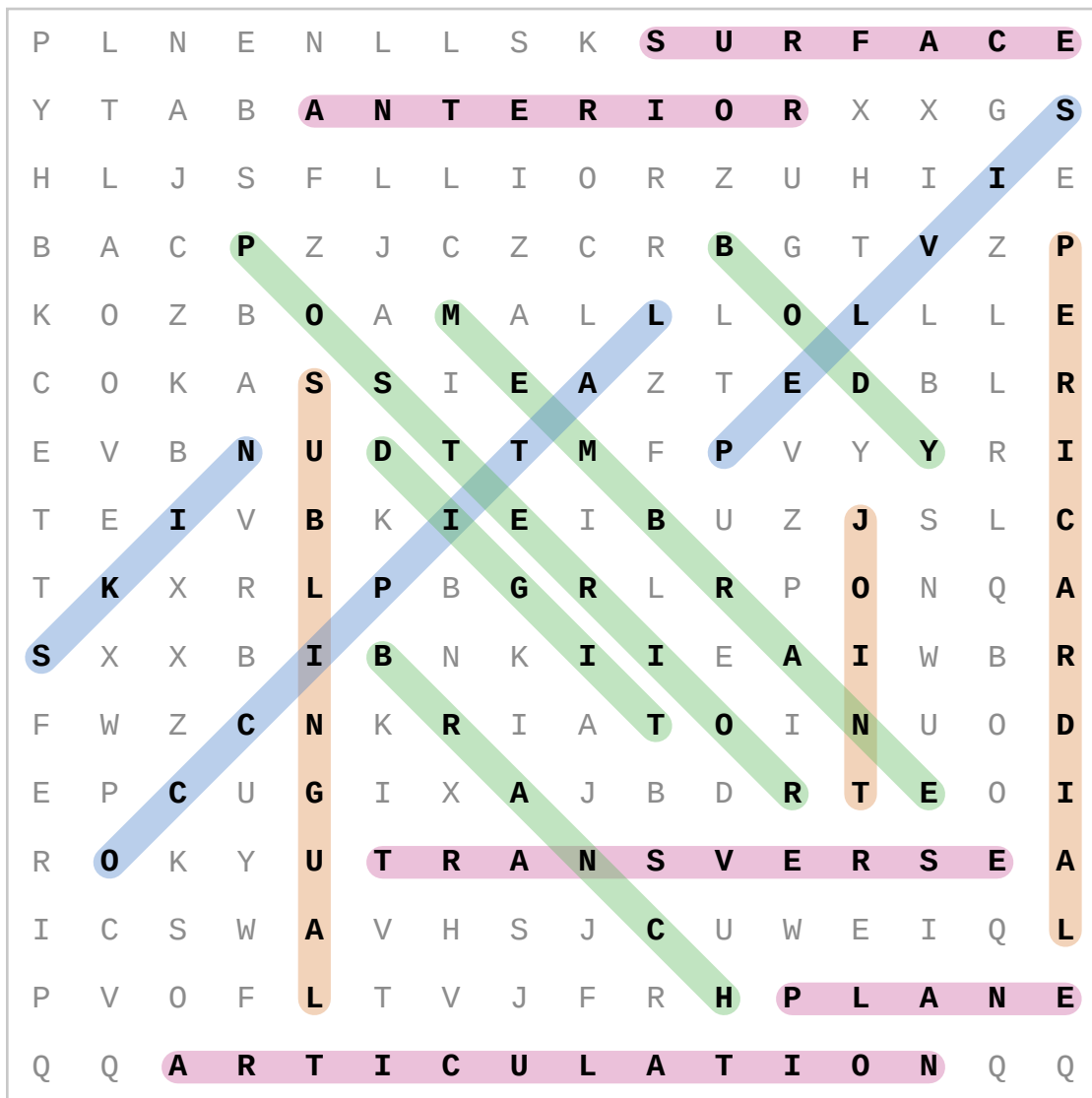

ANTERIOR
BODY
DIGIT
MEMBRANE
PELVIS
PLANE
SKIN
SURFACE

ARTICULATION
BRANCH
JOINT
OCCIPITAL
PERICARDIAL
POSTERIOR
SUBLINGUAL
TRANSVERSE