Human Anatomy Word Search

Puzzle 2

CAVITY
EPITHELIAL
FOREHEAD
LIMB
ORBIT
SHOULDER
SUBSCAPULAR
TRUNK

CUBITAL
FINGER
INFERIOR
MAXILLARY
PALM
SOLE
TONGUE
WRIST

Human Anatomy Word Search

Puzzle-Solution 2



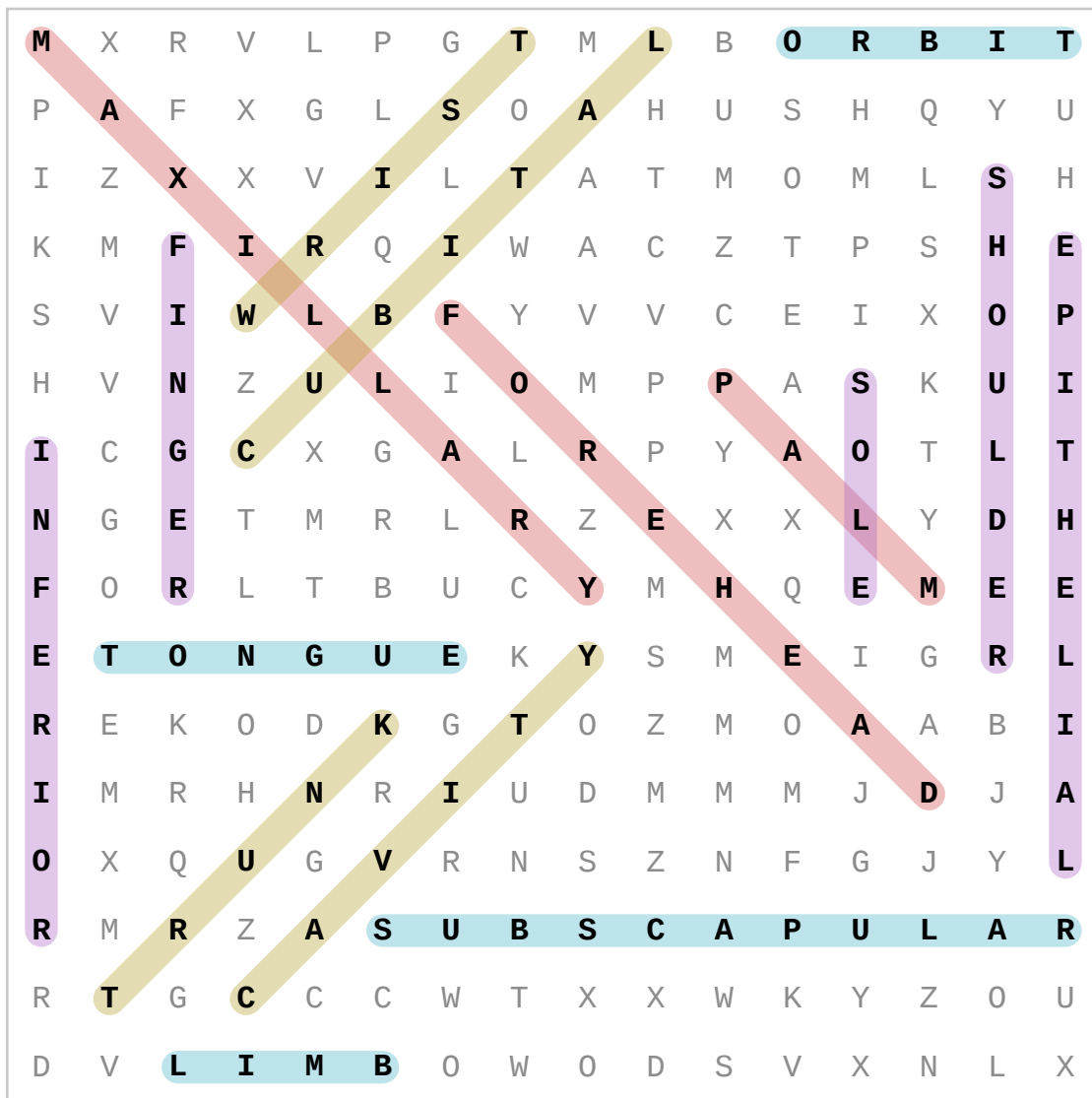

CAVITY
EPITHELIAL
FOREHEAD
LIMB
ORBIT
SHOULDER
SUBSCAPULAR
TRUNK

CUBITAL
FINGER
INFERIOR
MAXILLARY
PALM
SOLE
TONGUE
WRIST