# Human Anatomy Word Search

## Puzzle 20

ABDOMEN  
ANKLE  
CRANIAL  
EXTERNAL  
JOINT  
MANDIBULAR  
PELVIC  
PROXIMAL

ANATOMY  
CALF  
CUTANEOUS  
FACE  
LUMBAR  
OCCIPITAL  
PELVIS  
SUBCLAVIAN

# Human Anatomy Word Search

## Puzzle-Solution 20



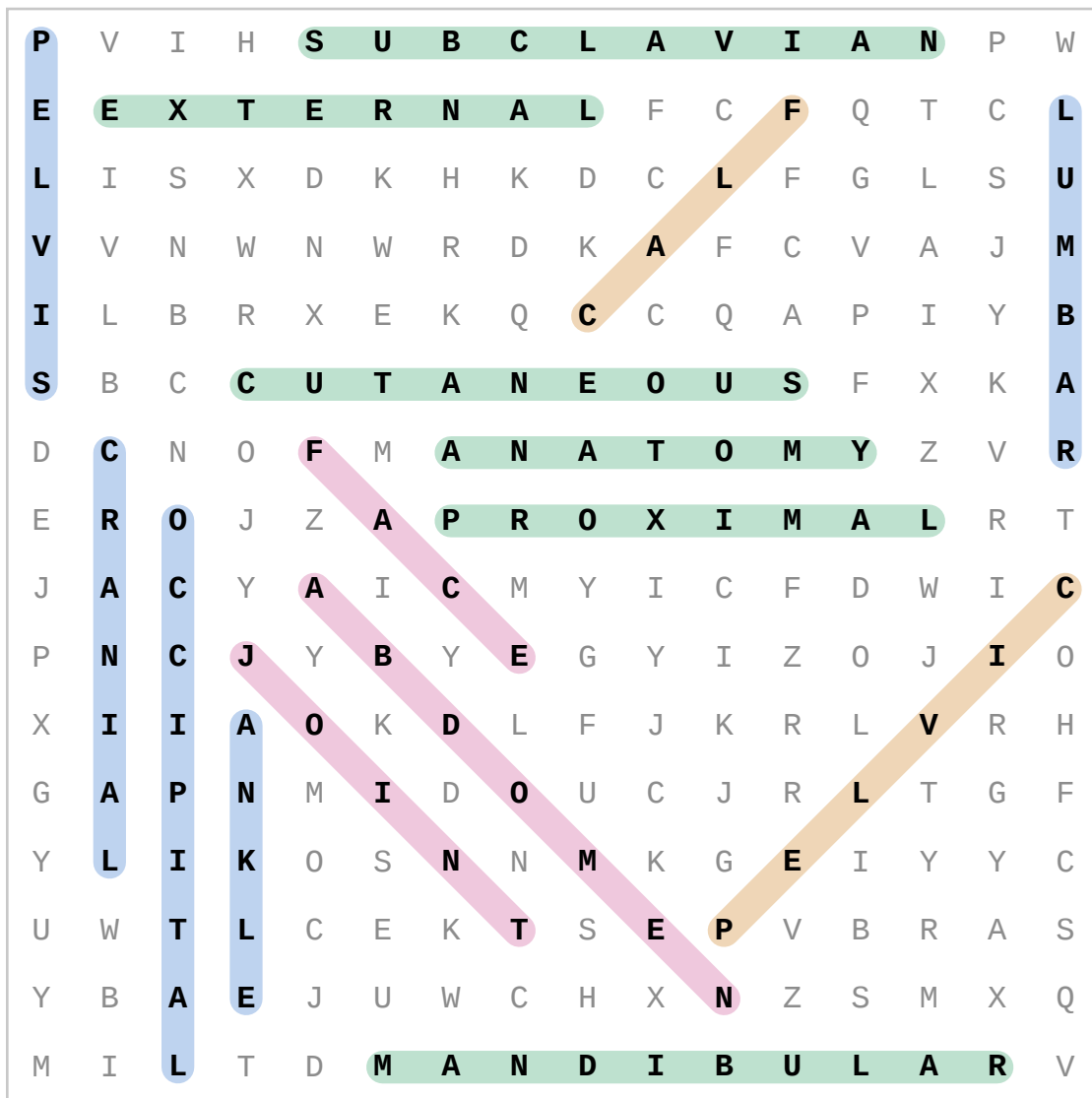

ABDOMEN  
ANKLE  
CRANIAL  
EXTERNAL  
JOINT  
MANDIBULAR  
PELVIC  
PROXIMAL

ANATOMY  
CALF  
CUTANEOUS  
FACE  
LUMBAR  
OCCIPITAL  
PELVIS  
SUBCLAVIAN