Human Anatomy Word Search

Puzzle 26

ABDOMEN
EPIGASTRIC
HEEL
INFERIOR
PHALANGEAL
REGION
SOLE
TOE

CONNECTIVE
FACIAL
ILIAC
KNEE
PROXIMAL
SECTION
SUBSCAPULAR
VERTEBRAL

Human Anatomy Word Search

Puzzle-Solution 26



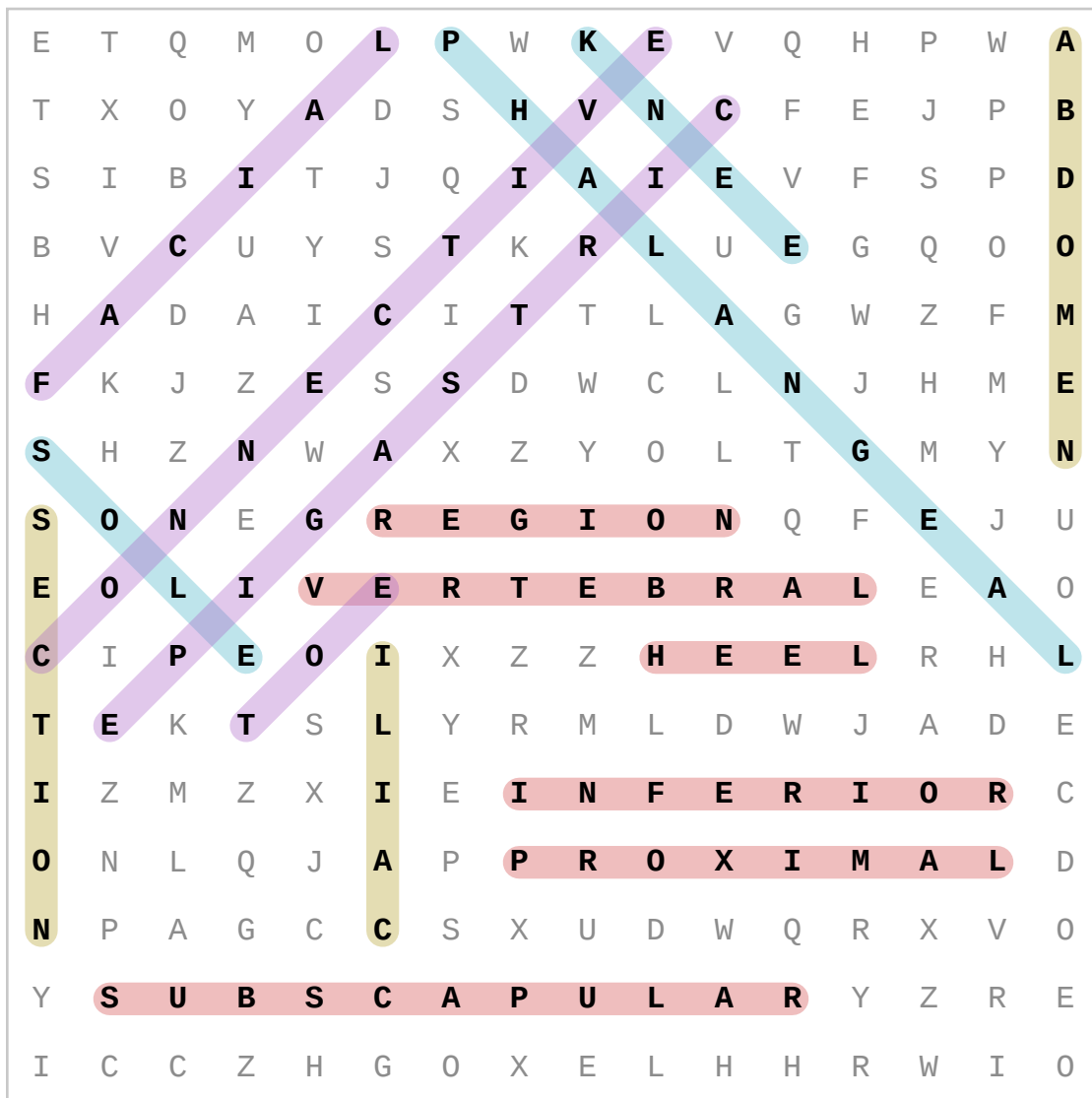

ABDOMEN
EPIGASTRIC
HEEL
INFERIOR
PHALANGEAL
REGION
SOLE
TOE

CONNECTIVE
FACIAL
ILIAC
KNEE
PROXIMAL
SECTION
SUBSCAPULAR
VERTEBRAL