Human Anatomy Word Search

Puzzle 27

BODYCAVITY
CLAVICULAR
FEMORAL
FOOT
LEG
MUSCULATURE
ORBITAL
POSTERIOR

CARPAL
FACIAL
FINGER
FOREARM
MAXILLARY
NERVE
PERITONEAL
RETROPERITONEAL

Human Anatomy Word Search

Puzzle-Solution 27



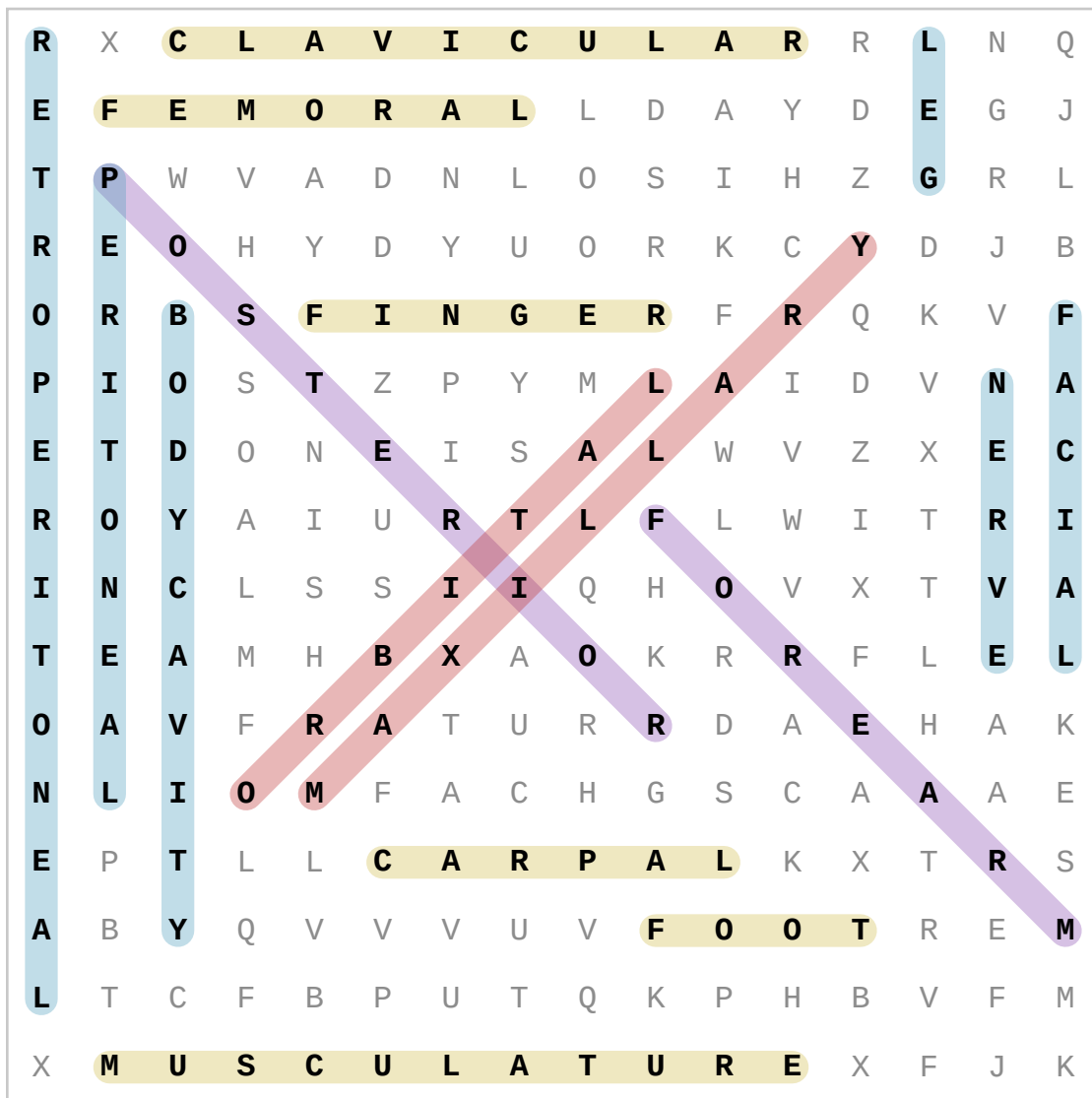

BODYCAVITY
CLAVICULAR
FEMORAL
FOOT
LEG
MUSCULATURE
ORBITAL
POSTERIOR

CARPAL
FACIAL
FINGER
FOREARM
MAXILLARY
NERVE
PERITONEAL
RETROPERITONEAL