Human Anatomy Word Search

Puzzle 30

ACROMIAL
APEX
CUBITAL
FRONTAL
MANDIBULAR
RIB
SUBCLAVIAN
SURGICAL

ANTERIOR
CORONAL
FASCIA
LABIAL
MEDIAL
RIGHT
SUPINE
VERTEBRAL

Human Anatomy Word Search

Puzzle-Solution 30



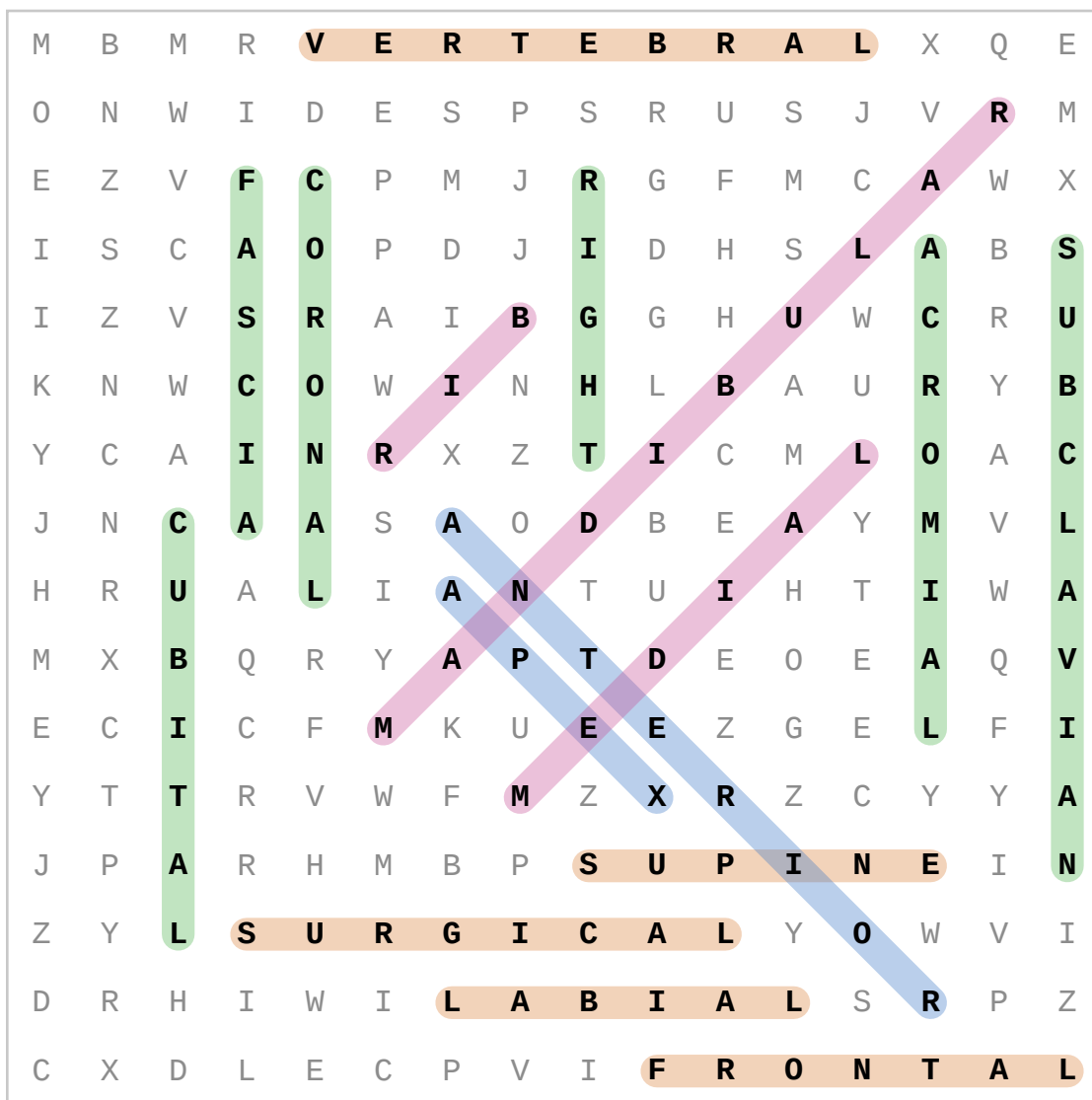

ACROMIAL
APEX
CUBITAL
FRONTAL
MANDIBULAR
RIB
SUBCLAVIAN
SURGICAL

ANTERIOR
CORONAL
FASCIA
LABIAL
MEDIAL
RIGHT
SUPINE
VERTEBRAL