Human Anatomy Word Search

Puzzle 33

ALIGNMENT
CAVITY
CROSSSECTION
FOREARM
MEMBRANE
PERITONEAL
RIB
STRUCTURE

BILATERAL
CLAVICULAR
DIGIT
JOINT
NECK
PLANE
SAGITTAL
VISCERAL

Human Anatomy Word Search

Puzzle-Solution 33



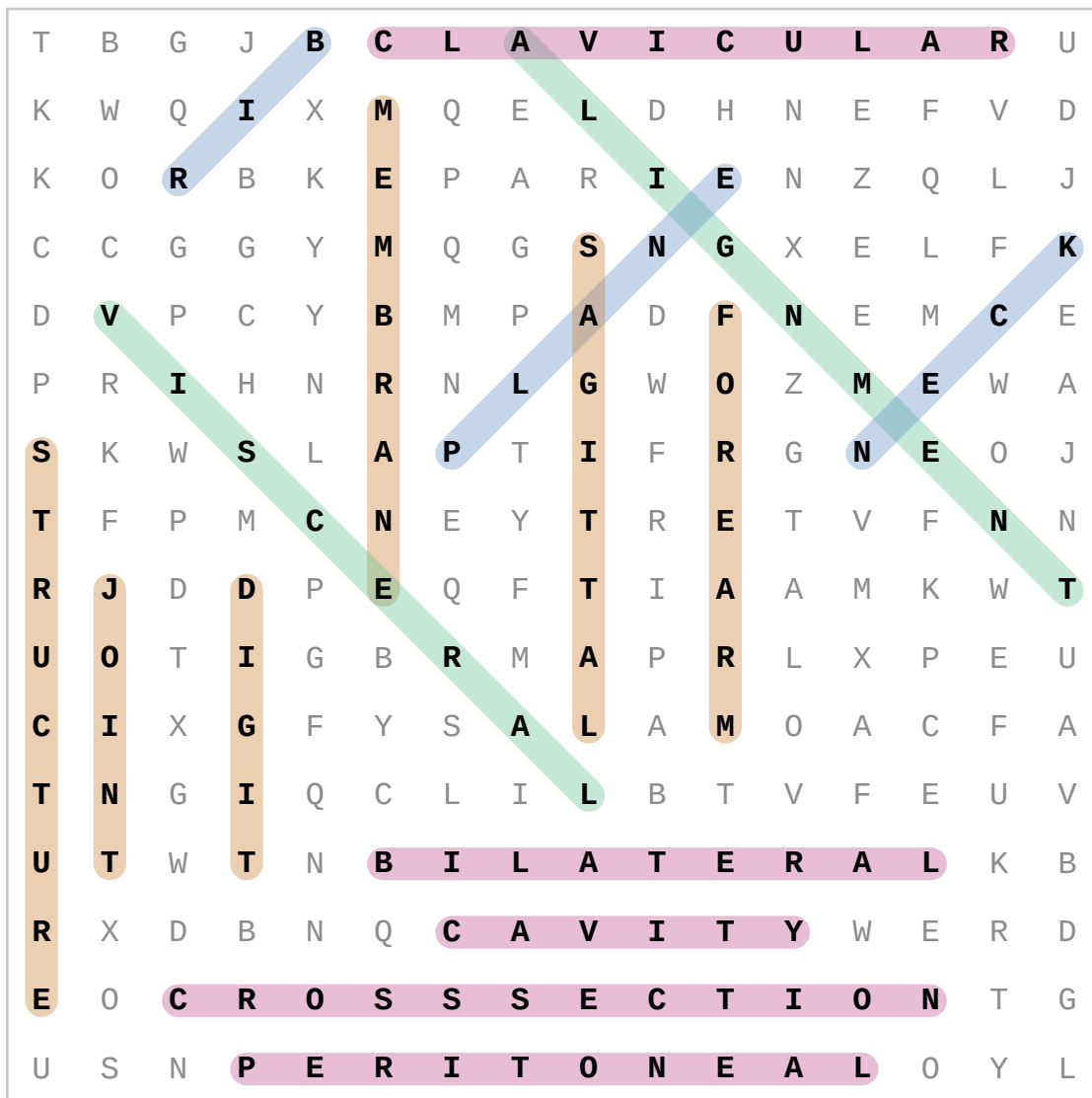

ALIGNMENT
CAVITY
CROSSSECTION
FOREARM
MEMBRANE
PERITONEAL
RIB
STRUCTURE

BILATERAL
CLAVICULAR
DIGIT
JOINT
NECK
PLANE
SAGITTAL
VISCERAL