Human Anatomy Word Search

Puzzle 37



ABDOMINOPELVIC

CHEST

FACE

HEEL

LABIAL

MUSCULATURE

PLANE

UPPER

CALF

ENDOCRANIAL

GROIN

JOINT

MESENTERY

OBLIQUE

SYMMETRY

VERTEBRAL

Human Anatomy Word Search

Puzzle-Solution 37



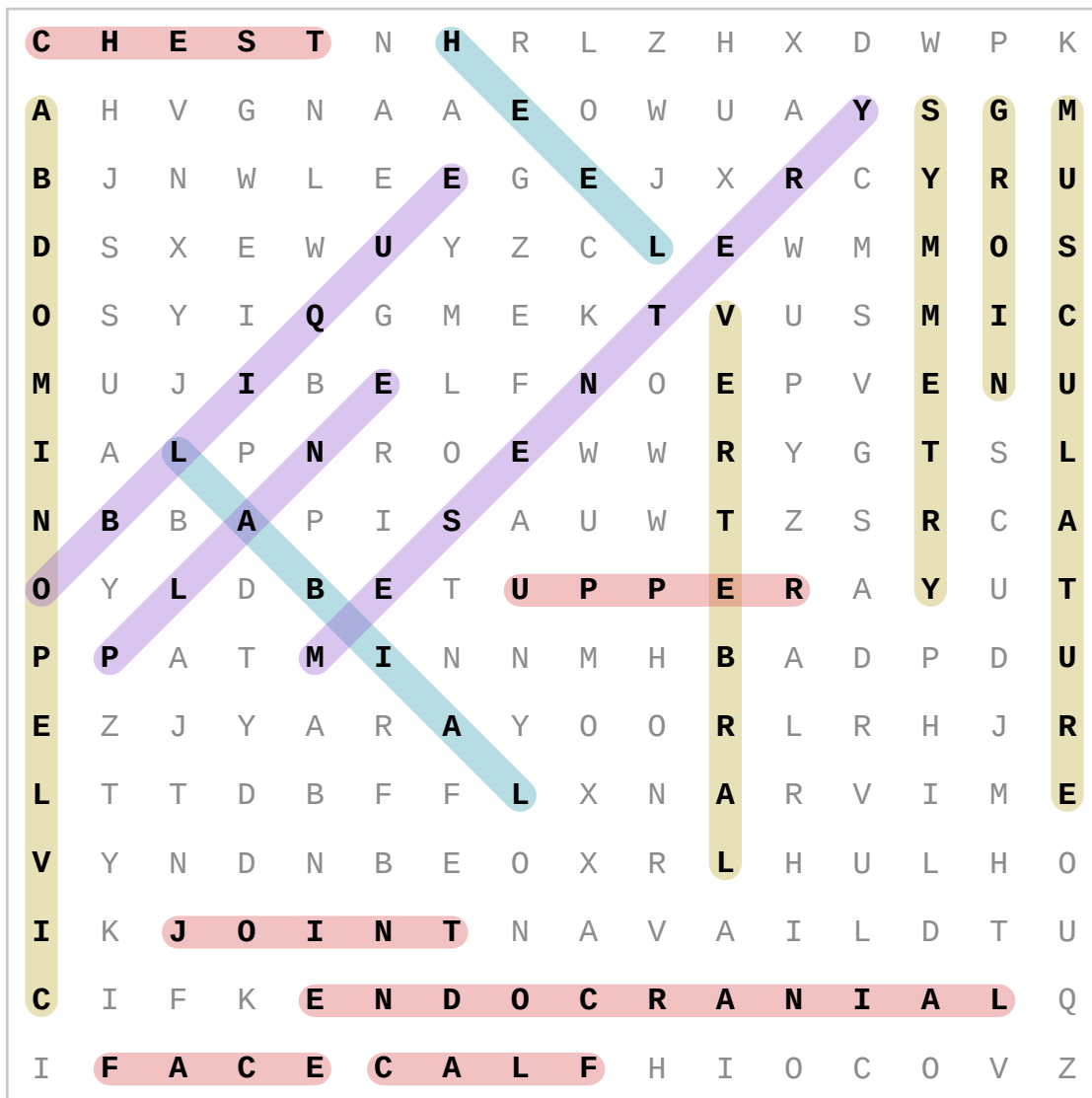

ABDOMINOPELVIC

CHEST

FACE

HEEL

LABIAL

MUSCULATURE

PLANE

UPPER

CALF

ENDOCRANIAL

GROIN

JOINT

MESENTERY

OBLIQUE

SYMMETRY

VERTEBRAL