Human Anatomy Word Search

Puzzle 38

AXILLA
ELBOW
FOREHEAD
LABIAL
NECK
PLEURAL
SOLE
SUBSCAPULAR

CONNECTIVE
FINGER
HEAD
MOUTH
PEDAL
RIGHT
SUBCUTANEOUS
TRUNK

Human Anatomy Word Search

Puzzle-Solution 38



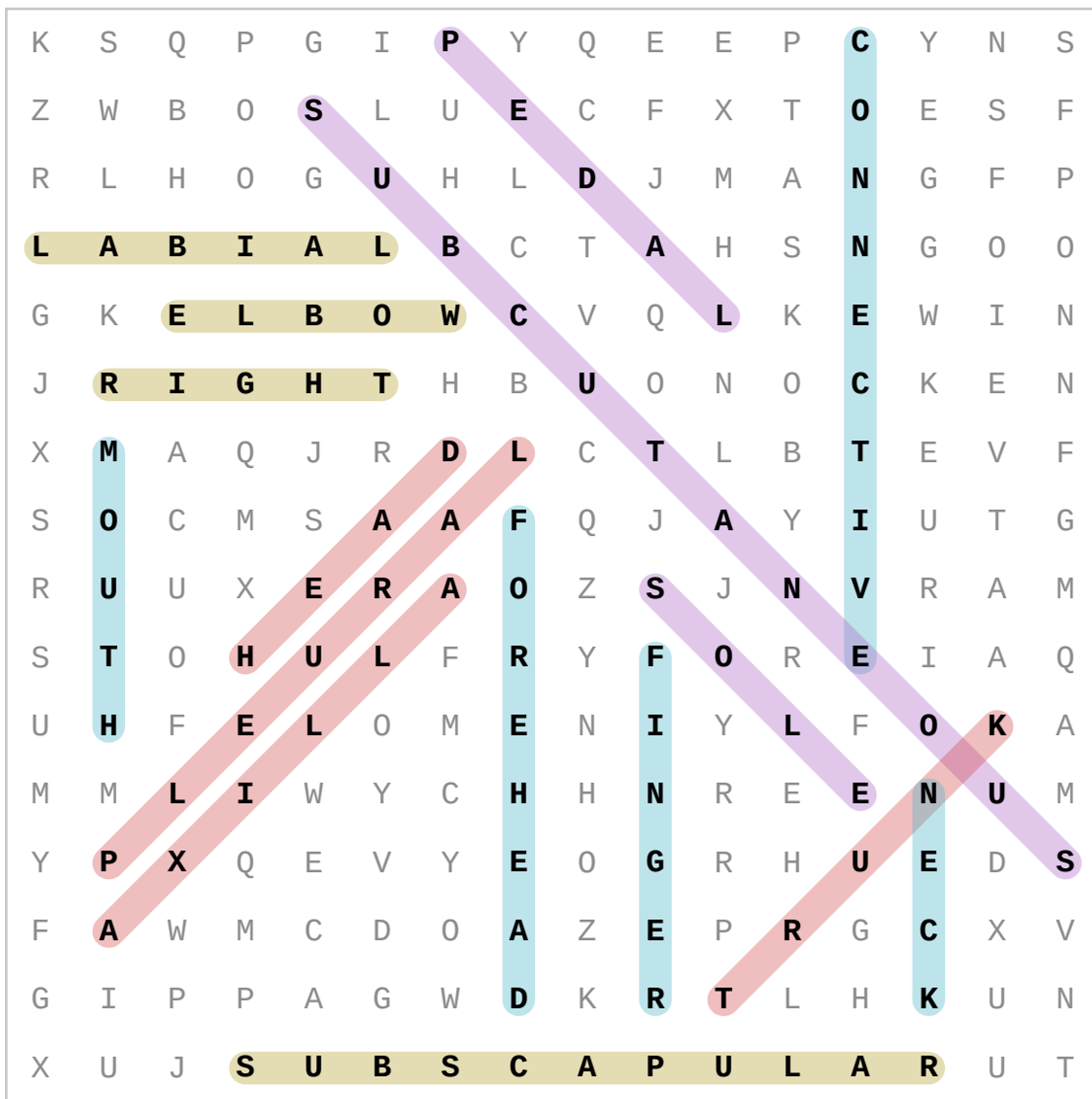

AXILLA
ELBOW
FOREHEAD
LABIAL
NECK
PLEURAL
SOLE
SUBSCAPULAR

CONNECTIVE
FINGER
HEAD
MOUTH
PEDAL
RIGHT
SUBCUTANEOUS
TRUNK