Human Anatomy Word Search

Puzzle 39

ANKLE
FIBROUS
MEDIAL
PHALANGEAL
POPLITEAL
STERNAL
SUBSCAPULAR
SURGICAL

DISTAL
FORM
PERITONEAL
PLANE
SHOULDER
SUBCLAVIAN
SUPERFICIAL
TONGUE

Human Anatomy Word Search

Puzzle-Solution 39



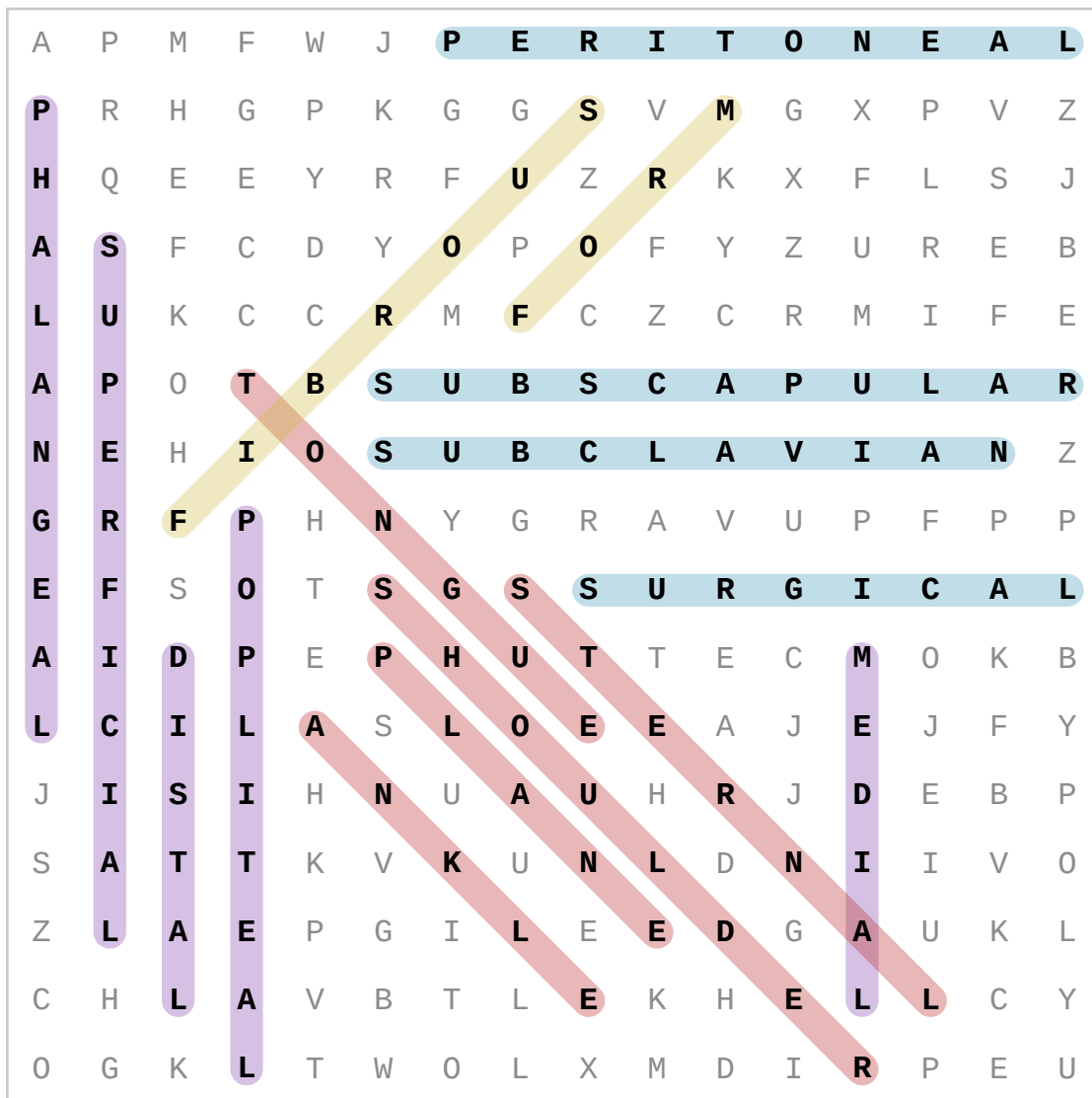

ANKLE
FIBROUS
MEDIAL
PHALANGEAL
POPLITEAL
STERNAL
SUBSCAPULAR
SURGICAL

DISTAL
FORM
PERITONEAL
PLANE
SHOULDER
SUBCLAVIAN
SUPERFICIAL
TONGUE