Human Anatomy Word Search

Puzzle 4

CHEEK
CLINICAL
ENDOCRANIAL
MEMBRANE
MORPHOLOGY
PLANE
SPINE
SUPINE

CLAVICULAR
CORONAL
FOOT
MIDLINE
PELVIS
SIDE
SUPERFICIAL
VERTEBRAL

Human Anatomy Word Search

Puzzle-Solution 4



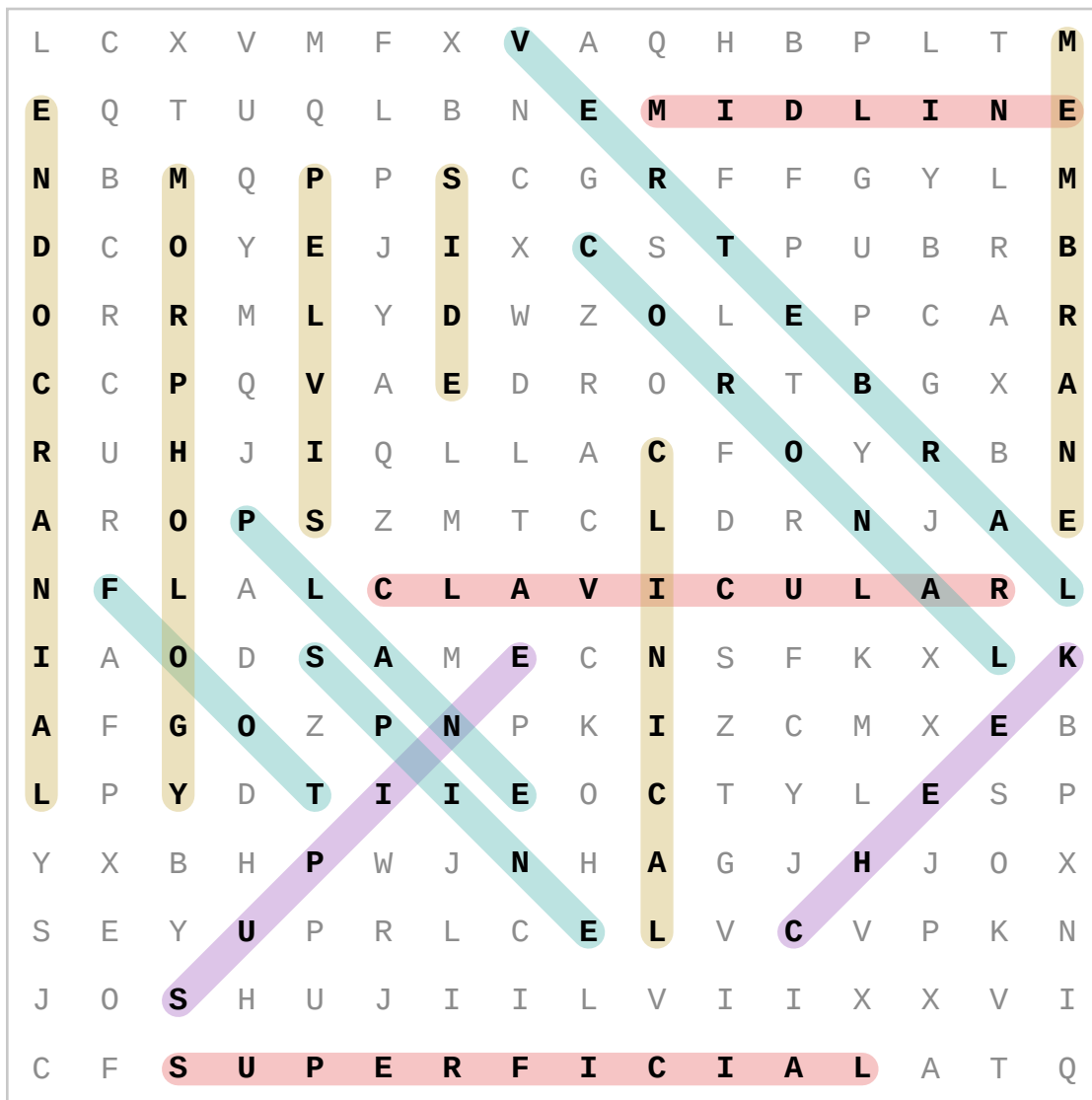

CHEEK
CLINICAL
ENDOCRANIAL
MEMBRANE
MORPHOLOGY
PLANE
SPINE
SUPINE

CLAVICULAR
CORONAL
FOOT
MIDLINE
PELVIS
SIDE
SUPERFICIAL
VERTEBRAL