Human Anatomy Word Search

Puzzle 41

ANATOMICAL
FACE
HAND
JOINT
MOUTH
ORBIT
SURFACE
VERTEBRAL

BUCCAL
FIBROUS
INTERNAL
MEMBRANE
NERVE
SCAPULAR
TONGUE
VISCERAL

Human Anatomy Word Search

Puzzle-Solution 41



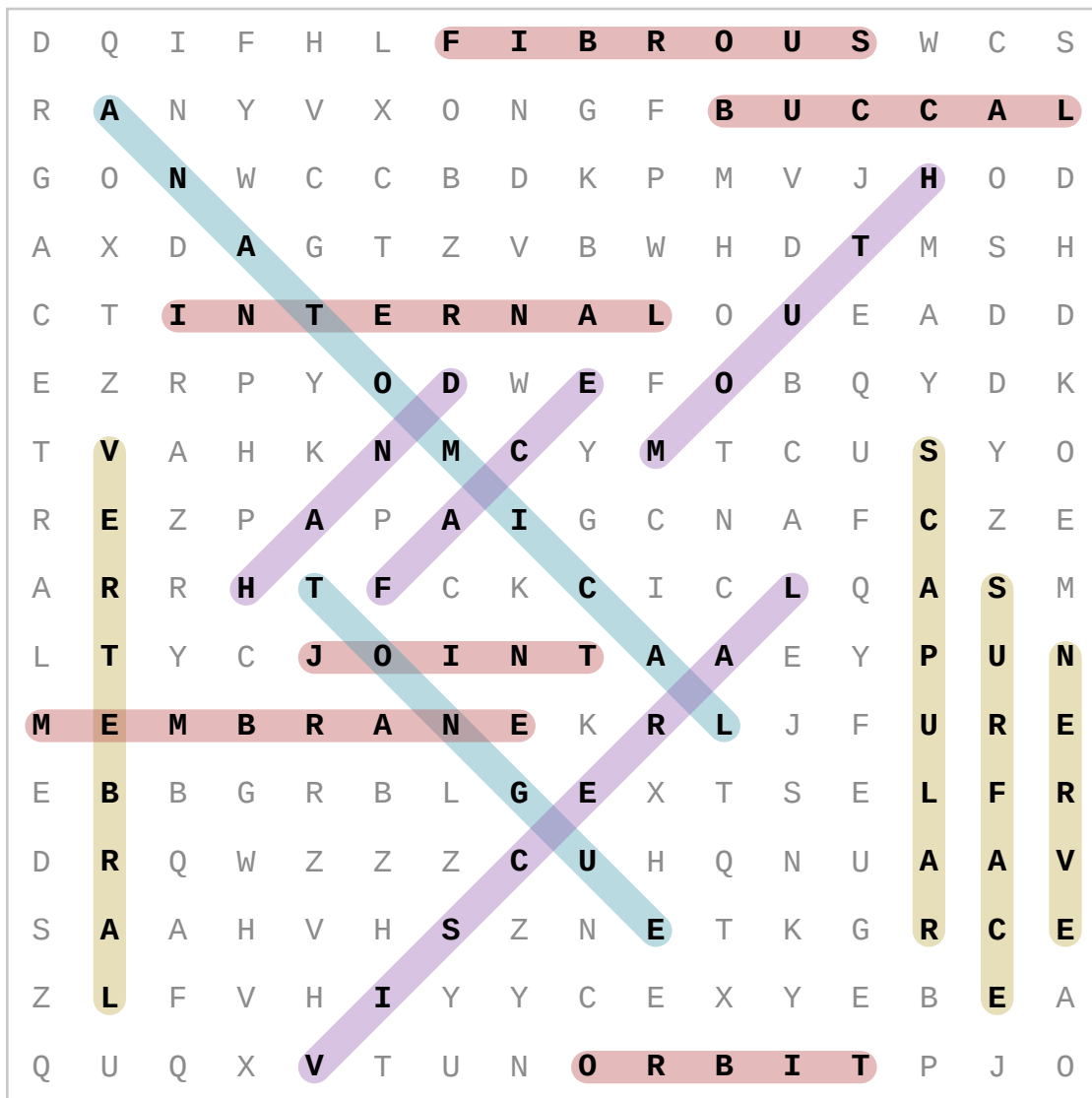

ANATOMICAL
FACE
HAND
JOINT
MOUTH
ORBIT
SURFACE
VERTEBRAL

BUCCAL
FIBROUS
INTERNAL
MEMBRANE
NERVE
SCAPULAR
TONGUE
VISCERAL