Human Anatomy Word Search

Puzzle 42

ABDUCTION
AXILLARY
CARPUS
CLINICAL
DORSAL
GROIN
NECK
REGION

APEX
CARPAL
CHIN
CONNECTIVE
EXTERNAL
KNEE
PROJECTION
SUBCLAVIAN

Human Anatomy Word Search

Puzzle-Solution 42



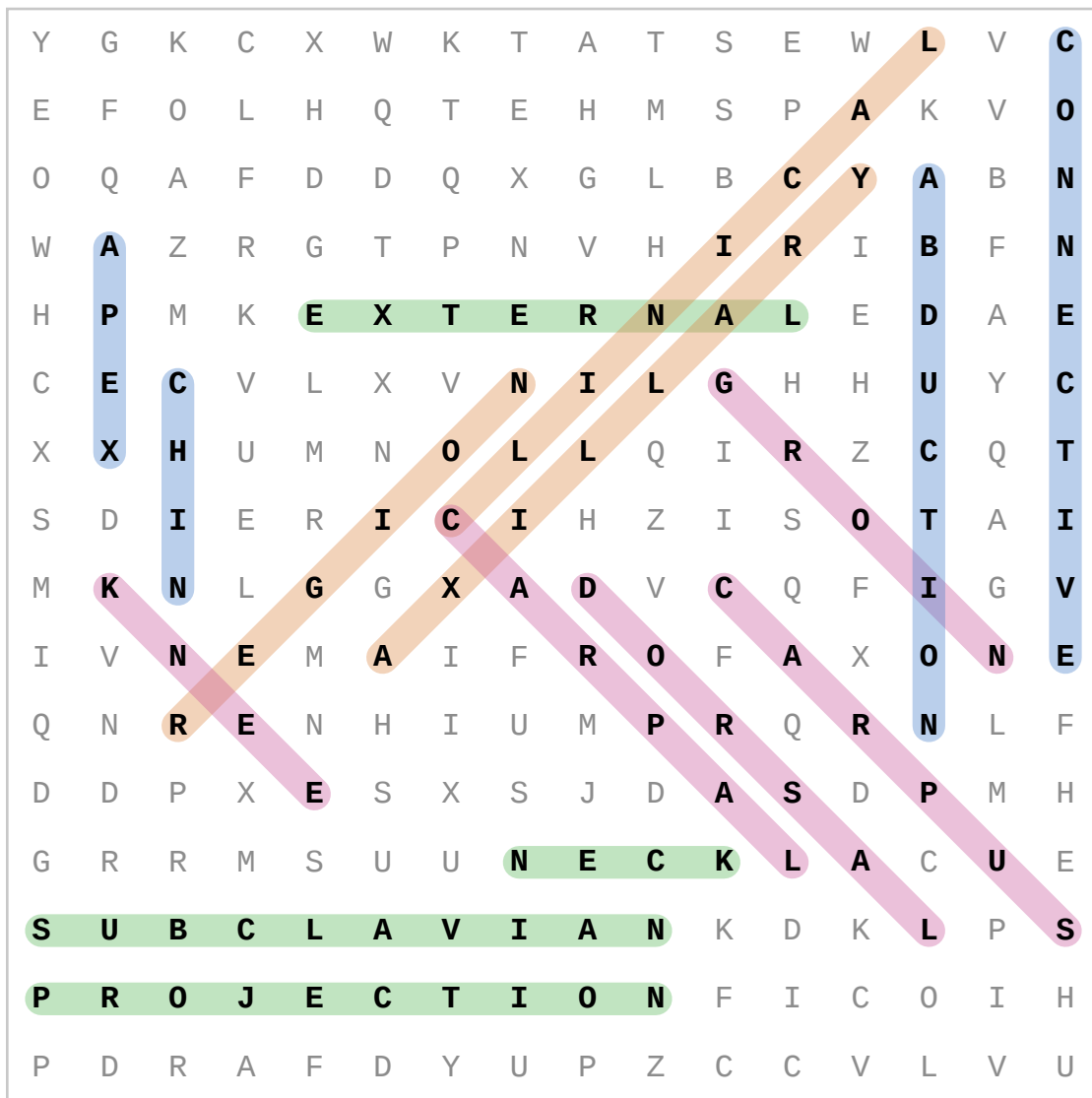

ABDUCTION
AXILLARY
CARPUS
CLINICAL
DORSAL
GROIN
NECK
REGION

APEX
CARPAL
CHIN
CONNECTIVE
EXTERNAL
KNEE
PROJECTION
SUBCLAVIAN