Human Anatomy Word Search

Puzzle 43

BACK
FOOT
KNEE
MANDIBULAR
ORBITAL
POSTERIOR
SUBLINGUAL
SURFACE

CUBITAL
FRONTAL
LABIAL
ORBIT
POPLITEAL
SKIN
SUBSCAPULAR
VISCERAL

Human Anatomy Word Search

Puzzle-Solution 43



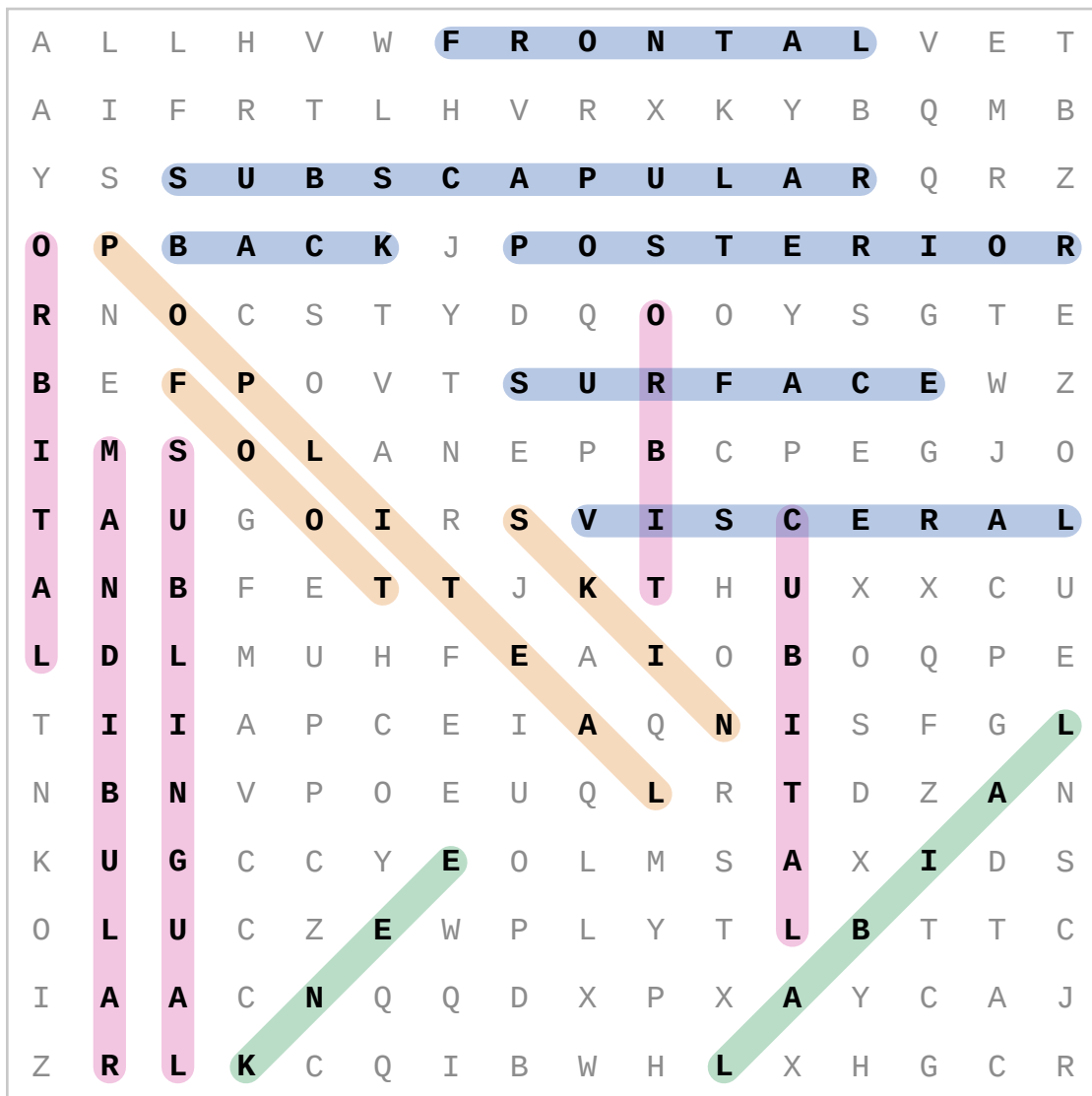

BACK
FOOT
KNEE
MANDIBULAR
ORBITAL
POSTERIOR
SUBLINGUAL
SURFACE

CUBITAL
FRONTAL
LABIAL
ORBIT
POPLITEAL
SKIN
SUBSCAPULAR
VISCERAL