Human Anatomy Word Search

Puzzle 46

AXILLARY
DISTAL
MANDIBULAR
NASAL
OBLIQUE
RELATION
STERNAL
UNILATERAL

CARPAL
INTERNAL
MOUTH
NERVE
PELVIC
SHIN
SURGICAL
WRIST

Human Anatomy Word Search

Puzzle-Solution 46



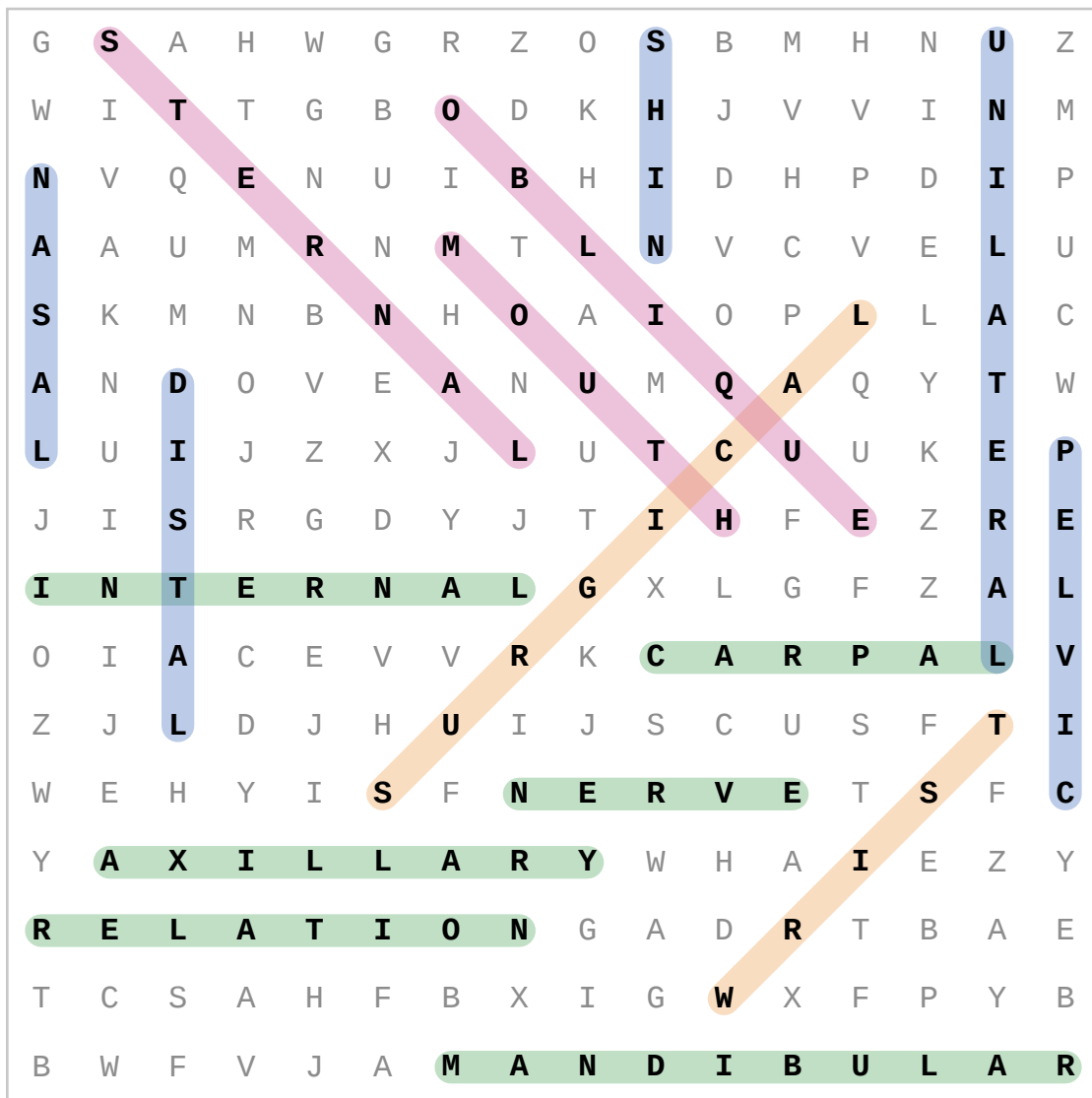

AXILLARY
DISTAL
MANDIBULAR
NASAL
OBLIQUE
RELATION
STERNAL
UNILATERAL

CARPAL
INTERNAL
MOUTH
NERVE
PELVIC
SHIN
SURGICAL
WRIST