Human Anatomy Word Search

Puzzle 47

ABDOMINOPELVIC
CARPAL
CUBITAL
EPIGASTRIC
FIBROUS
NASAL
RETROPERITONEAL
SYMMETRY

ANATOMY
COCCYGEAL
DISTAL
EXTERNAL
INFERIOR
ORBITAL
SPATIAL
VERTEBRAL

Human Anatomy Word Search

Puzzle-Solution 47



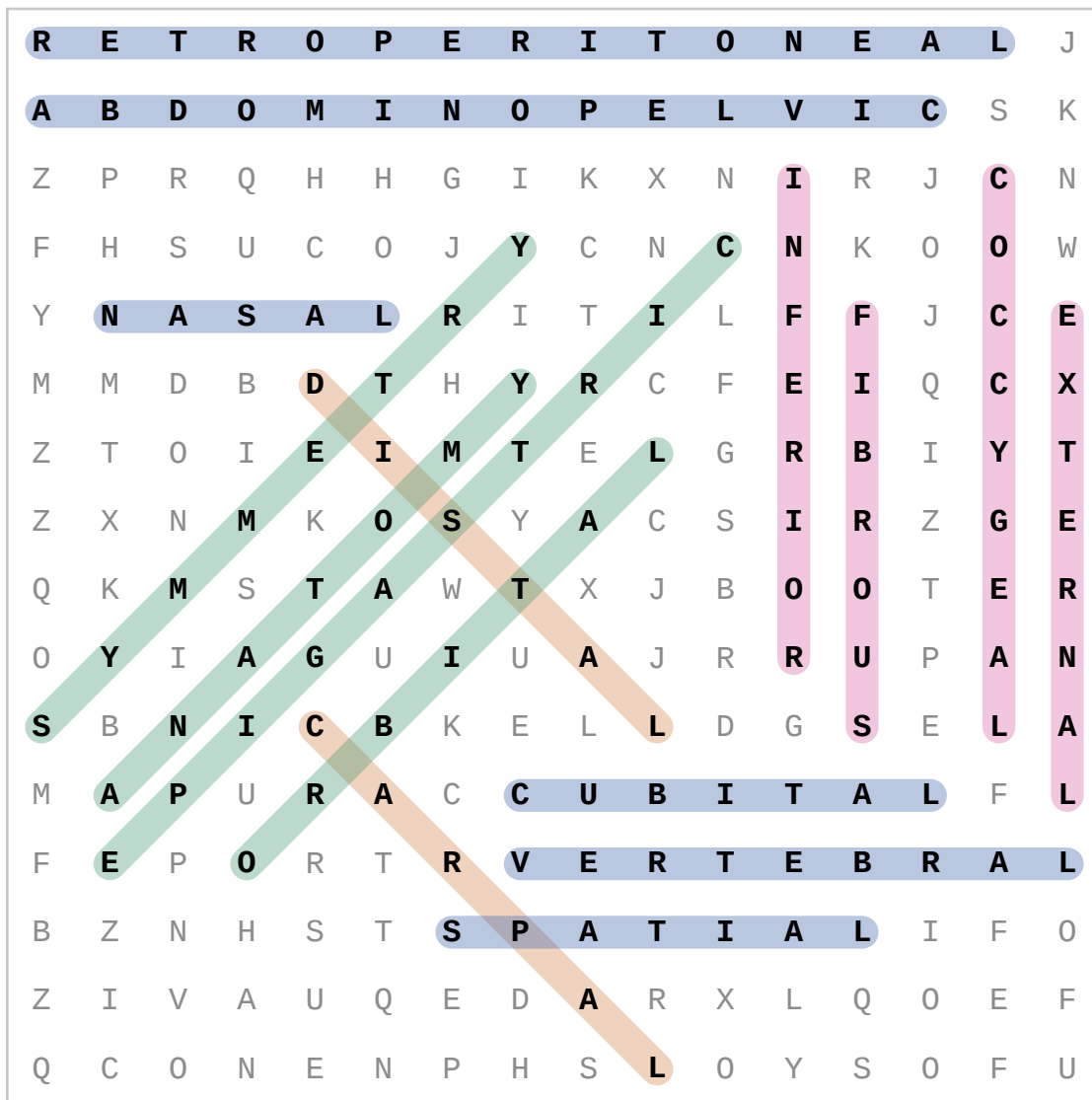

ABDOMINOPELVIC
CARPAL
CUBITAL
EPIGASTRIC
FIBROUS
NASAL
RETROPERITONEAL
SYMMETRY

ANATOMY
COCCYGEAL
DISTAL
EXTERNAL
INFERIOR
ORBITAL
SPATIAL
VERTEBRAL