Human Anatomy Word Search

Puzzle 49

ACROMIAL
DORSAL
FORM
KNEE
ORBITAL
PERITONEAL
SPATIAL
SURGICAL

COCCYGEAL
EXTERNAL
INFERIOR
OCCIPITAL
ORGAN
REGION
STRUCTURE
TRANSVERSE

Human Anatomy Word Search

Puzzle-Solution 49



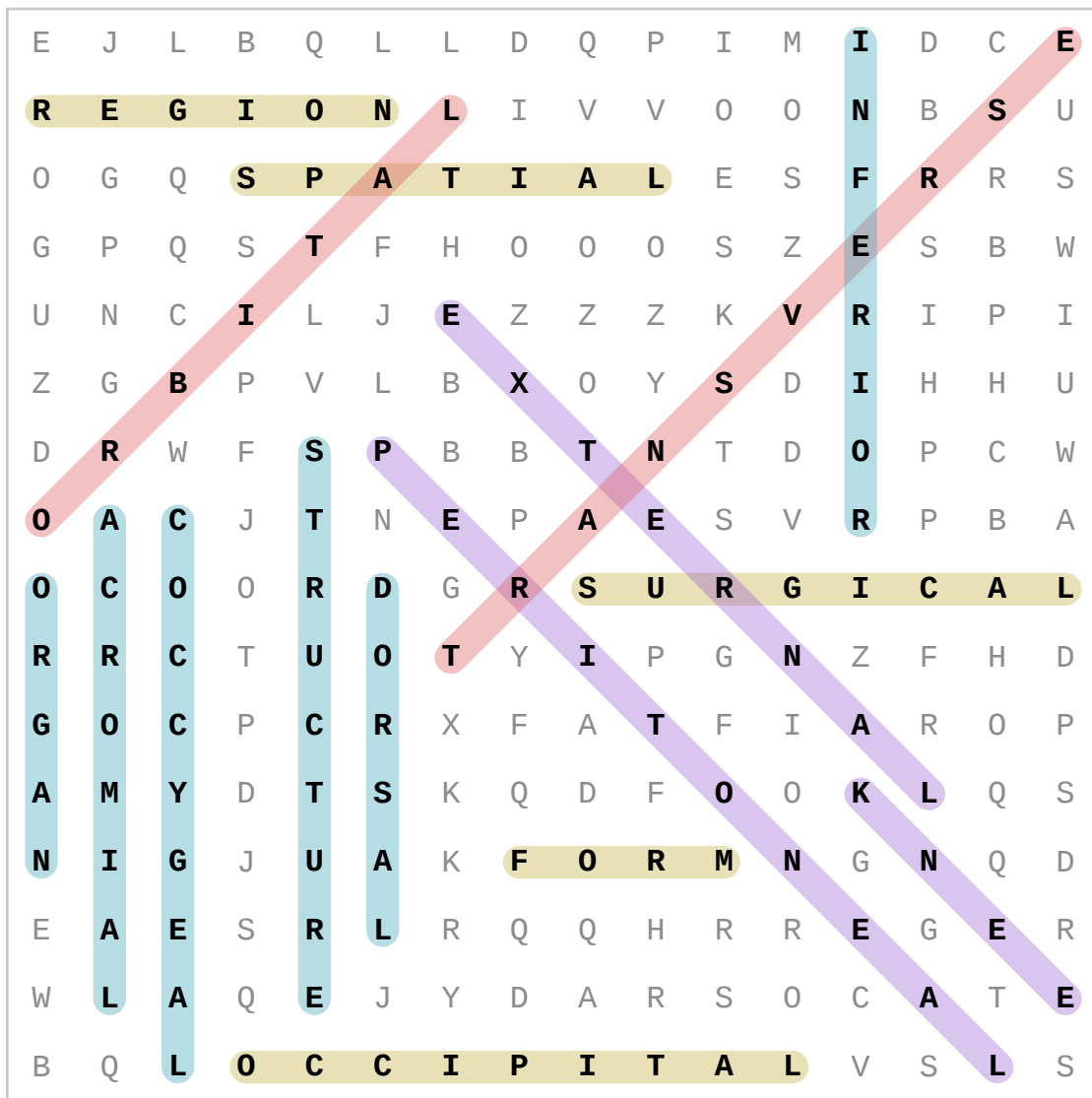

ACROMIAL
DORSAL
FORM
KNEE
ORBITAL
PERITONEAL
SPATIAL
SURGICAL

COCCYGEAL
EXTERNAL
INFERIOR
OCCIPITAL
ORGAN
REGION
STRUCTURE
TRANSVERSE