Human Anatomy Word Search

Puzzle 51



ABDOMINAL

AXILLA

BUCCAL

ELBOW

FRONTAL

HUMAN

PLANE

TORSO

ABDUCTION

BODYPLAN

COCCYGEAL

EPIGASTRIC

HAND

INFERIOR

SCAPULAR

VISCERAL

Human Anatomy Word Search

Puzzle-Solution 51



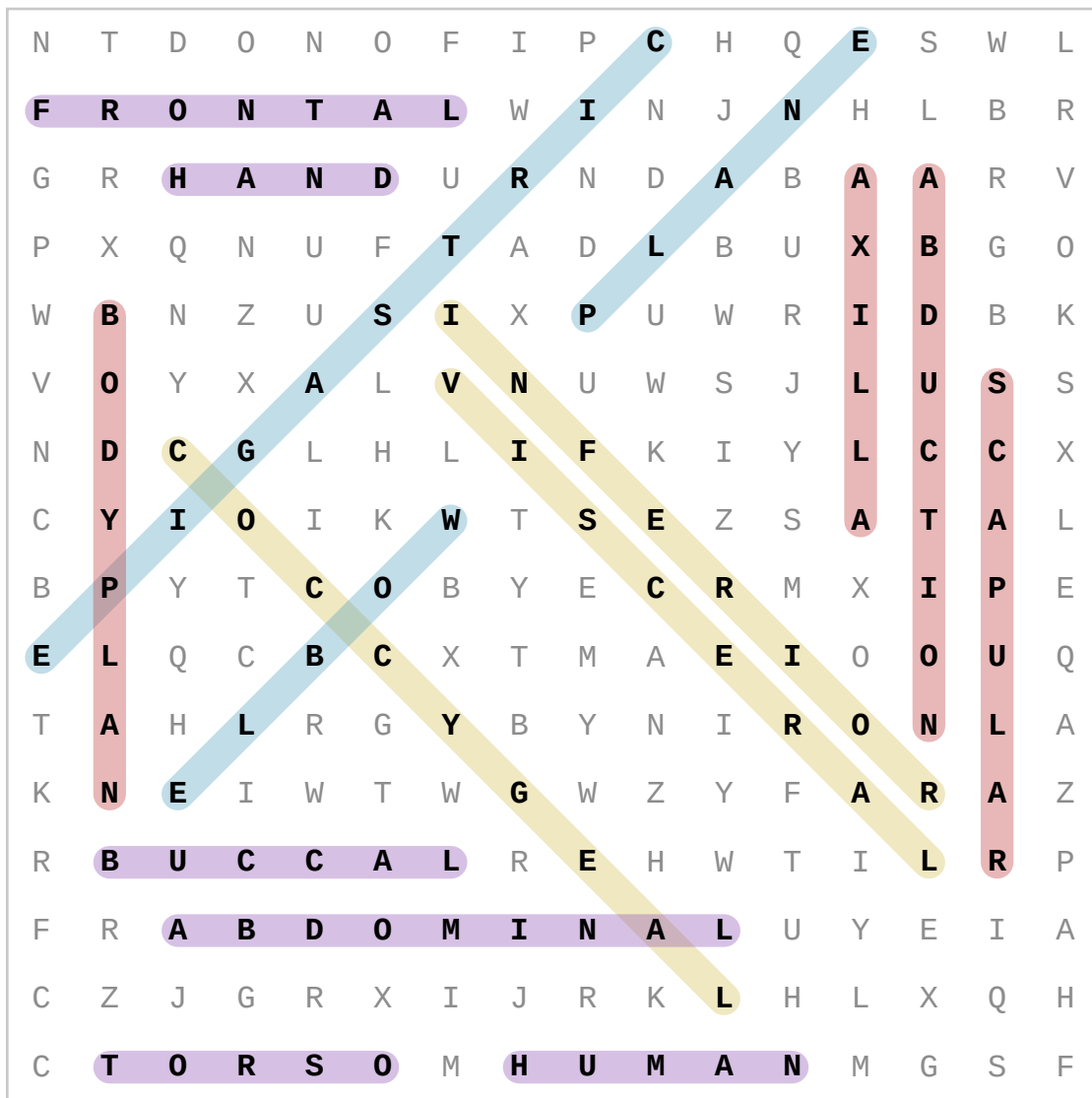

ABDOMINAL

AXILLA

BUCCAL

ELBOW

FRONTAL

HUMAN

PLANE

TORSO

ABDUCTION

BODYPLAN

COCCYGEAL

EPIGASTRIC

HAND

INFERIOR

SCAPULAR

VISCERAL