Human Anatomy Word Search

Puzzle 52

ACROMIAL
BUCCAL
FOREHEAD
MESENTERY
PECTORAL
RIB
TEMPORAL
TRANSVERSE

ANTERIOR
CORONAL
LEG
OCCIPITAL
PROJECTION
SCALP
TISSUE
WRIST

Human Anatomy Word Search

Puzzle-Solution 52



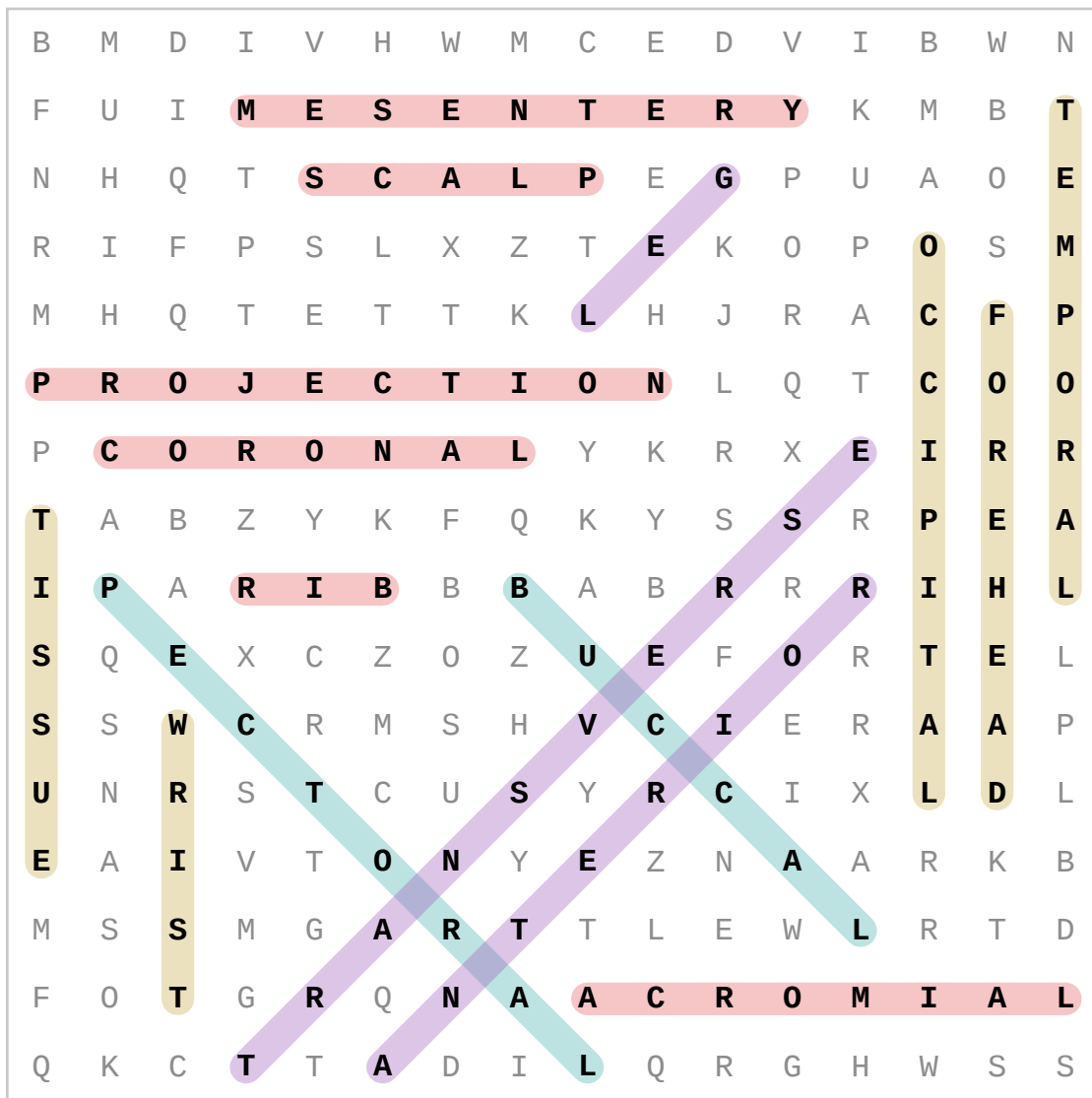

ACROMIAL
BUCCAL
FOREHEAD
MESENTERY
PECTORAL
RIB
TEMPORAL
TRANSVERSE

ANTERIOR
CORONAL
LEG
OCCIPITAL
PROJECTION
SCALP
TISSUE
WRIST